An inflammatory myofibroblastic tumor of the urinary bladder in a young girl presenting as acute kidney injury due to obstructive uropathy

Umesh L¹, Shivaprasad SM², Niranjan MR³, Sathish Kumar MM⁴, Leelavathi V⁵, Sridhara CG6

¹Professor and Head, ²Associate Professor, ³Nephrology Resident, ⁴Associate Professor, ^{5,6}Assistant Professor, Department of Nephrology, Institute of Nephro-urology, Victoria Hospital campus, Bangalore, Karnataka, India.

Submitted: 06-05-2015 Revised: 22-05-2015 Published: 01-07-2015

ABSTRACT

Inflammatory myofibroblastic tumor (IMT) of the bladder is an uncommon benign tumor of the urinary bladder, which is of unknown neoplastic potential, characterized by spindle cell proliferation with characteristic fibro inflammatory and pseudosarcomatous appearance of mesenchymal origin. Myofibroblastic tumor, is also known as inflammatory pseudotumor or pseudosarcoma. Bladder location is very uncommon. We report a case of a young girl who presented with acute kidney injury due to obstructive uropathy. On evaluation found to have Inflammatory myofibroblastic tumor at the base of the urinary bladder, which gradually improved with hemodialysis and successive urological interventions.

Key Words: Inflammatory myofibroblastic tumor, Urinary bladder, Pseudotumor

Access this article online

Website:

http://nepjol.info/index.php/AJMS DOI: 10.3126/ajms.v6i6.12535

INTRODUCTION

Inflammatory myofibroblastic tumor (IMT) of the urinary bladder is a rare benign tumor of nonepithelial lesion. This type of tumor has been described in several organs and anatomical sites including lung, head, neck, and brain. It was Roth in 1980 who first described such a lesion in the genitourinary tract, followed by Proppe et al. who reported similar findings in eight patients who had undergone a recent surgical procedure (postoperative spindle cell nodule).^{1,2} In the genitourinary system, the tumor usually originates in the bladder, but it has also been reported in the kidney, urethra, prostate, ureter, and rete testis.^{3,4}

This case report highlights the rare tumour of the urinary bladder which can present as acute kidney injury due to obstructive uropathy.

CASE REPORT

A 7-year old young girl presented with history of fever with chills and rigors of four days duration followed by pain abdomen, puffiness of face and swelling of both lower limbs of two weeks duration and also had history of decreased urine output of two days duration. No history suggestive of lower urinary tract symptoms or trauma or hematuria in the past.

On investigating, the following findings were revealed, urine showed traces of protein, 10 to 12 pus cells, isomorphic RBC of 8 to 10, Blood urea of 209 mg/dl and serum creatinine of 10.5 mg/dl and serum potassium of 7.0 mg/dl. Serum albumin was 3.8 gm/dl, Ultrasound abdomen and CT scan [Figure 1] showed bilateral hydroureteronephrosis with an hypoechoeic growth of 3.9 cm × 1.5 cm at the base of the bladder.

Patient was initiated on hemodialysis. Renal function stabilized to normalcy with successive hemodialysis and urologist opinion was taken. Cystoscopy was done which revealed growth in trigonal area and right posterolateral area of bladder. Patient was subjected for percutaneous nephrostomy (PCN) of left and right side successively to relieve the obstruction. Transurethral (TUR) biopsy was taken. Histopathology report showed fragments of fibromuscular tissue lined by urothelium and subepithelial

Address for Correspondence:

Dr. Umesh L, Professor and HOD, Department of Nephrology, Institute of Nephro-Urology, Victoria Hospital Campus, Bangalore - 560002. **E-mail:** umeshl@hotmail.com. **Mobile No:** +919008920055 © Copyright AJMS stroma showed dense mixed inflammatory infiltrate including plasma cells, eosinophils, foam cells and occasional multinucleate cells, reactive lymphoid aggregates and fibroblastic proliferation were seen [Figure 2].

On immunohistochemistry, tumor expressed Vimentin, SMA (smooth muscle actin), ALK-1 (Anaplastic lymphoma kinase) and Calponin. It was negative for CK (cytokeratin), Myf 4 (myofibroblast). Finally patient underwent bladder mass excision with bilateral PCN (percutaneous nephrostomy) with DJ (Double J) stenting, urine output gradually improved and became normal and patient did not require any more hemodialysis.

DISCUSSION

An IMT of bladder is an uncommon benign tumor of bladder of unknown neoplastic potential characterized by spindle cell proliferation with characteristic fibroinflammatory and pseudosarcomatous appearance. It is also known as pseudosarcoma, atypical myofibroblastic tumor, plasma

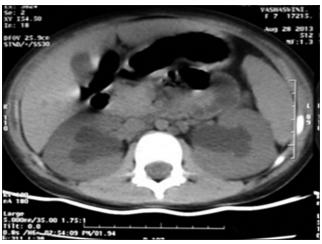

Figure 1: Picture showing bilateral hydroureteronephrosis

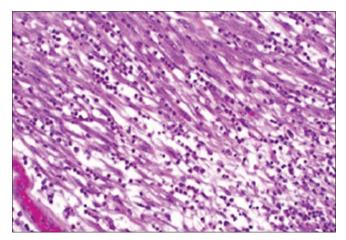

Figure 2: Picture showing multiple spindle cells with fibroblastic proliferation with scattered inflammatory cells

cell granuloma, etc. The most common site for this tumor is lung.⁴ It can affect any age group, but is more common in children and young adults with female preponderance (F:M ratio 4:3). It is rare in the genitourinary tract with the most common site being urinary bladder.

Inflammatory myofibroblastic tumor is composed of spindle cells in a myxoid stroma, with scattered chronic inflammatory cells with typical mitotic figures and the lesion infiltrates the muscle. The most frequent presenting symptom is hematuria, other symptoms include irritative and or obstructive voiding symptoms, abdominal pain, or the discovery of a mass lesion. Rarely, constitutional symptoms including fever and weight loss have been reported, this is possibly due to the release of cytokines. Grossly, the lesion is either a polypoid mass or a submucosal nodule. Microscopically, the tumor is classically described as a spindle cell proliferation with elongated, eosinophilic cytoplasmic processes in a loose and edematous, or myxoid.

Information on follow-up of cases of IMT has revealed no incidences of metastasis.

Immunohistochemical reactivity in differentiating IMT from other spindle cell lesions of the bladder is indeterminate.⁵ Some reports have shown immunoreactivity of IMT for actins, vimentin and for desmin. IMT shows variable staining for epithelial membrane antigen. The main differential diagnosis of IMT includes rhabdomyosarcoma (RMS), leiomyosarcoma and postoperative spindle cell nodule.⁶

Rhabdomyosarcoma rarely expresses smooth muscle actin, but leiomyosarcoma often does. Myogenin, a potent marker for RMS, helps in exclusion of this tumor.

McKenney states that strong co-expression of smooth muscle actin and cytokeratin is characteristic of vesical myofibroblasts which is typically seen in IMT. IMT also expresses actins, vimentin and desmin.⁷ Iczkowski et al reported the death of one patient who died of urosepsis secondary to obstruction by a tumor that had grown to 37.5 cm over 5 months. The treatment of choice is surgical resection.⁸

IMT can be confused with myxoid leiomyosarcoma because both may have a myxoid stroma. Morphologically, leiomyosarcoma is more uniform in its cellularity with more cytologic atypia, whereas IMT has a more prominent network of small blood vessels and a more abundant inflammatory infiltrate. ^{9,10} The reported extent and location of necrosis in IMT have been variable. In one series, although infiltration of detrusor muscle was present, only superficial necrosis underlying surface ulceration

was observed.¹¹ Although the overall histologic and immunohistochemical findings must be taken into account, evidence of Anaplastic lymphoma kinase (ALK) -1 expression supports the diagnosis of IMT in the urinary bladder, which was also noted in our case.

IMT is often associated with systemic symptoms, such as fever and weight loss, as well as laboratory abnormalities, such as anemia, thrombocytosis, polyclonal hypergammaglobulinemia, and elevated erythrocyte sedimentation rate. Complete surgical resection is the main mode of treatment and it is also performed to avoid local recurrence.

CONCLUSION

An IMT is a rare tumor of the urinary bladder. It can present with constitutional symptoms and also as an acute renal failure due to urinary obstruction. Hence high index of suspicion is required for diagnosis. Biopsy is the gold standard for diagnosis and immunohistochemistry is very important to confirm the diagnosis. Surgical resection is the treatment of choice.

REFERENCES

- Roth JA. Reactive pseudosarcomatous response in urinary bladder. Urology 1980; 16:635-637.
- 2. Proppe KH, Scully RE, and Rosai J, Postoperative spindle cell

- nodules of genitourinary tract resembling sarcomas, A report of eight cases. American Journal of Surgical Pathology1984; 8(2):101-108.
- Cheng L, Foster SR, MacLennan GT, Lopez-Beltran A, Zhang S, and Montironi R. Inflammatory myofibroblastic tumors of the genitourinary tract—single entity or continuum? Journal of Urology 2008; 180(4): 1235-1240.
- Coffin CM, Watterson J and Priest JR. Extrapulmonary inflammatory myofibroblastic tumor (inflammatory pseudotumor). A clinicopathologic and immunohistochemical study of 84 cases. Am J Surg Pathol 1995;19:859-872.
- Emerson RE and Cheng L. Immunohistochemical markers in the evaluation of tumors of the urinary bladder: a review. Anal Quant Cytol Histol 2005; 27:301-316.
- Hojo H, Newton WA, Hamoudi AB, Qualman SJ, Wakasa H, Suzuki S, et al. Pseudosarcomatous myofibroblastic tumor of the urinary bladder in children: a study of 11 cases with review of the literature. An Intergroup Rhabdomyosarcoma. Study. Am J Surg Pathol 1995;19:1224-1236.
- McKenney JK. An approach to the classification of spindle cell proliferations in the urinary bladder. Adv Anat Pathol 2005;12: 312-323.
- Iczkowski KA1, Shanks JH, Gadaleanu V, Cheng L, Jones EC, Neumann R, et al. Inflammatory pseudotumor and sarcoma of urinary bladder: differential diagnosis and outcome in thirty-eight spindle cell neoplasms. Mod Pathol 2001; 14:1043-1051.
- Tsuzuki T, Magi-Galluzzi C and Epstein JI. ALK-1 expression in inflammatory myofibroblastic tumor of the urinary bladder. Am J Surg Pathol 2004;28:1609-1614.
- Young RH. Spindle cell lesions of the urinary bladder. Histol Histopathol 1990;5:505-512.
- Harik LR, Merino C, Coindre JM, Amin MB, Pedeutour F and Weiss SW. Pseudosarcomatous myofibroblastic proliferations of the bladder: a clinicopathologic study of 42 cases. Am J Surg Pathol 2006; 30:787-794.

Authors Contribution:

UL: Concept and design of the case report, reviewed the literature, manuscript preparation and critical revision of the manuscript. **SSM:** Concept and review of literature and helped in preparing first draft of manuscript. **NMR:** Conceptualized the rare case report, literature search and interpreted, prepared first draft of manuscript and critical revision of the manuscript. **SKMM:** Concept, literature search, prepared first draft of manuscript and critical revision of the manuscript **LV:** Concept and review of case report. **SCG:** Concept and review of case report.

Source of Support: Nil, Conflict of Interest: None declared.