ORIGINAL ARTICLE

The morphology and incidence of the accessory foramen transversarium in human dried cervical vertebrae as well as their clinical significance in the Eastern Indian population

Rakesh Ranjan¹, Md. Zahid Hussain², Soni Kumari³, Vijay Kumar Singh⁴, Rashmi Prasad⁵

¹Assistant Professor, Department of Anatomy, Shri Krishna Medical College, Muzaffarpur, Bihar, India, ^{2,4}Tutor, ⁵Professor and Head, Department of Anatomy, Nalanda Medical College, Bihar, India, ³Tutor, Department of Anatomy, Patna Medical College, Patna, Bihar, India

Submission: 13-03-2022

Revision: 27-06-2022

Publication: 01-08-2022

ABSTRACT

Background: A characteristic feature of the cervical vertebrae (C1-C7) is the presence of a foramen tranversarium on the transverse process. The cervical vertebrae are the smallest in size as compared to the thoracic and lumbar vertebrae and are characterized by a foramen in each transverse process, which is not found in any other vertebra. Except for the seventh cervical vertebra, which transmits only the vertebral vein, this foramen transmits the vertebral artery, vein, and sympathetic nerves (a branch from the cervicothoracic ganglion) in all cervical vertebrae. Any deviation in the development of the foramen transversarium (FT) causes changes in the course, relationships, and structure (stenosis and lumen narrowing) of the vertebral artery and its associated structures. Aims and Objectives: The aims of this study were to establish the location, shape, size, and incidence of accessory FT in dry human cervical vertebrae of Eastern Indian population. Materials and Methods: An observational cross-sectional study was conducted on 170 dry cervical vertebrae (Typical-123 and Atypical-47) of unknown sex and age after getting approval from the Institutional Ethics Committee. Range, frequencies, percentage, mean, standard deviation, and P value were calculated. P<0.05 was taken as significant. Results: The foramen tranversarium in the transverse process is present in all 170 cervical vertebrae examined. Of the 170 cervical vertebrae, the accessory FT is found in 24 (14.12%) of the vertebrae. In both typical and atypical cervical vertebrae, the accessory FT is more common on the right side. On the axis vertebra, no accessory FT was found. Conclusion: Understanding the accessary FT and the considerable variation in different cervical vertebrae (C1-C7) in terms of their size, shape, and number of FT are essential for routine spine surgical procedures in the cervical region to avoid post-operative complications. This study is also important for the teaching and acknowledgement of undergraduate and postgraduate students in anatomy as well as in orthopedics, neurosurgery, and radiology departments.

Key words: Accessary foramen transversarium; Foramen transversarium; Typical cervical vertebrae; Vertebrae artery

INTRODUCTION

In cervical vertebrae, the transverse process is morphologically composite around the foramen transversarium (FT). The cervical vertebrae are the smallest in size as compared to the thoracic and lumbar vertebrae and are characterized by a foramen in each transverse process, which is not found in any other vertebra. The 1st and 2nd cervical vertebrae are called the atlas and axis vertebrae, respectively. Except for the seventh cervical vertebra, which transmits only the vertebral vein, this foramen transmits the vertebral artery, vein, and sympathetic nerves (a branch from the

Access this article online Website:

http://nepjol.info/index.php/AJMS DOI: 10.3126/ajms.v13i8.43777 E-ISSN: 2091-0576 P-ISSN: 2467-9100

Copyright (c) 2022 Asian Journal of Medical Sciences

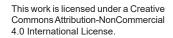



ASIAN JOURNAL OF MEDICAL SCIENCES

Address for Correspondence:

Dr. Vijay Kumar Singh, Department of Anatomy, Nalanda Medical College, Kankarbagh, Patna - 800 026, Bihar, India. Mobile: +91- 8210725653. E-mail: vkspmc@gmail.com

cervicothoracic ganglion) in all the cervical vertebrae. A FT is formed during the development of the cervical vertebra by the fusion of the costal element with the transverse element of the developing vertebra, entrapping the vertebral artery, vein, and sympathetic plexus. Any deviation in the development of the FT causes changes in the course, relationships, and structure (stenosis and lumen narrowing) of the vertebral artery and its associated structures. Bilateral stenosis of the vertebral artery and irritation of sympathetic nerves around it may present with basi-vertebral insufficiency and symptoms such as headaches, vertigo, and fainting attacks.¹ The cervical spine is comprised seven cervical vertebrae - C1-C7. It begins at the base of the skull and extends down to the thoracic vertebrae. The 1st, 2nd, and 7th cervical vertebrae are atypical, whereas the 3rd, 4th, 5th, and 6th cervical vertebrae are typical. The 7th cervical vertebra has vertebra prominens, the longest spinous process, and the process is not bifid. The cervical vertebrae are vertebral canals that enclose the spinal cord. The first cervical vertebra (atlas vertebra) is unique in that it is a ring-like structure that rotates around the second vertebral odontoid. The cervical vertebrae closest to the skull are the smallest.² The spine is small and bifid, the body is small and broad from side to side, whereas the vertebral foramen is large and triangular in shape.³ Variation in the number, size, and shape of FT affects the anatomical course of the vertebral vessels, which may cause pathological conditions like vertebra-basilar insufficiency. This occurs as a result of compression of the vertebral artery during neck movements and is characterized by headaches, migraines, and fainting attacks.⁴ The adult cervical vertebrae are characterized by the presence of a FT in the transverse process, which differentiates them from other vertebrae. The vertebral artery, vertebral vein, and sympathetic nerves from the inferior cervical ganglion pass through each of these foramen except the seventh. The vertebral artery enters its vertebral course at the level of the FT of the sixth cervical vertebra. The FT of the seventh cervical vertebra transmits only veins and is small or absent at times.5 The vertabral foramen is at times divided into anterior (larger) and posterior (smaller) parts by a fibrous or bony bridge. The accessory vertebral foramen is the smaller posterior part of the FT. The larger anterior part encloses the artery, and the smaller posterior part encloses the vertebral nerve and vertebral vein.⁶ The sixth cervical vertebra have an accessory FT, which is more common than the other vertebrae.7 The variations of the FT in number, size and shape have an embryological basis and may be related to the course of the vertebral artery and very rarely, the cervical vertebra may be without the FT.8

Aims and objectives

The purpose of this research is to establish the location, shape, size, and incidence of accessory FT in dry human

cervical vertebrae as well as its clinical significance in the Eastern Indian population and compares it with the incidence among various races in the world.

MATERIALS AND METHODS

An observational cross-sectional study was conducted on 170 dry cervical vertebrae (Typical-123 and Atypical-47) of unknown sex and age, which were available in the Departments of Anatomy, Orthopedics, and Forensic Medicine and Toxicology of Nalanda Medical College (Patna, Bihar, India) and Patna Medical (Patna, Bihar, India), Shri Krishna Medical College (Muzaffarpur, Bihar, India), Indira Gandhi Institute of Medical Sciences (Sheikhpura, Patna, Bihar, India). The study was pre-approved by the Institutional Ethics Committee (IEC) for the final permission. After obtaining the permission of IEC, the study was conducted. Among the 47 atypical cervical vertebrae, 18 are C1, 13 are C2, and 16 are C7. Each cervical vertebra is examined for the presence of an accessory FT. The study was carried out over a 3-year period, from September 2019 to July 2021. In each case where morphometric analysis was present and recorded, various observations were made. Representative photographs of different cervical vertebrae having accessory FT are taken using a digital camera.

Criteria for inclusion

The following criteria were included in the study:

The study will include dry and complete adult cervical vertebrae.

Criteria for exclusion

The following criteria were excluded from the study:

- 1. Partially broken or deformed specimens will be excluded from the study.
- 2. Specimens with osteoarthritis or evidence of past trauma or skeletal problems will be excluded from the study.
- 3. The cervical vertebrae of children were not included in the study.

Statistical analysis

Statistical analysis was carried out for 170 dry human cervical vertebrae. Microsoft Excel 16 is used to analyse data and create graphs. Version 22.0 of the SPSS (Statistical Package for the Social Sciences) Software was used for complex statistical data analysis like frequency analysis, percentage analysis, mean, standard deviation (SD), chisquare test, and P value. P < 0.05 was considered significant. An independent sample t-test was performed to compare the mean values of anteroposterior diameter and transverse diameter of FT between the right and left side.

RESULTS

A characteristic feature of the C1–C7 cervical vertebrae is the presence of a foramen tranversarium on the transverse process. The vertebral artery, veins, and sympathetic nerves are all transmitted through it. The foramen tranversarium in the transverse process is present in all 170 cervical vertebrae examined. Out of the 170 cervical vertebrae, the accessory FT is found in 24 (14.12%) of the vertebrae. Among these 24 vertebrae, 16 (9.41%) are typical and 8 (4.71%) are atypical cervical vertebrae. We observed in these 16 typical cervical vertebrae that 10 (5.88%) vertebrae have accessory FT on their right side, while 3 (1.76%) vertebrae have it on their left side and 3 (1.76%) vertebrae have bilateral accessory FT (Figures 1-3). Among eight atypical cervical vertebrae, 4 (2.35%) vertebrae have accessory FT on their right side, 3 (1.76%) vertebrae have it on their left side, and 1 (0.59%) vertebrae have bilateral accessory FT. In both typical and atypical cervical vertebrae, the accessory FT is

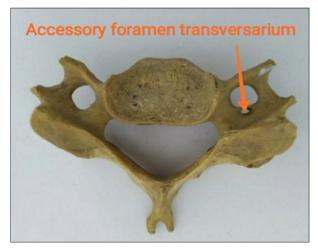

Figure 1: Unilateral (right-sided) accessory foramen transversarium in a typical cervical vertebra (C5)

more common on the right side. On the axis vertebra, no accessory FT was found (Figures 4-6). In typical cervical vertebrae, the accessory FT is much smaller than the main FT and is positioned posterior to it. The accessory foramen is separated from the main foramen by a thin bone bar. In atypical cervical vertebrae like atlas, the accessory FT is slightly smaller than the main FT, but in the seventh cervical vertebra, it is much smaller. The accessory FT is located posteriorly on the right side of the Atlas vertebra and laterally on the left side.

The above parameters of distribution of accessory foramen transversarium shown in Table -1 in details and graphically presented in Graph-1.

Many studies have been done by different authors on the variation of the number, size, and shape of FT in past studies shown in Table-2 in details.

In typical cervical vertebrae, the accessory foramen transversarium is much smaller than the main

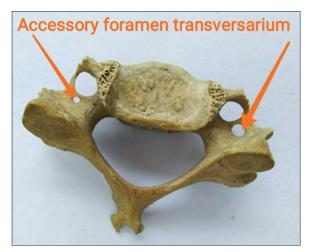

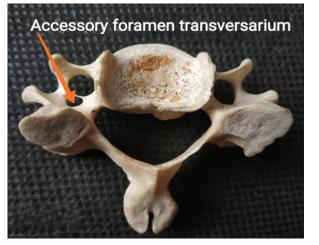

Figure 2: Unilateral (left-sided) double foramen transversarium in a typical cervical vertebra (C4)

Figure 3: Bilateral accessory foramen transversarium in a typical cervical vertebra (C4)

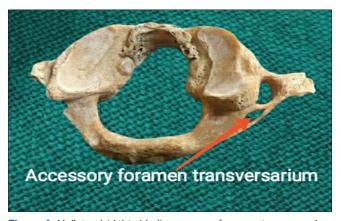

Figure 4: Unilateral (right-sided) accessory foramen transversarium in an atypical cervical vertebra (C1)

Asian Journal of Medical Sciences | Aug 2022 | Vol 13 | Issue 8

foramen transversarium and is positioned posterior to it. The accessory foramen is separated from

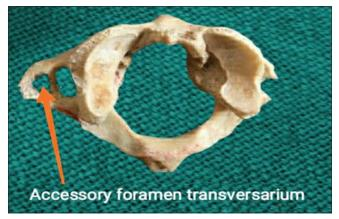

Figure 5: Unilateral (left-sided) accessory foramen transversarium in an atypical cervical vertebra (C1)



Figure 6: Bilateral accessory foramen transversarium in an atypical cervical vertebra (C7)

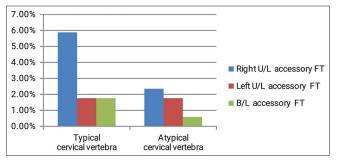

Graph 1: Side wise allocation of accessory foramen transversarium

the main foramen by a thin bone bar. In atypical cervical vertebrae like Atlas, the accessory foramen transversarium is slightly smaller than the main foramen transversarium, but in the seventh cervical vertebra, it is much smaller. The accessory foramen transversarium is located posteriorly on the right side of the Atlas vertebra and laterally on the left side.Individual cervical vertebrae from C1 to C7 showed a wide range of variations in the mean diameters of transverse foramina on the right and left sides.

- 1. Anteroposterior diameter- It was observed that maximum anteroposterior diameter was seen in C1 vertebrae with a mean value of 6.67±1.01 mm on left and 6.63±1.06 mm on right.
- 2. Transverse diameter- The widest range of transverse diameter was seen in C1 vertebrae with a mean value of 5.86±1.03 mm on left and 5.83±0.82 on right.

The variations in the mean diameters of anteroposterior diameter, transverse foramina on the right and left sides shown in Table-3 in details.

DISCUSSION

In the present study, we found that 14.12% (24) of cervical vertebrae were accessory foramen transversarium, which is very close to the findings of Patra Apurba et al.¹⁰, Akhtar M. J. et al.¹¹, Ramachandran K et al.¹², Chaudhari et al.¹³, and Murugan M et al¹⁶.

Among 170 cervical vertebrae, we observed that 24 (14.12%) with accessory foramen transversarium, of which 16 (9.41%) are typical and 8 (4.71%) are atypical, which is very close to the findings of Chaudhari et al¹³. We observed that 11.76% (20) of cervical vertebrae were U/L accessory foramen transversarium, which is very close to the findings of Kaya et al.⁴, Akhtar M.J. et al.¹¹, and Chaudhari et al¹³. We found that 2.35% (0.4) of the cervical vertebrae were B/L accessory foramen transversarium, which is very close to the findings of Sharma et al⁶, Akhtar M. J. et al.¹¹, Yadav Y et al.¹⁸, Murlimanju et al.¹⁹ and Patil NP et al²⁰. We observed that out of 16 typical cervical vertebrae, 10 (5.88%) were right U/L accessory foramen transversarium, and 3 (1.76%) were left with accessory

Table 1: Distribution of accessory foramen transversarium									
Parameters	U/L accessory FT		B/L accessory FT	Total					
	Right	Left							
Typical cervical vertebra	10 (5.88%)	3 (1.76%)	3 (1.76%)	16 (9.41%)					
Atypical cervical vertebra	4 (2.35%)	3 (1.76%)	1 (0.59%)	8 (4.71%)					
Total	14 (8.23%)	6 (3.52%)	4 (2.35%)	24 (14.12%)					

FT- Foramen transversarium

foramen transversarium, whereas out of 8 atypical cervical vertebrae, 4 (2.35%) were right U/L accessory foramen transversarium, and 3 (1.76%) were left with accessory foramen transversarium, which matches the findings of Akhtar M. J. et al¹¹.

In the present study, the maximum anteroposterior diameter of FT was found in C1 vertebrae with a mean value of 6.77 ± 1.01 mm on left and 6.63 ± 1.06 mm on the right side. The maximum transverse diameter was also found in C1 vertebrae with a mean value of 5.86 ± 1.03 mm on left and 5.83 ± 0.82 on right side. The p value was found to be > 0.05, signifying that there was no effect observed. This implies that there was no statistical difference in the parameters of the FT between the two sides. Though the mean values of transverse and anteroposterior diameters were on a higher on left side, this difference was not

Table 2: Comparison of studies about incidence of accessory FT by different authors

AuthorsAAA of study)	Year of study	No. of specimen studied	Incidence of accessory FT (in %)
Taitz et al. ¹⁴	1978	480	07%
Das S et al. ⁷	2005	132	1.5%
Sharma et al. ⁶	2010	200	08%
Kaya et al.⁴	2011	22	22.7%
Laxmi C et al. ¹⁵	2013	210	4.76%
Chaudhari el al.13	2013	133	23.15%
Rathnakar P et al. ⁹	2013	140	5.7%
Ramachandran K et al.12	2014	120	15.8%
Murugan M et al. ¹⁶	2014	150	12.6%
Katikireddi RS et al.17	2014	100	03%
Yadav Y et al. ¹⁸	2014	120	6.67%
Akhtar M J et al. ¹¹	2015	174	14.36%
Patra Apurba et al. ¹⁰	2015	150	22%
Present study	2020	170	14.12%

found to be statistically significant. These findings are in consistence with the study of Taitz C et al¹⁴, Gupta M 21 and Sangari SK. 22

Taitz C et al¹⁴ which showed that the maximum breadth was found in C1 vertebrae with mean value of 5.76 mm on left and 5.52 mm on the right side and also found that left FT was generally larger than the right. Another morphometric study of FT showed that anteroposterior diameter of left side had a mean value of 5.26 mm and right side 5.21 mm and the transverse diameter had a mean value of 5.84 mm on left and 5.78 mm on the right side.²¹

In a study on normal cervical vertebrae, FT showed a large variability in diameter in individual vertebrae. The anteroposterior diameter was 5.13 mm on the left side and 5.17 mm on the right, while the transverse diameter was 5.87 mm on the left and 5.69 mm on the right.²² Jaffar AA et al.²³, was analysed that mean diameter of FT of left and right side showed wide range of variations in individual cervical vertebrae from C1 to C7, but when compared between the two sides, these changes were found to be statistically insignificant.

Limitations of the study

In the beginning of our study, we wanted to incorporate radiological images of cervical spines along with dry cervical vertebrae to make this a comparative study. But, we later on limited our focus only on dry cervical vertebrae as the data was already extensive. Still, we believe that morphometric data of dry cervical vertebrae can be compared with data collected taking similar parameters from radiological images of cervical spine so

Table 3: Comparison of dimensions of foramen transversaria on right and left side in different cervical vertebra (C1-C7)

Vertebra	No.	Diametes	Righ	Right side		Left side	
		(mm)	Mean±SD	Range	Mean±SD	Range	Value
C1 1	18	APD	6.63±1.03	4.70-8.60	6.77±1.01	4.90-8.46	>0.05
		TD	5.83±0.82	4.70-7.50	5.86±1.03	4.05-8.55	
C2	13	APD	5.27±0.86	4.02-7.45	5.47±0.68	4.34-6.95	>0.05
		TD	5.06±0.81	3.80-6.80	5.32±0.83	3.76-7.08	
C3 31	31	APD	5.04±0.60	3.90-6.50	5.73±0.49	3.99-5.71	>0.05
		TD	6.21±0.93	4.08-7.55	6.34±0.53	5.50-7.65	
C4 31	31	APD	4.90±0.90	3.30-6.70	5.04±0.84	2.70-6.80	>0.05
		TD	6.01±0.91	4.04-7.90	6.03±0.74	3.80-7.71	
C5	31	APD	5.00±0.92	1.90-6.20	5.28±0.91	2.10-7.22	>0.05
		TD	5.95±1.16	2.40-7.62	6.01±1.01	2.74-7.16	
C6 30	30	APD	5.20±1.02	2.94-6.96	5.21±1.26	2.26-725	>0.05
		TD	5.66±1.11	2.51-8.02	5.21±1.33	2.52-7.40	
C7 16	16	APD	4.03±1.40	0.00-6.91	4.11±1.76	0.00-6.76	>0.05
		TD	5.16±1.86	0.00-8.75	5.26±2.04	0.00-8.20	

APD=Anteroposterior diameter, TD=Transverse diameter

that a complete morphometric data is obtained for future references.

CONCLUSION

In the present study, we observed that 24 (14.12%) of the cervical vertebrae were accessory FT, which are more common on the right side of both typical and atypical cervical vertebrae, and also that the incidence of bilateral accessory FT is less common than unilateral accessory FT. Clinicians must be aware of the accessory FT, because its presence can alter the path of vertebral vessels and nerves, resulting in a variety of complications for patients. Understanding the accessary FT and the considerable variation in different cervical vertebrae (C1-C7) in terms of their size, shape, and number of FT are essential for routine spine surgical procedures in the cervical region to avoid post-operative complications. Orthopedic surgeons, neurosurgeons, radiologists, physiotherapists, and many other clinical surgeons must understand the incidence, variation, and clinical importance of the accessory FT to avoid misdiagnosis in their clinical practice. This study is also important for the teaching and acknowledgement of undergraduate and postgraduate students in anatomy as well as in orthopedics departments.

ACKNOWLEDGMENTS

We gratefully acknowledge the heads of the Departments of Anatomy, Orthopedics, and Forensic Medicine and Toxicology of Nalanda Medical College (Patna, Bihar, India) and Patna Medical College (Patna, Bihar, India), as well as the heads of the Departments of Anatomy of Indira Gandhi Institute of Medical Sciences (Sheikhpura, Patna, Bihar), and Shri Krishna Medical College (Muzaffarpur, Bihar, India) for granting permission to carry out the study in their departments.

REFERENCES

- Standring S, Ellis H and Healy JC. Gray's Anatomy's Back: The Anatomical Basis of Clinical Practise. New York, USA: Elsevier, Churchill Livingstone; 2016. p. 718-719.
- Keith L and Arthur F. Dalley Moore. Clinical Oriented Anatomy. 7th ed. New York: Lippincott Williams and Wilkins; 2014. p. 982-985.
- 3. Vandana M and Suri RK. South Asian Edition of Snell's Clinical Anatomy by Regions. India: Wolters Kluwer; 2018. p. 790.
- Kaya S, Yilmaz ND, Pusat S, Kural C, Kirik A and Izci Y. An anthropological study of double foramen transversarium variance in ancient Byzantine cervical vertebrae is presented as a preliminary report. Turk Neurosurg. 2011;21(8):534-538. https://doi.org/10.5137/1019-5149.jtn.4456-11.1

- Ellis H. Foramen transversarium. In: Clinical Anatomy. 5th ed. Miami, MA: Blackwell Publishing; 2006. p. 325-328.
- Sharma A, Gupta V, Srivastava S and Singh K. Double foramen transversarium in the cervical vertebra: An osteological study. J Anat Soc India. 2010;59(2):229-231.

https://doi.org/10.1016/s0003-2778(10)80031-0

- Das S, Suri R and Kapur V. An osteological study with clinical implications of a double foramen transversaria. Int Med J. 2005;12:311-313.
- 8. Ysocki JL, Bubrowski M, and Reymond R. In humans, there are anatomical differences between the cervical vertebrae and the first thoracic vertebra. Via Med. 2003;62(3):357-363.
- Rathnakar P, Remya K and Swathi B. The cervical vertebrae's accessory foramen transversaria was studied. Nitte Univ J Health Sci. 2013;3(4):97-99.

https://doi.org/10.1055/s-0040-1703711

 Apurba P, Kaur H, Chhabra U, Kaushal S and Kumar U. An osteological study with clinical implications of a double foramen transversarium in a dry cervical vertebra. Indian J Oral Med.2015;6(6):7-9.

https://doi.org/10.4103/0976-6944.154599

 Akhtar MJ, Madhukar PK, Rahman S and Kashyap N. A morphometric analysis of the foramen transversarium of dried human cervical vertebrae. Int J Respir Med Sci. 2015;3(4): 912-916.

https://doi.org/10.5455/2320-6012.ijrms20150418

- Ramachandran K, Ravikumar PC and Manavalan MS. A study on the foramen transversarium in cervical vertebrae Int J Health Sci Res. 2014;4(12):178-183.
- Chaudhari ML, Maheria PB and Bachuwar SP. Double foramen transversarium in the cervical vertebra. Morphology and clinical importance. Indian J Basic Appl Med Res. 2013;8(2):1084-1088.
- Taitz C, Nathan H and Arensburg B. Anatomical observations of the foramina transversaria. J Neurol Neurosurg Psychiatry. 1978;41(2):170-176. https://doi.org/10.1136/jnnp.41.2.170

- Laxmi C, Shailesh P, Jatin G, Vipul C and Srushti R. The morphology and clinical significance of a double foramen transversarium in cervical vertebrae. Int J Respir Med. 2013;2(1):103-105.
- Murugan M and Verma S. The variance of the foramen transversarium of the dry cervical vertebrae was studied. Natl J Clin Anat. 2014;3(1):4-7. https://doi.org/10.1055/s-0039-1700714
- Katikirddi RS and Setty SN. In dried human cervical vertebra, the double foramen transversarium was studied. Int J Health Sci Res. 2014;4(1):59-61.
- Yadav Y, Goswami P and Bharihoke V. An osteological investigation of the foramen transversarium: Variations and clinical implications 2014;3(68):14562-14566. https://doi.org/10.14260/jemds/2014/3956
- Murlimanju BV, Prabhu LV, Shilpa K, Rai R, Dhananjaya KV and Jiji PJ. The prevalence, embryological basis, morphology, and surgical significance of cervical spine accessory transverse foramina. Turk Neurosurg. 2011;21(3):384-387.

https://doi.org/10.5137/1019-5149.jtn.4047-10.0

- Patil NP, Dhapate SS, Porwal S and Bhagwat VB. The incidence of accessory foramen transversaria in the cervical vertebra was studied. J Dent Med Sci. 2014;13(7):85-90. https://doi.org/10.9790/0853-13718587
- 21. Gupta M and Agarwal S. Morphometric study of foramina

Asian Journal of Medical Sciences | Aug 2022 | Vol 13 | Issue 8

transversaria and the incidence of accessory foramina in cervical spine of Indian population. J Clin Diagn Res. 2019;13(3):7-11. https://doi.org/10.7860/jcdr/2019/37362.12705

22. Sangari SK, Dossous PM, Heineman T and Mtui EP. Dimensions and anatomical variants of the foramen transversarium of typical cervical vertebrae. Anat Res Int. 2015;2015:391823. https://doi.org/10.1155/2015/391823

23. Jaffar AA, Mobarak HJ and Najm SA. Morphology of the foramen transversarium a correlation with causative factors. Al-Kindy Col Med J. 2004;2(1):61-64.

Authors Contribution:

RR- Concept and design of the study, prepared first draft of manuscript; MZH- Interpreted the results; reviewed the literature and manuscript preparation; SK, VKS- Concept, coordination statistical analysis and interpretation, preparation of manuscript and revision of the manuscript, RP- Help at various steps for study and for preparation of manuscript.

Work attributed to:

Department of Anatomy, Shri Krishna Medical College, Muzaffarpur - 842 004, Bihar, India.

Orcid ID:

- Dr. Rakesh Ranjan ⁽⁾ https://orcid.org/0000-0002-0156-5623
- Dr. Md. Zahid Hussain ^(b) https://orcid.org/0000-0002-6085-6551
- Dr. Soni Kumari ^(b) https://orcid.org/0000-0003-2359-6073
- Dr. Vijay Kumar Singh 6 https://orcid.org/0000-0002-7919-8800 Dr. Rashmi Prasad 6 https://orcid.org/0000-0001-5881-4822

Source of Support: Nil, Conflict of Interest: None declared.