Myocarditis associated with malarial fever: An unusual presentation



Anoop Kumar¹, Prachi Garg², Jai Prakash³, Gaurav Arya⁴, Kirti Berwal⁵, Ekal Arora⁶

^{1,6}Consultant, Department of Medicine, ^{3,4,5}Consultant, Department of Anesthesiology, Kainos Hospital, Rohtak, Haryana, India, ²Demonstrator, Department of Pathology, BPS Govt. Medical College, Sonipat, Haryana, India

Submission: 08-05-2022 Revision: 25-07-2022 Publication: 01-09-2022

ABSTRACT

Malaria is endemic in India and complicated malaria is usually caused by *Plasmodium* (P) *falciparum*, but *Plasmodium vivax* can also cause life-threatening conditions in some cases. We report one such case of 47 years male presenting with myocarditis associated with *P. vivax* malaria.

Key words: Plasmodium vivax; Malaria; Malarial myocarditis; ARDS

Access this article online

Website:

http://nepjol.info/index.php/AJMS **DOI:** 10.3126/ajms.v13i9.44940

E-ISSN: 2091-0576 P-ISSN: 2467-9100

Copyright (c) 2022 Asian Journal of Medical Sciences



This work is licensed under a Creative Commons Attribution-NonCommercial 4.0 International License.

INTRODUCTION

Malaria is a protozoan disease caused by *Plasmodium* species and transmitted by bite of infected female anopheles mosquito. It is endemic in around hundred countries over the world. Usually complications occur in *Plasmodium falciparum* infection but they are uncommon with *P. vivax* infection and myocarditis is one of the rare complications. This case report is about a 47-year-old male who presented with *P. vivax* malaria associated myocarditis.

CASE REPORT

A 47-year-old male presented with complains of highgrade intermittent fever, associated with chills and rigors for 5 days. He also complained of shortness of breath, headache, and abdominal discomfort for 1 day. There was no history suggestive of any chronic illness, that

is, diabetes mellitus, hypertension, cardiac illness, and respiratory problems. On physical examination, he was anxious, tachypnoeic, dyspnoeic with NYHA Class IV, febrile(101°F), pulse rate of 126/min, Spo, was 86% at room air, his blood pressure was 87/48 mmHg, bilateral crepts in chest on auscultation, tachycardia, S3 was audible, tenderness in the right hypochondrium, and no organomegaly on palpation. Rest of the systemic examination was normal. On investigation hemoglobin was 14.9g/dl, total leukocyte count 13700/ul, and platelets 80,000/ul. C-reactive protein was 211mg/l. PaO₂/FiO₂ ratio was 170. Liver function test revealed SGOT-70U/L and SGPT-103U/L. Malaria antigen test was positive for P. vivax antigen. Peripheral blood film examination showed schizont stage of *P. vivax* (Figure 1). Dengue NS1, Typhidot, and Scrub Typhus were negative. Blood test for leptospirosis was found negative. Kidney function test was within normal limits. Respiratory biofire panel was done

Address for Correspondence:

Dr. Jai Prakash, Consultant, Department of Anesthesiology, KainosHospital, Rohtak, Haryana - 124 001, India. **Mobile**: +91-9717513997. **E-mail**: jaiprakash275@gmail.com

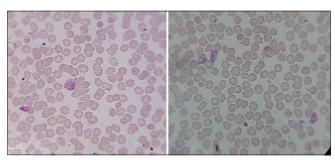

Figure 1: Plasmodium vivax in Giemsa-stained thin blood smear shizont stage present in peripheral blood

which came out negative, his sputum was sent for gram staining and culture sensitivity which were also found to be negative. RTPCR for COVID was negative. X-ray chest showed bilateral parahilar shadows. Echocardiography was suggestive of severe left ventricular (LV) systolic dysfunction (LVEF 25%), severe global LV hypokinesia, moderate mitral regurgitation, mild tricuspid regurgitation, and no pulmonary arterial hypertension, with dilated LV and inferior vena cava (diameter 24mm). Troponin levels were 22040ng/L. A diagnosis of complicated vivax malaria associated myocarditis with ARDS was made.

Patient was admitted in intensive care unit and managed with non-invasive ventilation (NIV) (FiO₂ 0.5, PEEP-8cmH₂O, pressure support-8cmH₂O), injection artesunate 120mg BD for 1 day then once daily for 2 days, Inj. Furosemide 20mg twice daily for 5 days, and other supportive measures. Patient responded well to treatment and his fever subsided, NIV support was weaned off (FiO₂30%, PEEP-6cmH₂O, PS-8cmH₂O) and patient was maintaining oxygen saturation on nasal pronge with O2 @ 2 L/min and within next 48 h, he was on room air. His blood investigations also showed improvement (Table 1). After 7 days, repeat ECHO was done which showed improved LVEF of 55% and patient was discharged in stable condition.

DISCUSSION

Many complications have been described in malaria such as cerebral malaria, liver dysfunction, ARDS, acute kidney injury, anemia, and metabolic acidosis, which are usually associated with *P. falciparum* infection. However, there are some case reports depicting these complications in *P. vivax* malaria patients.²⁻⁵ However, only few cases of myocarditis due to vivax malaria have been reported.^{6,7} Although an exact mechanism of cardiac involvement in malaria has not been described. Reports have suggested that capillary occlusion by malarial parasites and parasitized red blood cells could be the main factors causing myocardial damage.⁸ A major contribution of tumor necrosis factor (TNF)

Table 1: Investigation profile of the patient				
S no.	Investigations	Day 1	Day 4	Day 7
1	Hemoglobin (g/dl)	14.9	14.0	12.9
2	Total leucocyte	13700	12600	9600
	count (cells/ul)			
3	Platelet count	80000	68000	1.5lacs
4	CRP (mg/dl)	211	120	36
5	SGOT (U/L)	70	26	-
	SGPT (U/L)	103	47	
6	Malaria antigen test	Positive	-	Negative
7	Troponin (ng/L)	22040	-	230
8.	ECHO	LVEF 25%	-	LVEF
				55%

has also been observed in the inflammatory cascade with stimulation and migration of leukocytes, macrophages, and further amplification of inflammatory response. Andrade et al., Peported a strong relationship between increased levels of C-reactive protein, TNF-alpha, interferon (IFN)-gamma, IFN-gamma/IL-10 ratio, and the disease severity of *P. vivax* malaria.

Our case report signifies that *P. vivax* infection can cause life threatening complications. Hence, early detection and timely intervention can be lifesaving.

CONCLUSION

It is well known about p.falciparum infection tht it can manifest as various complications such as cerebral malaria, liver dysfunction, ARDS, acute kidney injury, anemia, myocarditis and metabolic acidosis. But, our case report is all about complication due to P.vivax, which is not common. So, we concluded from our case report that P.vivax can also manifest as life threatening complications like myocardititis and cannot be always considered as simple beningn infection.

REFERENCES

- Remme JH, Binka E and Nabarro D. Toward a framework and indicators for monitoring roll back malaria. Am J Trop Med Hyg. 2001;64(1-2 Suppl):76-84.
 - https://doi.org/10.4269/ajtmh.2001.64.76
- Limaye CS, Londhey VA and Nabar ST. The study of complications of vivax malaria in comparison with falciparum malaria in Mumbai. J Assoc Physicians India. 2012;60:15-17.
- Barcus MJ, Basri H, Picarima H, Manyakori C, Sekartuti XX, Elyazar I, et al. Demographic risk factors for severe and fatal vivax and falciparum malaria among hospital admissions in Northeastern Indonesian Papua. Am J Trop Med Hyg. 2007;77(5):984-991.
 - https://doi.org/10.4269/ajtmh.2007.77.984
- Tjitra E, Anstey NM, Sugiarto P, Warikar N, Kenangalem E, Karyana M, et al. Multidrug-resistant *Plasmodium vivax* associated with severe and fatal malaria: A prospective study in Papua, Indonesia. PLoS Med. 2008;5(6):e128.

- https://doi.org/10.1371/journal.pmed.0050128
- Gera C and Dhanoa J. Vivax-induced ARDS: Report of two 5. cases. J Assoc Physicians India. 2010;58:48-50.
- Günther A, Grobusch MP, Slevogt H, Abel W and Burchard GD. Myocardial damage in falciparum malaria detectable by cardiac troponin T is rare. Trop Med Int Health. 2003;8(1):30-32. https://doi.org/10.1046/j.1365-3156.2003.00978.x
- Franzen D, Curtius JM, Heitz W, Höpp HW, Diehl V, Hilger HH. Cardiac involvement during and after malaria. Clin Invest. 1992;70(8):670-673.
 - https://doi.org/10.1007/bf00180283

- 8. Warrell DA, Turner GD and Francis N. Pathology and pathophysiology of human malaria. In: Warrell DA and Gilles HM, editors. Essential Malariology. 4th ed. London, UK: Arnold; 2002. p. 246.
- Clark IA, Chaudhri G and Cowden WB. Roles of tumour necrosis factor in the illness and pathology of malaria. Trans R Soc Trop Med Hyg. 1989;83(4):436-440. https://doi.org/10.1016/0035-9203(89)90240-x
- 10. Andrade B, Reis-Filho A and Souza-Neto SM. Severe Plasmodium vivax malaria exhibits marked inflammatory imbalance. Malaria J. 2010;9:13. https://doi.org/10.1186/1475-2875-9-13

Authors' Contributions:

AK- First draft of case report, PG- Draft, proof reading, and editing of case report, JP- Concept and editing of case report, GA- Diagnosis and management of case, KB- Guidance for case management, and EA- Management of case.

Kainos Hospital, Rohtak- 124 001, Haryana, India.

- Dr. Anoop Kumar- 10 https://orcid.org/0000-0003-1766-0497
- Dr. Prachi Garg- https://orcid.org/0000-0001-9081-6713
 Dr. Jai Prakash- https://orcid.org/0000-0002-4884-5374
- Dr. Gaurav Arya-10 https://orcid.org/0000-0002-5353-1089
- Dr. Kirti Berwal- https://orcid.org/0000-0003-2036-4445
- Dr. Ekal Arora- https://orcid.org/0000-0001-7691-6814

Source of Funding: None, Conflicts of Interest: None.