A rare case of left ventricular thrombus with ischemic MCA stroke in a lady with Crohn's disease



Manamita Mandal¹, Vasudev S Parashar², Praveen Kumar Yadav³, Amar Kumar Misra⁴, Joydeep Mukherjee⁵, Bijendra Mohanty⁶, Sanjay Kumar⁷

^{1,5}Assistant Professor, ⁶Senior Resident, Department of Neuromedicine, Nil Ratan Sircar Medical College and Hospital, Kolkata, West Bengal, ²Assistant Professor, Department of Neurology, SMS Medical College and Hospital, Jaipur, Rajasthan, ³Director, Arogyam Neuro Centre, Durgapur, West Bengal, ⁴Professor and Head, ⁷Professor, Department of Neurology, Patna Medical College, Patna, Bihar, India

Submission: 15-02-2023 Revision: 02-06-2023 Publication: 01-07-2023

ABSTRACT

We report a case of Crohn's disease (CD) presenting as a thromboembolic middle cerebral artery stroke due to a left ventricular (LV) thrombus in a 50-year-old lady. The proinflammatory and procoagulant state reported in CD seems responsible for this. The patient was managed with conservative treatment, but she died quickly. The findings highlight the rare occurrence of LV thrombus in a patient of CD as well as the need for aggressive control of disease activity with disease-modifying drugs at an earlier phase of treatment.

Key words: Crohn's disease; Inflammatory bowel disease; Left ventricular thrombus; Thromboembolism; Prothrombotic state; Middle cerebral artery infarct

Access this article online

Website:

http://nepjol.info/index.php/AJMS **DOI:** 10.3126/ajms.v14i7.52547

E-ISSN: 2091-0576 P-ISSN: 2467-9100

Copyright (c) 2023 Asian Journal of Medical Sciences



This work is licensed under a Creative Commons Attribution-NonCommercial 4.0 International License.

INTRODUCTION

Crohn's disease (CD) is a chronic inflammatory disorder associated with a two- to three-fold higher risk of thromboembolic events compared to subjects without CD, especially during acute exacerbations. To date, the prevalence of inflammatory bowel disease (IBD)-associated cardiac intraventricular thrombus formation is not well established. Intracardiac thrombus is an unusual site.

IBD is a recognized risk factor for thromboembolic complications due to multifactorial mechanisms, namely, platelet activation, increased levels of fibrinogen,

coagulation factor II, V, VII, VIII, X, and XI as well as impaired fibrinolysis, and endothelial dysfunction.³

The risk of arterial thrombotic events in CD has been less well delineated and reported as isolated case reports in medical literature.⁴ Any artery can be affected such as coronary, splanchnic, iliac, renal, or branches of the aorta.⁵ No risk factor has been identified in a substantial number of patients with IBD who develops thrombosis for unknown reasons.⁶

However, thrombus formation in IBD is important because it occurs in young population, often in unusual sites and has a high mortality.⁶ Embolic stroke with left ventricular

Address for Correspondence:

Dr. Joydeep Mukherjee, Department of Neuromedicine, Nil Ratan Sircar Medical College and Hospital, Kolkata - 700 014, West Bengal, India. **Mobile**: +91-9836510228. **E-mail**: joydeepdoc@gmail.com

(LV) thrombus in subjects with CD is rare and only three patients with CD have been reported so far.^{7,8} The exact pathophysiology of stroke in IBD is still not clear.⁹ We report an unusual case of LV thrombus with ischemic stroke in a subject with CD.

HISTORY

A 53-year-old lady was brought to the emergency ward with a history of sudden onset of left hemiparesis and dysarthria.

General examination revealed thin built, moderate anemia, emaciation, and a colostomy bag in the right iliac fossa. The pulse was irregular, low volume and the pulse rate was 100 per min. Her blood pressure was 122/78 mmHg. Her body weight was 45 kg and BMI was 17. There was a history of weight loss of 5 kg.

Neurological survey showed she had a complete left-sided hemiparesis with a power of grade three (Medical Research Council grading) in the extensor group in the upper limb and flexor group of lower limb. There was left-sided hemineglect. Keeping in mind about the need of thrombolysis, noncontrast computerized tomography (CT) brain was done immediately and it was normal.

National Institute of health stroke scale score was 11 and Alberta stroke program early CT score was ten. Although the patient arrived within the window period for thrombolysis (within 2.5 h of stroke onset), it could not be given because the patient underwent ileal resection with jejunoileal anastomosis for subacute intestinal obstruction just 2 weeks before. Magnetic resonance imaging (MRI) brain and CT abdomen are shown in Figure 1a and b, respectively. There was apical systolic murmur on cardiovascular system examination.

Routine blood examination showed hypochromic, microcytic anemia with a hemoglobin level of 8.5 g/dL, ESR of 50 mm fall in the 1st h, neutrophilic leukocytosis, and thrombocytosis with a platelet count of 5.00.000/cu.mm. There were immature platelets and it was abnormally raised (immature platelet fraction [IPF] % was 8). C-reactive protein (CRP) was raised, and it was 20 in the preoperative state and 26 in the postoperative period. Liver function tests showed hypoalbuminemia (2.5 g/dL).

Prothrombotic workup including lupus anticoagulant panel, APLA, Factor V Leiden mutation, Factor VIII, protein C, protein S activity, and antithrombin level were normal. Hyper-homocysteinemia was found, and it was 30 micromol/L (normal – 5–15 micromol/L).

ECG showed sinus tachycardia and occasional ventricular ectopics. Echocardiography showed normal LV systolic

function, Grade I diastolic dysfunction with an ejection fraction of 55%. There was a pedunculated mobile mass of size 2 cm×0.5 cm at the apex of the left ventricle.

Histopathological examination revealed transmural involvement of the intestinal wall with non-caseating, non-confluent granulomas (Figure 1c). There was deep fissuring into muscularis propria with strictures, cryptitis, crypt abscess, serosal vascular congestion as well as fibrinous exudates supporting the diagnosis of CD.

Contrast-enhanced cardiac MRI confirmed the presence of LV thrombus (Figure 1d). Preoperative CECT abdomen revealed stricture with intestinal obstruction, enterolith with no significant lymphadenopathy. The grossly resected ileal sample showed thick intestinal wall, creeping fat, stricture, shortened mesentery, focal ulceration, and enterolith.

She was treated with antiplatelets, subcutaneous low-molecular weight heparin (LMWH), intravenous albumin infusion, Vitamin B12, and folic acid supplementation as well as supportive care.

Opinion from gastroenterologist was taken for immunomodulatory therapy and nutritional rehabilitation. They advised to continue supportive care. They were not in favor of giving immediate immunomodulatory therapy because of risk of infectious complications.

Cardiology opinion was taken for fibrinolytic therapy and they advised to give subcutaneous LMWH only. They did not advise fibrinolytic therapy because of the risk of hemorrhagic transformation of the cerebral infarct.

However, the patient died suddenly within 1 week of admission due to cardiopulmonary failure following fatal ventricular arrhythmia.

DISCUSSION

Thrombosis is a well-recognized complication in subjects with IBD and it is a prime cause of morbidity and mortality of the patient. Venous sinus thrombosis is the more common type of stroke in IBD as compared to arterial stroke as observed in a previous study of 7199 patients with IBD with only seven cases of cerebrovascular disease. ¹⁰ Only a few pieces of literature are available and summarized here. Among cases of stroke in CD, the risk is three-fold in those below 50 years as compared to elderly. ¹¹ The risk is more common in women compared to men. ¹² The age of onset of stroke of our patient with CD is relatively young and this emphasizes the fact that CD is an important but underrecognized cause of stroke in the young. Most arterial thromboembolic phenomena have been reported in the postoperative period. ¹¹

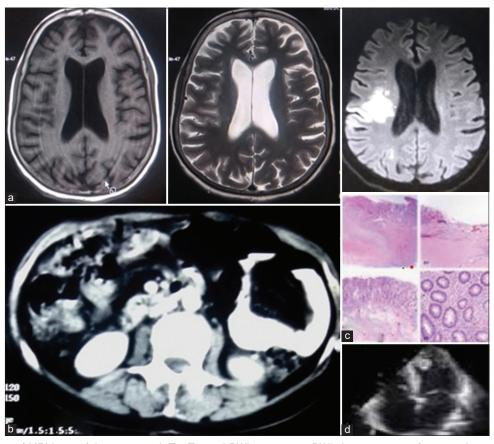

Figure 1: (a) Images of MRI brain of the patient with T1, T2, and DWI sequences. DWI showing acute infarct in right middle cerebral artery territory; (b) Images of Contrast CT Abdomen showing thick edematous bowel loops; (c) Transmural involvement, noncaseating, non-confluent granulomas, deep fissuring into muscularis propria with strictures, cryptitis, and crypt abscess, serosal vascular congestion; (d) 2D-Echo showing clot in left ventricle

Surgery for CD can be complicated by an enhanced inflammatory response as measured by CRP.¹³ Other risk factors for arterial stroke as reported in previous studies in active CD include Vitamin B6 deficiency, leading to hyperhomocysteinemia and iron deficiency anemia.^{14,15} Thrombocytopenia and anemia have been observed as potential risk factor for stroke in laboratory analysis.¹⁶

Our patient developed acute ischemic stroke in the right anterior circulation on the fourteenth postoperative day, and this was associated with heightened CRP level than preoperative phase. An active disease with pancolitis was present and it was evidenced from the post-operative clinical status, raised ESR, leukocytosis, high CRP, thrombocytosis, raised IPF, hyperhomocysteinemia as well as iron deficiency anemia.

All stages of the coagulation cascade are thought to be operative in the pathogenesis of IBD.¹⁷ This is the basis for the use of heparin in IBD with thromboembolic complications as well as decreased incidence of thromboembolic complications in patients with von Willebrand disease and hemophilia.¹⁸ Platelet leukocyte

aggregates (PLAs) are increased in subjects with IBD compared to healthy and inflammatory controls.¹⁹ PLAs cause microinfarction and promote thrombus formation by increasing the production of tissue factor.²⁰

MRI is the gold standard investigation for the assessment of cardiac mass.²¹ We did contrast-enhanced cardiac MRI to exclude pseudothrombus-like cardiac tumors (myxoma or fibroma) and vegetations. There are no standard guidelines for the management of ischemic stroke in subjects with IBD. However, Simmons et al., said patients should be treated with aspirin within the first 24–48 h of stroke onset.^{22,23}

Joshi et al., suggested all cases of stroke in subjects with IBD should be treated with aspirin and modification of atherosclerotic risk factors. Prophylactic doses of LMWH are widely used in subjects with IBD if there is accelerated disease activity, evidence of gastrointestinal complications, during surgical intervention, or episodes of sepsis as recommended by the British Society of Gastroenterology. 4

Anticoagulants to prevent further thrombotic episodes are controversial because of the risk of bleeding though patients have been treated with anticoagulants without bleeding.²⁵ Heparin induces activation of the fibrinolytic system.²⁶ The use of disease modifiers in CD in the perioperative period needs to be patient centric as a surgery carries the risk of infectious complications.²⁷

Kwak et al., showed early immunomodulatory therapy is more effective than conventional therapy in inducing remission but not in preventing relapse.²⁸ We treated our patient with antiplatelets (aspirin), subcutaneous LMWH, albumin infusion, Vitamin B12, and folic acid supplementation. We intended to use immunomodulatory therapy in our subject, but the patient died with a rapid downhill course following an attack of fatal ventricular arrhythmia.

This case report highlights few things that are rare but important from the perspective of diagnosis to management. LV thrombus in our subject with CD is a rare occurrence. Moreover, cerebral arterial thromboembolic phenomenon seen in our patient is rare in comparison to the more common incidence of venous sinus thromboembolism in subjects with CD. Only three cases of cerebral arterial thromboembolic stroke with LV thrombus in subjects with CD have been reported so far. LV thrombus with normal LV ejection fraction is also uncommon and is very likely due to PLA rather than cardiac causes.

Limitations of the study

Platelet-leukocyte aggregation study could not be arranged in our case because of the lack of resources.

This is a single case report. Series of cases are required to draw conclusion about the management strategy.

CONCLUSION

Subjects with CD are susceptible to have LV thrombus even in the presence of normal LV ejection fraction and this may rarely be accompanied by thromboembolic ischemic stroke. Caution should be exercised in identifying the cardiac source of embolism in subjects with CD presenting with acute stroke. Further study is required to establish whether immunomodulatory and fibrinolytic therapy will be of benefit in the critical state.

ACKNOWLEDGEMENT

We acknowledge the help of patient and her relatives for cooperating with us throughout the period of hospital stay.

REFERENCES

- Harbord M, Annese V, Vavricka SR, Allez M, Barreiro-de Acosta M, Boberg KM, et al. The first European evidence-based consensus on extra-intestinal manifestations in inflammatory bowel disease. J Crohns Colitis. 2015;10(3):239-254.
 - https://doi.org/10.1093/ecco-jcc/jjv213
- Springston C and Greenspan A. Left ventricular thrombus in a patient with active Crohn's disease: A case report: 965. Am J Gastroenterol. 2010;105:S349.
- Rottenstreich A, Diminsky M, Granovsky SG, Mishael T, Roth B, Spectre G, et al. Assessment of the procoagulant potential and associated risk factors in pregnant patients with inflammatory bowel diseases. Eur J Intern Med. 2019;65:63-68.
 - https://doi.org/10.1016/j.ejim.2019.04.013
- Ha C, Magowan S, Accortt NA, Chen J and Stone CD. Risk of arterial thrombotic events in inflammatory bowel disease. Am J Gastroenterol. 2009;104(6):1445-1451.
 - https://doi.org/10.1038/ajg.2009.81
- Di Fabio F, Obrand D, Satin R and Gordon PH. Intra-abdominal venous and arterial thromboembolism in inflammatory bowel disease. Dis Colon Rectum. 2009;52(2):336-342.
 - https://doi.org/10.1007/DCR.0b013e31819a235d
- Jackson LM, O'Gorman PJ, O'Connell J, Cronin CC, Cotter KP and Shanahan F. Thrombosis in inflammatory bowel disease: Clinical setting, procoagulant profile and factor V Leiden. QJM. 1997;90(3):183-188.
 - https://doi.org/10.1093/qjmed/90.3.183
- Rasalingam R, Saeed IM, Woodard PK and Pérez JE. Left ventricular thrombus in the setting of normal left ventricular function in patients with Crohn's disease. Echocardiography. 2016;33(1):145-149.
 - https://doi.org/10.1111/echo.13081
- Iyer A, Marney L, Ipp S, Bough G, McCoombe D and Tam R. Recurrent left ventricular thrombus in Crohn's disease: A rare presentation. Asian Cardiovasc Thorac Ann. 2014;22(1):86-88. https://doi.org/10.1177/0218492312467638
- Keller JJ, Wang J, Hwang YL, Chou CC, Wang LH, Hsu JL, et al. Increased risk of stroke among patients with Crohn's disease: A population-based matched cohort study. Int J Colorectal Dis. 2015;30(5):645-653.
 - https://doi.org/10.1007/s00384-015-2132-y
- Talbot RW, Heppell J, Dozois RR and Beart RW Jr. Vascular complications of inflammatory bowel disease. Mayo Clin Proc. 1986;61(2):140-145.
 - https://doi.org/10.1016/s0025-6196(12)65200-8
- 11. Andersohn F, Waring M and Garbe E. Risk of ischemic stroke in patients with Crohn's disease: A population-based nested case-control study. Inflamm Bowel Dis. 2010;16(8):1387-1392.
 - https://doi.org/10.1002/ibd.21187
- Xiao Z, Pei Z, Yuan M, Li X, Chen S and Xu L. Risk of stroke in patients with inflammatory bowel disease: A systematic review and meta-analysis. J Stroke Cerebrovasc Dis. 2015;24(12): 2774-2780.
 - https://doi.org/10.1016/j.jstrokecerebrovasdis.2015.08.008
- Van Overstraeten AD, Van Hoef S, Vermeire S, Ferrante M, Fieuws S, Wolthuis A, et al. Postoperative inflammatory response in Crohn's patients: A comparative study. J Crohns Colitis. 2015;9(12):1127-1131.
 - https://doi.org/10.1093/ecco-jcc/jjv161
- Younes-Mhenni S, Derex L, Berruyer M, Nighoghossian N, Philippeau F, Salzmann M, et al. Large-artery stroke in a young

- patient with Crohn's disease. Role of Vitamin B6 deficiencyinduced hyperhomocysteinemia. J Neurol Sci. 2004;221(1-2):113-115.
- https://doi.org/10.1016/j.jns.2004.03.016
- 15. Dubyk MD, Card RT, Whiting SJ, Boyle CA, Zlotkin SH and Paterson PG. Iron deficiency anemia prevalence at first stroke or transient ischemic attack. Can J Neurol Sci. 2012;39(2): 189-195
 - https://doi.org/10.1017/s0317167100013214
- 16. Katsanos AH, Kosmidou M, Giannopoulos S, Katsanos KH, Tsivgoulis G, Kyritsis AP, et al. Cerebral arterial infarction in inflammatory bowel diseases. Eur J Intern Med. 2014;25(1):37-44. https://doi.org/10.1016/j.ejim.2013.08.702
- 17. Koutroubakis IE. Unraveling the mechanisms of thrombosis in inflammatory bowel disease. Am J Gastroenterol. 2001;96(5):1325-1327.
 - https://doi.org/10.1111/j.1572-0241.2001.03846.x
- 18. Danese S, Papa A, Saibeni S, Repici A, Malesci A and Vecchi M. Inflammation and coagulation in inflammatory bowel disease: The clot thickens. Am J Gastroenterol. 2007;102(1):174-186. https://doi.org/10.1111/j.1572-0241.2006.00943.x
- 19. Irving PM, Macey MG, Shah U, Webb L, Langmead L and Rampton DS. Formation of platelet-leukocyte aggregates in inflammatory bowel disease. Inflamm Bowel Dis. 2004;10(4):
 - https://doi.org/10.1097/00054725-200407000-00007
- 20. Joshi D, Dickel T, Aga R and Smith-Laing G. Stroke in inflammatory bowel disease: A report of two cases and review of the literature. Thromb J. 2008;6(1):2.
 - https://doi.org/10.1186/1477-9560-6-2
- 21. Yan SL, Russell J, Harris NR, Senchenkova EY, Yildirim A and Granger DN. Platelet abnormalities during colonic inflammation. Inflamm Bowel Dis. 2013;19(6):1245-1253.

- https://doi.org/10.1097/MIB.0b013e318281f3df
- Palaskas N, Thompson K, Gladish G, Agha AM, Hassan S, lliescu C, et al. Evaluation and management of cardiac tumors. Curr Treat Options Cardiovasc Med. 2018;20(4):29.
 - https://doi.org/10.1007/s11936-018-0625-z
- 23. Simmons BB, Yeo A, Fung K, American Heart Association and American Stroke Association. Current guidelines on antiplatelet agents for secondary prevention of noncardiogenic stroke: An evidence-based review. Postgrad Med. 2010;122(2):49-53.
 - https://doi.org/10.3810/pgm.2010.03.2121
- 24. Carter MJ, Lobo AJ, Travis SP, IBD Section and British Society of Gastroenterology. Guidelines for the management of inflammatory bowel disease in adults. Gut. 2004;53(Suppl 5): V1-V16.
 - https://doi.org/10.1136/gut.2004.043372
- 25. Pessin MS, Estol CJ, Lafranchise F and Caplan LR. Safety of anticoagulation after hemorrhagic infarction. Neurology. 1993;43(7):1298-1303.
 - https://doi.org/10.1212/wnl.43.7.1298
- 26. Upchurch GR, Valeri CR, Khuri SF, Rohrer MJ, Welch GN, MacGregor H, et al. Effect of heparin on fibrinolytic activity and platelet function in vivo. Am J Physiol. 1996;271(2 Pt 2):H528-H534.
 - https://doi.org/10.1152/ajpheart.1996.271.2.H528
- 27. Nickerson TP and Merchea A. Perioperative considerations in Crohn disease and ulcerative colitis. Clin Colon Rectal Surg. 2016;29(2):80-84.
 - https://doi.org/10.1055/s-0036-1580633
- 28. Kwak MS, Kim DH, Park SJ, Kim TI, Hong SP, Kim WH, et al. Efficacy of early immunomodulator therapy on the outcomes of Crohn's disease. BMC Gastroenterol. 2014;14(1):85.
 - https://doi.org/10.1186/1471-230X-14-85

Authors Contribution:

MM - Concept and design of the study, interpretation of result, revision of manuscript; VSP- Literature review, interpretation of result, manuscript preparation; PKY - Manuscript preparation and revision; AKM and JM- Concept, preparation of manuscript, revision of manuscript; BM and SK- Preparation of manuscript, revision of manuscript.

Work attributed to:

Department of Neuromedicine, Nil Ratan Sircar Medical College and Hospital, Kolkata -700014, West Bengal, India.

Dr. Manamita Mandal - 6 https://orcid.org/0000-0002-7270-9727

Dr. Vasudev S. Parashar - 6 https://orcid.org/0000-0002-7107-5742

Dr. Praveen Kumar Yadav - 10 https://orcid.org/0000-0001-6694-9452

Dr. Faveeti Millar Tade - © https://orcid.org/0000-0002-0971-1218
Dr. Joydeep Mukherjee - © https://orcid.org/0000-0003-0056-1150
Dr. Bijendra Mohanty - © https://orcid.org/0000-0003-4229-5612
Dr. Sanjay Kumar - © https://orcid.org/0000-0002-5068-6405

Source of Support: None, Conflicts of Interest: None.