Thyroglossal cyst – A retrospective analysis in a tertiary care center



Debajit Sarma¹, Mridusmita Gohain², Mubeez Mustafa Badusha³, Shankhadhwaj Borah⁴, Rupanjita Sangma⁵, Adity Sharma⁶

^{1,2}Assistant Professor, ^{3,4}Postgraduate Trainee, ⁵Professor and Head, Department of ENT, Assam Medical College and Hospital, ⁶Professor and Head, Department of Pathology, Assam Medical College and Hospital, Dibrugarh, Assam, India

Submission: 03-10-2023

Revision: 29-11-2023

Publication: 01-01-2024

ABSTRACT

Background: Thyroglossal duct cyst (TGDC), one of the most common congenital neck lesions, is due to the persistence and dilatation of remnants of an epithelial tract, formed during migration of the thyroid in embryogenesis. **Aims and Objectives:** The objective was to study the location of TGDC in different age and sex groups and variations in presentation. **Materials and Methods:** A retrospective study was carried out in the Department of ENT at Assam Medical College and Hospital, Dibrugarh from July 2018 to June 2023. The diagnosis was made on the basis of fine-needle aspiration cytology and ultrasonography. **Results:** A total of 25 cases were analyzed. Majority of them belonged to the age group of 11–20 years. Male: female ratio was 2:3. Nearly 100% of cases had a chief complaint of midline neck swelling that moves with protrusion of the tongue. Most common site of occurrence is the infrahyoid region. Nearly 80% of cases underwent Sistrunk operation. **Conclusion:** Thyroglossal cyst with its varied presentation is notorious for recurrence. Proper evaluation and excision are the keys toward successful outcomes.

Key words: Embryological duct cyst; Neck mass, Sistrunk operation

Access this article online

Website:

http://nepjol.info/index.php/AJMS

DOI: 10.3126/ajms.v15i1.59031 **E-ISSN:** 2091-0576

P-ISSN: 2467-9100

Copyright (c) 2024 Asian Journal of Medical Sciences



This work is licensed under a Creative Commons Attribution-NonCommercial 4.0 International License.

INTRODUCTION

A thyroglossal duct cyst (TGDC) is the most common congenital neck mass and the second-most common of all childhood cervical neck masses after cervical lymphadenopathy.¹

During development, the thyroid descends through the tongue and passes caudally with an intimate relationship to the hyoid bone. It finishes in the anterior neck overlying the trachea and laryngeal cartilage. The duct has been found posterior to the hyoid bone, in one-third of the cases. The duct may fail to involute during the 8–10 weeks of gestation and as a result an abnormal cyst may arise anywhere along the tract and may contain thyroid tissue. The thyroglossal fistula also manifests as anterior midline neck mass from foramen cecum to the thyroid gland, typically before 20 years of age.²

In general, the vertical location of TDCs is described as lingual, supra-hyoid (including submental), thyrohyoid (between the hyoid bone and thyroid cartilage), or suprasternal.³

Below the level of hyoid bone, it occasionally presents as a mobile, non-tender, non-lobular neck swelling.⁴

Thyroglossal ducts and fistulas are often asymptomatic.¹

Mass and infection, either as a single or recurrent event, are the two main presenting symptoms of TGDC.⁵ Although the TGDC is a congenital anomaly and most commonly presents in a pediatric age group, it is important to realize that it can appear in adults as well.⁶ These lesions may harbor thyroid tissue, and as such, they can harbor malignancy.⁷

Address for Correspondence:

Dr. Shankhadhwaj Borah, Post Graduate Trainee, Department of ENT, Assam Medical College and Hospital, Dibrugarh, Assam, India. **Mobile:** +91-9864691840. **E-mail:** shankhborah@gmail.com.

Aims and objectives

To study the location of Thyroglossal duct cyst in different age and sex groups and it's variations in presentation.

MATERIALS AND METHODS

This retrospective study was carried out in the Department of ENT at Assam Medical College and Hospital, Dibrugarh from July 2018 to June 2023.

The aims and objectives were to study the age and sex predilection, and variation in presentation in the neck.

Diagnosis was made on the basis of clinical examination, ultrasonography, and cytological analysis of patients. On ultrasonography, TGDC had a varied appearance ranging from a homogenous anechoic mass with posterior wall enhancement to a pseudo solid mass due to proteinaceous secretions or a mass with a heterogeneous echo pattern due to previous hemorrhage or infection.

All patients diagnosed with TGDC have undergone excision if the site is above the level of the hvoid bone. Whereas those presenting with a thyroglossal cyst at or below the level of hyoid bone underwent a Sistrunk operation, removing the cyst, the duct, and part of the body of hyoid bone up to the foramen cecum, transecting its tract.

The charts prepared were reviewed, and the following information was recorded: age of presentation, sex

Table 1: Age-wise distribution of cases			
Age (in years) No. of a midline neck mass		Percentage (%)	
1–10	5	20	
11–20	6	24	
21–30	4	16	
31–40	3	12	
41–50	3	12	
51–60	2	8	
>60	2	8	

Table 2: Gender-wise distribution of cases			
Gender	No. of cases	Percentage (%)	
Male	10	40	
Female	15	60	
Total ratio		2:3	

Table 3: Year-wise distribution of cases in terms of gender ratio

Year	No. of cases	Male: female ratio
2018	6	1:2
2019	5	2:3
2020	2	1:1
2021	3	1:2
2022	5	2:3
2023	4	1:1

Asian Journal of Medical Sciences | Jan 2024 | Vol 15 | Issue 1

predilection, clinical features, site of the neck mass, preoperative cytological analysis, surgery performed, and postoperative histopathological diagnosis, and complications. All collected data were fed into the computer for statistical analysis. The Statistical Package for the Social Sciences and Epi Info 2000 programs was used.

RESULTS

In our study, we found that the second decade of life comprised 24% of the cases (Table 1). Whereas the first decade of life comprised 20% of cases and the third decade of life had 16%. The 4th and 5th decades comprised 12% of cases and the 6th and 7th decades had 8% of cases, respectively.

Table 2 shows the Male: female ratio was 2:3. According to Table 3, the year 2018 showed a maximum number of six cases, with Male: female ratio of 1:2. On the other hand, the year 2020 showed a minimum number of two cases, with Male: female ratio of 1:1.

Among the symptoms, midline swelling that moves on protrusion of the tongue was the most common presentation in almost 100% of cases, whereas pain over swelling comprised 32% of cases, and 8% presented with fever due to infection, as depicted in table 4. Dysphagia with foreign body sensation comprised 4% of cases.

According to Figure 1, out of 25 cases,80% underwent sistrunk operation as shown in Figure 2, while 20% underwent excision. The most common site of occurrence was found to be

Table 4: Most common presenting symptom		
Symptoms	No. of cases	Percentage
Midline swelling	25	100
Pain over swelling	8	32
Fever due to infection	2	8
Dysphagia	1	4

Table 5: Most common location of the cyst			
Site	No. of cases	Percentage	
Sublingual	1	4	
Suprahyoid	4	16	
Infrahyoid	14	56	
At the level of thyroid cartilage	6	24	

Table 6: Correlation of FNAC with H.P.E			
No. of cases	FNAC	H.P.E	Percentage
24	Thyroglossal cyst	Thyroglossal cyst	96
1	Thyroglossal cyst	Papillary carcinoma of the thyroid	4
FNAC: Fine needle aspiration cytology, H.P.E: Histopathological examination			

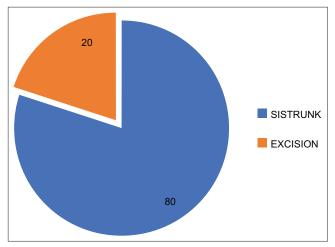

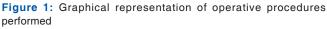

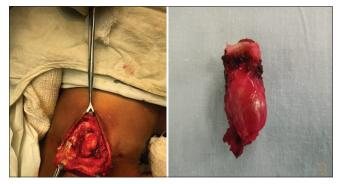

Figure 2: Sistrunk operation in a subhyoid thyroglossal cyst

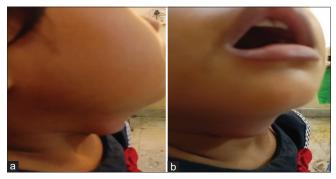

Figure 3: (a and b) Location of the thyroglossal cyst in a pediatric patient

infrahyoid region (Figure 3) in 56% of cases, as shown in Table 5. Suprahyoid region had 16% of cases, while 24% of cases, thyroglossal cyst was found at the level of thyroid cartilage.

However, one case was detected in sublingual region. Table 6 shows the correlation of fine -needle aspiration cytology (FNAC) with histopatholo gical examination (H.P.E). Thyroglossal cyst was proved by both FNAC and H.P.E in 96% of cases (Figure 4).

One case stunningly came out to be papillary carcinoma of the thyroid in Post-operative H.P.E.

DISCUSSION

Our study highlights that most of the thyroglossal cysts (24%) presented in the second decade of life, which is similar to the study done by Ali et al.,³ where the mean age of presentation was 24.1 years.

This congenital neck mass showed female preponderance with a ratio of 2:3, which is discordant with the study done by Brousseau et al.,⁵ there was no sex predilection.

Of various clinical features, midline swelling that moves with protrusion of the tongue was found in almost all cases, which is similar to the study done by Ewing et al.,⁶ where the most common presentation was painless midline mass.

Infrahyoid/Subhyoid region presented with 48% of cases, which is similar to the study of Taha et al.,⁴ with nearly (70.2%) of cases.

Post-operative H.P.E reports confirmed the diagnosis of 96% of thyroglossal cyst cases which were pre-diagnosed by fine needle aspiration cytology. Out of which one case turned out to be papillary carcinoma of the thyroid which is similar to the study done by Gómez-Álvarez et al.,⁸ where they conducted a case series analysis on a thyroglossal cyst in which two cases, one suprahyoid and other anterior midline mass, turned out to be malignant.

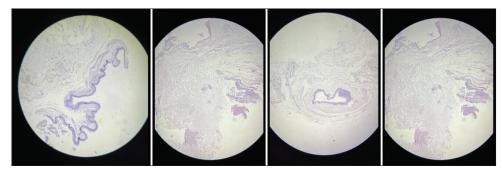

Figure 4: Histopathological images of thyroglossal cyst

In our study, pre-operative diagnosis was based on fine-needle aspiration cytology and ultrasonography of neck mass.^{9,10} Out of 25 cases, 80% underwent Sistrunk operation and 20% (those cases with sublingual and suprahyoid presentation) underwent simple excision after conservative management to subside the inflammation.¹¹

Limitations of the study

This study was carried out for a period of 5 years and a limited data could be gathered during that period due to a smaller number of cases. If the study could be done for a longer period, then we would have been able to give a better clear picture of the clinical spectrum of the disease.

CONCLUSION

TGDC remains one of the most common congenital neck masses, featuring with mobile midline neck swelling that moves with protrusion of the tongue. Appropriate diagnostic measures and complete removal of its duct by Sistrunk operation when its site of location is at, or below hyoid bone is of utmost importance. Simple excision of the cyst with transection of the duct can be done in cases of suprahyoid or sublingual thyroglossal cyst. In rare instances, malignancy was reported in one case which underwent excision. However, the incidence of malignancy in some suprahyoid cases of thyroglossal cysts remains controversial and needs further research studies.

ACKNOWLEDGMENT

We would like to acknowledge Professor and Head, Department of ENT Dr. Rupanjita Sangma and Professor and Head Department of Pathology Dr. Adity Sharma for their valuable help and contributions to the work.

REFERENCES

- Telian SA. Congenital anomalies of head and nack. In: Snow B, editor. Ballenger's Otorhinolaryngology. Head and Neck Surgery. 17th ed. Hamilton: Ontario; 2003. p. 831.
- Browning G and Weir J. Scott-Brown's Otorhinolaryngology and Head and Neck Surgery. In: Cyst and Sinus of Head and Neck. 8th ed. United States: CRC Press; 2008. p. 470-471.
- Ali AA, Al-Jandan B, Suresh CS and Subaei A. The relationship between the location of thyroglossal duct cysts and the epithelial lining. Head Neck Pathol. 2013;7(1):50-53. https://doi.org/10.1007/s12105-012-0396-x
- Taha A, Enodien B, Frey DM and Taha-Mehlitz S. Thyroglossal duct cyst, a case report and literature review. Diseases. 2022;10(7):7. https://doi.org/10.3390/diseases10010007
- Brousseau VJ, Solares CA, Xu M, Krakovitz P and Koltai PJ. Thyroglossal duct cysts: Presentation and management in children versus adults. Int J Pediatr Otorhinolaryngol. 2003;67(12):1285-1290.

https://doi.org/10.1016/j.ijporl.2003.07.006

 Ewing C, Kornblut A, Greeley C and Manz H. Presentations of thyroglossal duct cysts in adults. Eur Arch Oto-Rhino-Laryngol. 1999;256(3):136-138.

https://doi.org/10.1007/s004050050126

- Virbalas JM. Cummings Otorhinolaryngology and Head and Neck Surgery: Differential Diagnosis of Neck Mass. 7th ed. Netherlands: Elsevier; 2020. p. 1734.
- Gómez-Álvarez LR, Treviño-Lozano MA, De la O-Escamilla ME, Vergara-Miranda H, Anda LA, Falcón LÁ, et al. Papillary thyroid carcinoma from a thyroglossal cyst: Case series. J Surg Case Rep. 2022;2022(2):rjab613.

https://doi.org/10.1093/jscr/rjab613

 Kepertis C, Anastasiadis K, Lambropoulos V, Mouravas V and Spyridakis I. Diagnostic and surgical approach of thyroglossal duct cyst in children: Ten years data review. J Clin Diagn Res. 2015;9(12):PC13-PC15.

https://doi.org/10.7860/JCDR/2015/14190.6969

- Patigaroo SA, Dar NH, Jallu AS and Ahmad R. Thyroglossal duct cysts: A clinicosurgical experience. Indian J Otolaryngol Head Neck Surg. 2017;69(1):102-107. https://doi.org/10.1007/s12070-016-1029-6
- Solomon JR and Rangecroft L. Thyroglossal-duct lesions in childhood. J Pediatr Surg. 1984;19(5):555-561. https://doi.org/10.1016/s0022-3468(84)80103-7

Authors' Contributions:

(1) All author(s) have contributed. (2) The article is original with the author(s) and does not infringe any copyright or violate any other right of any third party. (3) The article has not been published (whole or in part) elsewhere in any form, except as provided herein. (4) All author(s) have reviewed the final version of the above manuscript and approved it for publication.

Work attributed to:

Assam Medical College and Hospital, Dibrugarh, Assam, India.

Orcid ID:

Shankhadhwaj Borah - ⁽⁵⁾ http://orcid.org/0000-0002-2845-7569 Mubeez Mustafa Badusha - ⁽⁵⁾ http://orcid.org/0009-0009-2307-1059 Mridusmita Gohain - ⁽⁵⁾ http://orcid.org/0009-0000-6913-5956 Rupanjita Sangma - ⁽⁵⁾ http://orcid.org/0009-0006-0156-6788 Debajit Sarma - ⁽⁵⁾ http://orcid.org/0009-0001-2462-2141 Adity Sharma - ⁽⁵⁾ http://orcid.org/0000-0002-4740-4251

Source of Support: Nil, Conflicts of Interest: None declared.