Severe anaphylaxis following administration of radiocontrast in patient undergoing coronary intervention

Bishal KC¹, Samir Gautam¹, Sachin Dhungel¹, Mazhar Khan¹, Binesh Shakya²

¹Department of Cardiology, Gautam Buddha Community Heart Hospital ²Department of Anesthesiology, Gautam Buddha Community Heart Hospital

Keywords: Radiocontrast, anapylaxis, coronary intervention



This work is licensed under a Creative Commons Attribution 4.0 Unported License.

Abstract

Radiocontrast material is among the common drugs causing allergic reaction. Mostly it is well tolerated. The symptoms range from mild with urticaria to fatal anaphylaxis, developing rapidly. Anaphylaxis is the most severe form of radiocontrast media (RCM) induced hypersensitivity reaction. With more use of diagnostic and therapeutic procedure, the use of the radiocontrast media is increasing. We report here two cases of severe anaphylactic reaction that occurred during the coronary intervention for myocardial infarction.

Introduction:

Recent advances in medicine have led to various diagnostic and therapeutic techniques and most of these requires frequent use of radiocontrast media. These agents in interventional cardiology can localize and characterize the coronary lesion helping in further management of the patient. The use of these agents though comes at a price of various side effects including the hypersensitivity. Mild reaction to contrast media is common with patient complaining of chills and urticaria however serve anaphylaxis with shock occurs in less than one percent¹.

The precise mechanism is still debatable with both immunological and non-immunological factors coming into play. It could be due to the release of the histamine from the mast cells or IgE mediated reaction. During the life-threatening situations, it becomes

*Corresponding Author:

Bishal KC Department of Cardiology, Gautam Buddha Community Heart Hospital Email: bishalk@gmail.com ORICID ID No: 0000-0002-9028-8209 impossible to identify the mechanism and also the subsequent management does not depend on the mechanism. The adverse reactions are not so uncommon as millions application of RCM occurs worldwide every year².

CASE 1:

A 76 years old male presented in emergency with compliant of central chest pain of 18 hours duration with radiation to left arm and jaw. He was hypertensive with no other risk factors. On examination his vitals were stable with crepitations on bibasal lung fields. His ECG in emergency revealed ST segment depression in the anterior leads suggestive of posterior wall MI.

His Investigations were: RBS: 104mg/dl Serum creatinine: 0.9mg/dl Troponin I: positive ECG: normal sinus rhythm with ST segment depression on V1-V5. Fig 1.

ECHO: hypokinetic inferior and inferolateral region, left ventricular ejection fraction 40-45%

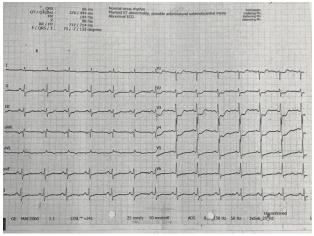

Fig 1: suggestive of posterior wall myocardial infarction

He immediately underwent coronary angiogram Fig which revealed total occlusion of mid left circumflex artery Fig 2. He was then planned for coronary angioplasty. Subsequently the procedure started with routine wiring of the lesion with BMW guidewire, predilatation was done and stenting was completed with DES. Fig 3.

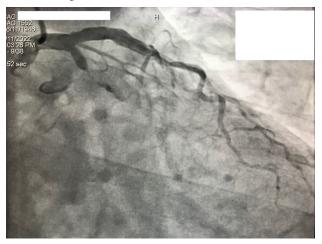

Fig 2: shows total occlusion of left circumflex artery

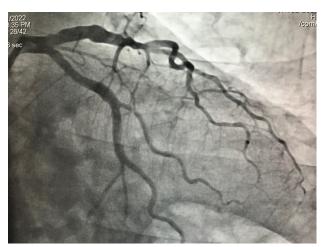

Fig 3: shows the circumflex lesion after stenting

To begin with he was in stable condition with good orientation. His vitals were: Blood Pressure: 100/70mmHg Heart rate: 80/minute Spo2: 95%

After few shots of contrast during coronary angiogram, he became restless and agitated. He persistently tried to get up with his speech becoming more incoherent and he refused to follow the command. After balloon dilatation of the coronary lesion, he was much violent and started resisting the procedure. His vitals were:

O2 saturation: 92% Pulse: 130/min BP: 80/60 mmHg

After that the stent was deployed quickly. Then he woke up violently. He was cyanosed and his SpO2 was 85%. He had this suffocating feeling and was to holding his neck trying hard to inspire with noisy breathing sounds.

On further examination of chest, breath sounds were barely audible. So provisional diagnosis of contrast media induced severe anaphylactic shock was made. He was given IM epinephrine and the patient was shifted to CCU. As his condition deteriorated, he was intubated with intravenous midazolam and succinylcholine and kept in mechanical ventilation. He developed ventricular tachycardia and immediate DC shock of 200joules was given twice, which reverted to sinus tachycardia. He was started on inotropic supports.

Next day his vitals stabilized and he was finally extubated.

Total time for development of symptoms: 40 minutes Type of contrast: iohexol Volume of contrast: 100ml

CASE 2:

A 57 years gentleman presented with complaints of central chest pain for four days in OPD. The pain was moderate to severe radiating to let arm and jaw and was associated with profuse sweating. He was chronic smoker and took occasional alcohol. On examination his vitals were stable and the systemic examination revealed normal findings.

His Investigations were: RBS: 109mg/dl Serum creatinine: 1.4mg/dl Troponin I: positive ECG: normal ECHO: normal

So, a diagnosis of NSTEMI was made and was admitted. Next day he underwent coronary angiogram, which revealed total occlusion of mid left circumflex artery. Subsequently angioplasty with stenting was planned.

Suddenly he became agitated and increasingly confused. He became cyanosed and his saturation dropped to 80%. He developed diffuse wheeze. The diagnosis of contrast media induced allergic reaction was made. The procedure was stopped and the patient was shifted to CCU. There he developed silent chest. Immediate artificial manual breathing was started and he was sedated. His condition gradually improved with the oxygen saturation gradually improved.

Total time for development of symptoms: 25 minutes Type of contrast: iohexol Volume of contrast: 60ml

DISCUSSION:

Chronologically reactions to RCM occurs as an immediate hypersensitivity (IHR) reaction occurring within 1 hour like in our cases or non-immediate hypersensitivity reactions (NIHR) occurring > 6 h, mostly 1–3 days and up to 10 days after RCM application³.

Clinical manifestations of IHR differ from NIHR with IHR symptoms mostly cutaneous to full blown anaphylaxis while NIHR mostly presents with exanthems, mostly maculopapular exanthems⁴.

Among the various allergic manifestations of RCM use, anaphylaxis is the most serious form and can be life threatening. World Allergy Organization (WAO) define anaphylaxis as "a severe, life-threatening generalized or systemic hypersensitivity reaction"⁵.

The classical mechanism of immune mediated HSN reaction is IgE mediated reaction but usually the IgE response occurs after the mechanism of sensitization which usually occurs after the prior exposure to the known allergen and during the second exposure there is hyper response causing anaphylaxis⁵.

In this RCM induced reaction the mast cell degranulation can also play significant role which does not requires sensitization with prior exposure so the previous exposure to contrast media is not necessary for this. Past studies have also supported that around 90% of cases the histamine release was the major cause for the anaphylaxis and the IgE mediated mechanism in minority of case 1.

The incidence of RCM induced allergic reaction varies and depends upon various factors such as type of contrast, timing of onset, use of premedication. The occurrence of mild IHR to new modern nonionic low osmolar RCM is around 0.5-2% and severe reaction occur in about 0.02–0.04%⁶.

Ionic monomeric contrast media are more likely to be associated with adverse reactions and nowadays has been withdrawn from the markets⁶.

The major risk factor for development of RCM induced allergic reaction both IHR and NIHR is the prior exposure to the radiocontrast. In one of the case control studies done showed that the IHR to RCM was less frequently observed after intraarterial administration that with other modes and they reason that it could be related to the delayed and diluted arrival of the media to the lungs⁷.

Clinical manifestation:

The clinical manifestations range from mild urticaria to fatal anaphylactic shock.

The fatal reaction is rare and the fatality is about 1 to 2 per 100,000 procedures

Anaphylaxis mostly presents as a cutaneous reaction with urticaria and mucosal lesion however can affect any organ system most notably the lungs are affected with bronchospasm occurring initially and can lead to silent chest if not addressed initially and quickly as both the patients developed. The further progression leads to the development of hypotension known as anaphylactic shock which has high mortality as one of our patients did develop. Various arrythmias are also common and our patient developed ventricular tachycardia (VT) which could also be because of prolonged hypoxia. The VT was reverted with DC shock twice.

Assessing the severity:

The severity of anaphylaxis can be classified according to the clinical presentation of the patients which are as follows⁸:

Mild

- Reaction is self–limited, does not progress, and rarely requires treatment
- Limited pruritus or urticaria, localized edema of the skin
- Limited itchy/scratchy throat
- Nasal congestion/rhinorrhea/sneezing, and/or conjunctivitis

Moderate

Reaction usually requires treatment and may progress to a severe reaction if untreated.

Severe

Reaction is life-threatening and can cause significant morbidity

Moderate and severe reaction:

- Widespread pruritus or urticaria, or diffuse skin erythema
- Facial edema (moderate without dyspnea, severe with dyspnea)
- Throat tightness or hoarseness (moderate without dyspnea, severe with dyspnea)
- Wheezing/bronchospasm/cough (moderate minor or no hypoxia, severe with hypoxia)
- Anaphylactic shock (hypotension plus tachycardia) in severe reactions

Management:

Management depends upon the clinical scenario of the patient and the severity of the patients

UNRESPONSIVE:

An unresponsive patient should be resuscitated according to the ACLS guidelines

MODERATE OR SEVERE reaction:

The steps in the management are as follows:

- 1. Stop the administration of contrast media
- 2. Call for help
- 3. Initiate oxygen
- 4. IV access if not in place already
- 5. Continuous log of all intervention and medication of the patients
- 6. Keep the patient flat
- 7. Commence CPR if required
- 8. Epinephrine administration
 - There is no absolute contraindication for the use of epinephrine in emergency situation
 - It can be given in patients with severe respiratory symptoms like hoarseness of voice, stridor or in case of anaphylactic shock
 - Intramuscular route is preferred over IV route as this is associated with fewer dosing errors and cardiovascular complication ^{9,10}.
 - Can be repeated 5-15 minutes depending upon the severity
 - In adults and adolescents >25kg, IM 0.3ml epinephrine drawn up at 1mg/ml is given with preferred site over the anterolateral thigh ^{11,12}.
- 9. Hypotension and tachycardia
 - Immediate administration of epinephrine
 - Administration of 1-2 liters of normal saline as fast as possible
- 10. Laryngospasm
- Immediate epinephrine
- 11. Bronchospasm
 - Immediate epinephrine
 - Inhaled beta 2 agonist such as albuterol via metered dose inhaler or nebulization by face mask

Conclusion:

This case report highlights the fact that we must be aware of all the adverse outcomes during any intervention involving the radiocontrast media including life threatening anaphylactic shock. This can happen all of a sudden in patient without any history of allergic reaction or any prior exposure to the offending agent. Appropriate idenfication and management will certainly improve outcome and can be lifesaving in emergency situation. We must be vigilant during the procedure requiring RCM and all possible emergency drugs must be kept ready for the emergent use. Those patients who had the reaction are at increased risk almost five-fold in next exposure so must be well documented and written in patient discharge. Unfortunately, techniques such as skin sensitivity test prior to the use of RCM has minimal role.

Conflict of interest:

The authors declare no conflicts of interest regarding the publication of this paper.

References:

- Sapra A, Bhandari P, Manek M, Gupta S, Sharma S. Fatal anaphylaxis to contrast a reality: a case report. Cureus. 2019 Nov 21;11(11). doi: 10.7759/cureus.6214
- Christiansen C. X-ray contrast media—an overview. Toxicology. 2005 Apr 15;209(2):185-7. doi.org/10.1016/j. tox.2004.12.020
- Schönmann C, Brockow K. Adverse reactions during procedures: Hypersensitivity to contrast agents and dyes. Annals of Allergy, Asthma & Immunology. 2020 Feb 1;124(2):156-64. doi.org/10.1016/j.anai.2019.11.022
- Brockow K, Christiansen C, Kanny G, Clément O, Barbaud A, Bircher A, Dewachter P, Guéant JL, Rodriguez Guéant RM, Mouton-Faivre C, Ring J. Management of hypersensitivity reactions to iodinated contrast media. doi. org/10.1111/all.13562
- Anaphylactic shock following nonionic contrast medium during caudal epidural injection. Lee SH, Park JW, Hwang BM. Korean J Pain. 2015;28:280–283. https://doi. org/10.3344/kjp.2015.28.4.280
- Katayama H, Yamaguchi K, Kozuka T, Takashima T, Seez P, Matsuura K. Adverse reactions to ionic and nonionic contrast media. A report from the Japanese Committee on the Safety of Contrast Media. Radiology. 1990 Jun;175(3):621-8. doi. org/10.1148/radiology.175.3.2343107
- Endrikat J, Michel A, Kölbach R, Lengsfeld P, Vogtländer K. Risk of hypersensitivity reactions to iopromide after intra-arterial versus intravenous administration: a nested case-control analysis of 133,331 patients. Investigative Radiology. 2020 Jan;55(1):38. doi.org/10.1097/ RLI.000000000000611
- Brown SG. Clinical features and severity grading of anaphylaxis. Journal of Allergy and Clinical Immunology. 2004 Aug 1;114(2):371-6. doi.org/10.1016/j. jaci.2004.04.029
- Kawano T, Scheuermeyer FX, Stenstrom R, Rowe BH, Grafstein E, Grunau B. Epinephrine use in older patients with anaphylaxis: clinical outcomes and cardiovascular complications. Resuscitation. 2017 Mar 1;112:53-8. doi. org/10.1016/j.resuscitation.2016.12.020
- Campbell RL, Bellolio MF, Knutson BD, Bellamkonda VR, Fedko MG, Nestler DM, Hess EP. Epinephrine in anaphylaxis: higher risk of cardiovascular complications and overdose after administration of intravenous bolus epinephrine compared with intramuscular epinephrine. The Journal of Allergy and Clinical Immunology: In Practice. 2015 Jan 1;3(1):76-80. doi.org/10.1016/j.jaip.2014.06.007
- 11. Simons FE, Ardusso LR, Bilo MB et al World allergy organization guidelines for the assessment and management of anaphylaxis. World Allergy Organ. J. 2011; 4: 13–37. doi. org/10.1097/WOX.0b013e318211496c
- Muraro A, Werfel T, Hoffmann-Sommergruber K, Roberts G, Beyer K, Bindslev-Jensen C, Cardona V, Dubois A, Dutoit G, Eigenmann P, Fernandez Rivas M. EAACI food allergy and anaphylaxis guidelines: diagnosis and management of food allergy. Allergy. 2014 Aug;69(8):1008-25. doi.org/10.1111/all.12429