

Journal of Chitwan Medical College 2020;10(32):59-62 Available online at: www.jcmc.cmc.edu.np

# **ORIGINAL RESEARCH ARTICLE**

# USE OF ULTRASONOGRAPHY IN REDUCTION OF ISOLATED ZYGOMATIC ARCH FRACTURE

Safal Dhungel<sup>1,\*</sup>, Ashutosh Kumar Singh<sup>1</sup>

<sup>1</sup>Department of oral and maxillofacial Surgery, College of medical sciences, Bharatpur, Nepal

Received: 19 May, 2020	ABSTRACT			
Accepted: 8 Jun, 2020	Background: Isolated zygomatic arch fractures, managed by closed methods, can be inadequate			
Published: 25 Jun, 2020	leading to facial asymmetry. Assessment of the reduction and ensuring correct alignment of frac-			
Key words: Intraoperative assessment; Ultrasonogra-	tured fragments in the operation table always avoids next surgery. This study aims to determine intraoperative, adequacy of reduction of by use of ultrasound in isolated zygomatic arch fracture.			
phy; Zygomatic arch; Zygomatic complex fractures.				
* <b>Correspondence to:</b> Safal Dhungel, Department of Oral and Maxillofacial Surgery, College of medical	<b>Methods:</b> During the closed reduction of isolated zygomatic arch linear probe of ultrasound was used to check the continuity of the echogenic line. The intraoperative ultrasound finding was compared with the gold standard CT scan.			
sciences, Bharatpur, Nepal. Email: safaldhungel@gmail.com	<b>Results:</b> Ultrasound has 100% sensitivity and 80 % specificity. It also has high precision and accuracy to determine the reduction of the fractured bone.			
DOI:https://doi.org/10.3126/jcmc.v10i2.29675	<b>Conclusions:</b> Ultrasound is a handy tool in the reduction of zygomatic arch fracture. It not only shows but also guides to adequate reduction.			
Citation				
Dhungel S, Singh AK. Use of ultrasonography in re- duction of isolated zygomatic arch fracture.Journal of Chitwan Medical College.2020;10(32):59-62.				

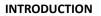

Zygomatic arch is formed by fusion of temporal process of zygomatic bone and zygomatic process of temporal bone. Fracture of the arch can occur in ZMC (zygomatic complex) fracture or in isolated form.<sup>1</sup> Isolated arch fracture is caused by lateral force directly over the arch and result in facial asymmetry due to decreased facial width or restricted mouth opening.<sup>2,3</sup> Apart from multiple fragments of arch, isolated fractures are not readily opened due to complex anatomy and threat to facial nerve.<sup>2</sup> Such fractures are treated by closed reduction either through extraoral (Gillies temporal)<sup>4</sup> or through intraoral (Keens) approach. Irrespective of approach, the achievement of reduction depends on sensation (tactile or auditory) of the operator. This method though used invariably is subjective and cannot be readily relied upon.

Peer Reviewed

Inadequate reduction, if occur, is only visible in post-operative X-rays one day later thus requiring re operation for correcting inadequate treatment. Various methods like Intraoperative radiographs,<sup>5</sup> C arm<sup>2</sup> devices are used to confirm the adequate reduction but these procedure has radiation hazards. Portable Ultrasound (USG) machine are easily available and can be used intraoperatively without any radiological hazard to operator and to patient. It is cheap and has high specificity to diagnose the facial bone fracture.

This study aimed to use of USG machine in determining adequate reduction intraoperatively as only few case series are published regarding its use.

## METHODS

A cross sectional study was performed in cases of zygomatic arch fracture in department of Oral and Maxillofacial surgery, College of Medical Sciences (CMS), Bharatpur, Ethical clearance from institutional review committee of CMS was taken. Purposive sampling of 30 cases with isolated zygomatic arch fracture requiring closed reduction as per the Ozyazgan classification<sup>6</sup> type I-B-V type (Figure 1) were included in the study from January to April 2020. Zygomatic arch with multiple fragments (Type I-B-D) and fractures associated with ZMC fracture type II were excluded.

The sample size was calculated by

 $n = z^2 x pq/e^2$ 

Prevalence p=91.66 from previous study<sup>7</sup> p= 91.66 q=8.34 = 1.96 <sup>2</sup> x 91.66 x 8.34 /10<sup>2</sup> =29.37

Correcting the sample size n= 30

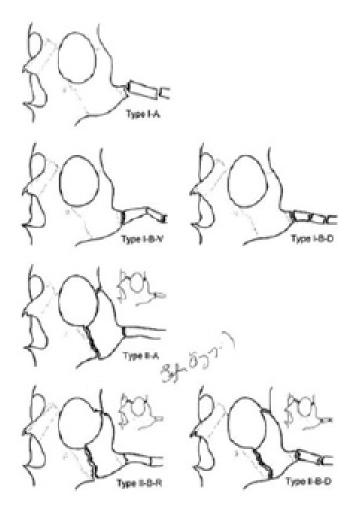

Figure 1: Schematic classification of zygomatic arch fractures<sup>6</sup>

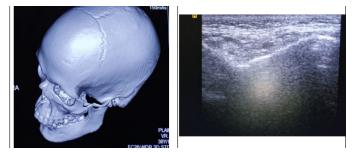

Figure 2: CT scan and intraoperative USG finding of isolated zygomatic arch fracture

Ultrasonography, with USG machine (Mysona U6 Samsung made in Japan), of the zygomatic arch was done at frequency of 10Hz. Ultrasound jelly was placed in a folded sterile surgical gloves. Linear transducer probe (LN 5-12) was kept and secured in the sterile folded glove. The entire unit (probe with covering glove) was dipped in betadine solution. Probe was placed over the malar prominence and ran along the arch visualizing the

echogenic shadow. Discontinuity in the echogenic shadow was used to determine the location of the fracture (Figure 2). Buccal vestibular incision was given and mucoperiosteal flap was raised. A flat handle of bayonet forceps was inserted below the depressed zygomatic arch.8 The depressed arch was elevated (reduced) by pulling the other handle of the forceps. Reduction was checked by conventional tactile sensation first, followed by running the probe and visualizing the continuity of the periosteal echogenicity. One or more attempts were made to mobilize the fracture fragments based on the tactile sensation and continuity of echogenic line up to the operator's satisfaction. Record of echogenicity was maintained in patient's proforma and the incision was closed. Postoperative radiograph (axial section of the CT scan) was taken next day (Figure 3). The mirror image of unfractured side was checked and recorded in the same proforma. All records were entered in MS excel and then transferred to SPSS version 20 for statistical calculation.

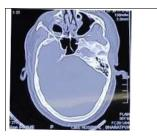

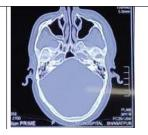

Figure 3: Pre and post CT scan of the isolated zygomatic arch fracture

## RESULTS

e=10%

In this study out of 30 patients, 24 (80.00%) were male. Age of patient ranged from 22 years to 50 years with mean of  $33.73 \pm 9.08$  years. Left side zygomatic arch fracture was 17 (56.70%) (Table 1).

## Table 1: Demographic distribution of the patient

	Ger	nder	Side	
	Male	Female	Left	Right
Number (%)	24 (80)	6 (20)	17 (56.7)	13 (43.3)

Out of 30 patients, intraoperative USG showed continuity in echogenicity in 26 cases while 4 cases had discontinuation in USG. Out of 26 cases with echogenic continuity 25 cases showed mirror image to the contralateral unfractured side while 1 with echogenic line and 4 without continuity were not having the symmetry (Table 2).

## Table 2: Distribution of USG and CT scan

		CT (adequate reduction)		Total	
		Yes	No		
USG (continuity of	Yes	25	1	26	
echogenic line)	No	0	4	4	
Total		25	5	30	

The sensitivity and specificity of the USG in diagnosis the adequacy of the reduction of zygomatic arch fracture was 100% and 80% respectively. Precision and accuracy of the use of USG in determining the reduction was calculated as follows.

Sensitivity=
$$\frac{true \ positive}{true \ positive+False \ negative} \times 100\%$$
$$= \frac{25}{25+0} \times 100\% = 100\%$$
Specificity=
$$\frac{true \ negative}{true \ negative+false \ positive} \times 100\%$$
$$= \frac{4}{4+1} \times 100\% = 80\%$$

$$\frac{true \ positive}{true \ positive + false positive} \ x \ 100\%$$

$$=\frac{25}{25+1} \times 100\% = 96.15\%$$

 $Accuracy = \frac{true \ positive + true \ negative}{true \ positive + false \ positive + true \ negative + false \ negative} x \ 100\%$ 

$$=\frac{25+4}{25+1+4+0}x100=96.67\%$$

## DISCUSSION

Fracture of facial bone is more in male population and in third decade of age group which is similar to other studies .<sup>9</sup> This may be because male are more involved in outdoor activities and they are more prone for alcohol abuse, drink and drive and interpersonal violence.

Among facial trauma fracture of Zygomaticomaxillary complex (ZMC) is very common.<sup>9,10</sup> wide face, and prominence of malar bone in Asian population may be attributed reasons. When blow/impact is from lateral direction, fracture of zygomatic arch can occur.<sup>3</sup> Fracture of zygomatic arch is best shown by CT scan. Ultrasound fails to delineate bony lesion as it creates echogenic shadow due to reflection of sound from bony surface. Discontinuity of the echogenic shadow, due to displacement of the bony fragments, typically aids in diagnosing fracture in midface.<sup>11</sup> Few studies comparing USG with the gold standard CT scan for determining fractures showed the USG possess good sensitivity and specificity in diagnosis of facial fracture.<sup>12-14</sup>

Isolated zygomatic arch fracture ,when occurs, may present with limited mouth opening due to impingement of coronoid

### **REFERENCES:**

- Johner J-P, Wiedemeier D, Hingsammer L, Gander T, Blumer M, Wagner MEH. Improved Results in Closed Reduction of Zygomatic Arch Fractures by the Use of Intraoperative Cone-Beam Computed Tomography Imaging. J Oral Maxillofac Surg. 2020;78(3):414-22. [LINK]
- 2. Wilde F, Lorenz K, Ebner AK, Krauss O, Mascha F, Schramm A. Intraoper-

process by the fractured arch.<sup>15</sup> It also causes facial asymmetry for which treatment by reduction of the fractured bone is wanted.<sup>7,16</sup> The zygomatic arch rests below the facial nerve threatening for open reduction. To overcome the threat complex hemicoronal approach is required which may not be a good option for isolated depressed isolated zygomatic arch.<sup>17</sup> Hence closed reduction is preferred over open reduction. Of different closed methods described, Gillies temporal approach and Keens intraoral approaches are most popular and variably used.<sup>4,18</sup>

Irrespective of the approaches to reduce the bone both these closed method, readily depends on tactile sensation and auditory click heard by the operator.<sup>19</sup> These methods are subjective and no adequacy of reduction can be determined intraoperatively. Post-operative radiographs taken within 24 hours have shown inadequate reduction.<sup>7</sup> In such scenario either re-surgery or leaving in compromised state will be only options. USG,<sup>20</sup> Navigation,<sup>21</sup> C-arm CBCT,<sup>22,23</sup> C-arm fluoroscopy <sup>24,25</sup> have been described to intraoperatively determine the adequacy of reduction.

Akizuki demonstrated 3 cases where zygomatic arch was reduced under USG guidance.<sup>20</sup> Ultrasonography is noninvasive, risk free, quick and easy modality.<sup>11,19</sup> The study conducted by Gulicher.<sup>7</sup> using USG intraoperatively helped the operator to accurately determine the reduction (24 out of 25) which is in accordance to our study. Using USG as a real time modality it guided in mobilizing fracture fragments intraoperatively when manual reduction was insufficient as in the previous studies similar to what we observed.<sup>7,15,26</sup> Use of USG also aids the novice maxillofacial surgeon to mark the location of the elevator during closed reduction.

This study considered only the isolated zygomatic arch fracture, and small sample size was taken into consideration. Final outcome of the adequacy was based on the observation of the operator without fixed measuring unit or land marks.

#### CONCLUSION

USG can practically be considered as a third eye to reduce the zygomatic arch fracture. It can also be a good adjuvant to determine the adequate reduction in more complex ZMC fractures. More extensive study with larger sample size and for complex

ZMC fractures using USG is recommended.

### **CONFLICT OF INTEREST:** None

### FINANCIAL DISCLOSURE: None

ative imaging with a 3D C-arm system after zygomatico-orbital complex fracture reduction. J Oral Maxillofac Surg. 2013;71(5):894-910. [LINK]

 Hindin DI, Muetterties CE, Mehta C, Boukovalas S, Lee JC, Bradley JP. Treatment of Isolated Zygomatic Arch Fracture: Improved Outcomes with External Splinting. Plastic and reconstructive surgery. 2017;139(5):1162e-71e. [LINK]

Gillies HD, Kilner TP, Stone D. Fractures of the Malar-zygomatic com-

pound: With a description of a new X-ray position. BJS (British Journal of Surgery). 1927;14(56):651-6. [LINK]

- Higgins A, Hurrell M, Harris R, Findlay G, David M, Batstone M. A study protocol for a randomised controlled trial evaluating the effects of intraoperative computed tomography on the outcomes of zygomatic fractures. Trials. 2019;20(1):514. [LINK]
- Özyazgan İ, Günay GK, Eskitaşçıoğlu T, Özköse M, Çoruh A. A New Proposal of Classification of Zygomatic Arch Fractures. J Oral Maxillofac Surg. 2007;65(3):462-9. [LINK]
- Gulicher D, Krimmel M, Reinert S. The role of intraoperative ultrasonography in zygomatic complex fracture repair. International journal of oral and maxillofacial surgery. 2006;35(3):224-30. [LINK]
- Krishnan B, El Sheikh MH. Dental forceps reduction of depressed zygomatic arch fractures. The Journal of craniofacial surgery. 2008;19(3):782-4. [LINK]
- Safal D, Ashutosh Kumar S. Prevalence of Operated Facial Injury in the Department of Oral and Maxillofacial Surgery of a Tertiary Hospital. Journal of Nepal Medical Association. 2020;58(221). [LINK]
- Ellis E, 3rd, Kittidumkerng W. Analysis of treatment for isolated zygomaticomaxillary complex fractures. Journal of oral and maxillofacial surgery : official journal of the American Association of Oral and Maxillofacial Surgeons. 1996;54(4):386-400; [LINK]
- Friedrich RE, Heiland M, Bartel-Friedrich S. Potentials of ultrasound in the diagnosis of midfacial fractures. Clinical oral investigations. 2003;7(4):226-9. [LINK]
- Nezafati S, Javadrashid R, Rad S, Akrami S. Comparison of ultrasonography with submentovertex films and computed tomography scan in the diagnosis of zygomatic arch fractures. Dentomaxillofac Radiol. 2010;39(1):11-6. [DOI]
- McCann PJ, Brocklebank LM, Ayoub AF. Assessment of zygomatico-orbital complex fractures using ultrasonography. British Journal of Oral and Maxillofacial Surgery. 2000;38(5):525-9. [LINK]
- Singh K, Jayachandran S. A comparative study on the diagnostic utility of ultrasonography with conventional radiography and computed tomography scan in detection of zygomatic arch and mandibular fractures. Contemporary Clinical Dentistry. 2014;5(2):166-9. [LINK]
- 15. Kiwanuka E, Smith SE, Frates MC, Caterson EJ. Use of high-frequency ul-

trasound guidance for intraoperative zygomatic arch fracture reduction. The Journal of craniofacial surgery. 2013;24(6):2036-8. [LINK]

- Lee El, Mohan K, Koshy JC, Hollier LH, Jr. Optimizing the surgical management of zygomaticomaxillary complex fractures. Seminars in plastic surgery. 2010;24(4):389-97. [LINK]
- Kharkar VR, Rudagi BM, Kini Y. Modification of the hemicoronal approach to treat fractures of the zygomatic complex. Journal of Maxillofacial & Oral Surgery. 2010;9(3):270-2. [LINK]
- Carvalho A, Pereira C, Queiroz T, Filho O. Intraoral Approach to Zygomatic Fracture: Modified Technique for Infraorbital Rim Fixation. The Journal of craniofacial surgery. 2012;23:537-8. [LINK]
- Adeyemo WL, Akadiri OA. A systematic review of the diagnostic role of ultrasonography in maxillofacial fractures. International journal of oral and maxillofacial surgery. 2011;40(7):655-61. [LINK]
- Akizuki H, Yoshida H, Michi K. Ultrasonographic evaluation during reduction of zygomatic arch fractures. J Craniomaxillofac Surg. 1990;18(6):263-6. [LINK]
- Zhang X, Ye L, Li H, Wang Y, Dilxat D, Liu W, et al. Surgical navigation improves reductions accuracy of unilateral complicated zygomaticomaxillary complex fractures: a randomized controlled trial. Scientific Reports. 2018;8(1):6890. [LINK]
- Wilde F, Lorenz K, Ebner A-K, Krauss O, Mascha F, Schramm A. Intraoperative Imaging With a 3D C-Arm System After Zygomatico-Orbital Complex Fracture Reduction. J Oral Maxillofac Surg. 2013;71(5):894-910. [LINK]
- Heiland M, Schulze D, Blake F, Schmelzle R. Intraoperative imaging of zygomaticomaxillary complex fractures using a 3D C-arm system. International Journal of Oral and Maxillofacial Surgery. 2005;34(4):369-75.
  [LINK]
- Imai T, Michizawa M, Fujita G, Shimizu H, Ota Y, Kitamura T, et al. C-arm-guided reduction of zygomatic fractures revisited. The Journal of trauma. 2011;71(5):1371-5. [LINK]
- Badjate SJ, Cariappa KM. C-Arm for accurate reduction of zygomatic arch fracture--a case report. British dental journal. 2005;199(5):275-7. [LINK]
- Soejima K, Sakurai H, Nozaki M, Kitazawa Y, Takeuchi M, Yamaki T, et al. Semi-closed reduction of tripod fractures of zygoma under intraoperative assessment using ultrasonography. Journal of Plastic, Reconstructive & Aesthetic Surgery. 2009;62(4):499-505. [LINK]