Skeletal, Dental and Soft Tissue Effects of Twin Block Appliance in Different Facial Divergence Cases

Kanistika Jha,¹ Manoj Adhikari,² Pratikshya Panthee¹

¹Department of Orthodontics, College of Medical Sciences, Bharatpur, Chitwan, Nepal, ²Department of Orthodontics, Oral and Maxillofacial Surgery, Nepalese Army Institute of Health Sciences, Kathmandu, Nepal.

ABSTRACT

Introduction

Class II malocclusions refer to a discrepancy in the sagittal plane associated with either backward or upward rotation of the jaw. A backwardly positioned mandible is usually managed using a Twin block appliance which contains a bite plane to direct the occlusal forces in a more favorable direction. Our aim was to evaluate skeletal, dental, and soft tissue changes using twin-block appliance therapy in different facial divergence patients.

Methods

A cephalometric study was conducted among two groups with 15 patients in each group. Group 1 have a Frankfort Mandibular plane Angle (FMA) of 18-25 degree while Group 2 have an FMA of 28 to 33 degree with Class II Division I malocclusion. All of them were treated with twin block appliances with modifications done according to FMA. Cephalometric analysis was done using Dolphin software (Dolphin Imaging 11.95) to evaluate skeletal, dental, and soft tissue changes after twin block therapy.

Results

Analysis of variance and paired t-test were used to evaluate pre and post-treatment changes in cephalograms. The position of the mandible, maxillomandibular relation, and mandibular length was changed by 3.99 degrees, 5.23 degrees, and 4.04mm respectively in horizontal growers, while by 2.9 degrees, 1.74 degrees, and 1.07mm respectively in vertical growers. An increment in FMA by 4.59 degrees in horizontal growers with good vertical control and a little increment in FMA by 1.07 degrees in vertical growers were seen.

Conclusions

The twin block appliance is effective in skeletal, dental, and soft tissue correction in patients with different facial divergences.

Keywords: cephalometry; class-II; digitization; facial divergence; modified twin block.

Correspondence: Dr. Manoj Adhikari, Oral and Maxillofacial Surgeon, Nepalese Army Institute of Health Sciences, Kathmandu, Nepal. Email: manojadhikari@naihs.edu.np, Phone: +977- 9852056878.

INTRODUCTION

Class II malocclusion is commonly observed by orthodontists in daily practice. The anteroposterior mandibular discrepancy may be associated with vertical dysplasia.¹ Mandible can either grow more in a vertical or horizontal direction.² In addition to variations in facial structure, individuals classified as horizontal and vertical growers exhibit differences in several aspects related to their mandibular muscles' attachment in relation to the occlusal plane, the gonial angle, bite force, and various occlusal characteristics. According to Pepicelli, superficial masseter muscles have more anterior attachment with small cross-section areas leading to a weak and flaccid muscle pattern with reduced bite force associated with long faces compared to brachycephalic faces.³ The anteroposterior mandibular deficiency and vertical dysplasia can be addressed at growing ages with myofunctional appliances. The primary objective of the myofunctional appliance is to train the muscles to assist in adequate dentofacial development by eliminating abnormal musculature functions.⁴ Anderson V activator,⁵ high posterior bite blocks,6 and magnetic appliances7 had shown promising results in directing the growth of vertical dysplasia. Twin-block appliances are simple bite blocks that are worn full-time; they achieve functional correction of malocclusion by transmitting favorable occlusal forces to occlusal inclined planes covering the posterior teeth.8 Clark has also described a modified version of the twin block myofunctional appliance for high-angle cases.9 Therefore, the primary aim of this study is to evaluate the cephalometric changes with a twin block appliance in growing Class II patients with different facial divergences.

METHODS

It was a prospective observational comparative study. The study was conducted at the Department of Orthodontics and Dentofacial

474 JCMS | Vol-19 | No 4 | Oct-Dec 2023

Orthopedics, College of Medical Sciences, Bharatpur, Chitwan, Nepal. The duration of the study was 9 months. The time period of the study extends from January 1st, 2022 to June 30th, 2023. Ethical approval was obtained from the College of Medical Sciences-Teaching Hospital, Institutional Review Committee (COMSTH-IRC), (Ref. No. COMSTH-IRC/2021-153). All the patients were below 18 years of age so parents'consent was taken. Class II Division I malocclusion within the age group of 9 to 15 years, ANB angle of \geq 5 degrees, Frankfort Mandibular Plane angle(FMA) between 18 to 25 degrees (group 1), and 28 to 35 degrees (group 2), Cervical Vertebral Maturation stage (CVMI) three and four were included in this study while patient's having signs and symptoms of neuromuscular or temporomandibular disorders and have history of previous or current orthodontic treatment were excluded from this study. The sample size was calculated using the formula; n = 2SD² ($Z_{\alpha}+Z_{\beta}$)/d², where, Z_{α} = 1.96 at a 95% confidence level, $Z_{\beta} = 0.84$ at 80% power, SD (Standard deviation) = 3.20 which is the value of the muscle activity in the postural position of the mandible with the Twin block appliance.¹⁰ Mean difference = 3.78 which is a difference in the mean value of muscle activity at 0 months and one month in anterior temporalis. Therefore, $n = 2 \times 3.20 \times 3.20 \times 7.84 = 3.78 \times 3.78 = 11.24$. Hence, the sample size was calculated as 12 after rounding off. The dropout rate of 25% may be expected. So, the desired sample size was 12+3 = 15. Fifteen growing patients were recruited for the study in each group. Pretreatment diagnostic records were taken and analyzed. A treatment plan was established with a twin-block myofunctional appliance. The bite registration was taken 2-3 mm beyond the freeway space, with an average of 7 mm in the premolar region, and at a 3-4 mm interincisal opening in group 1 while 5mm in the premolar region and 2-3mm interincisal opening in group 2. As per Clark's protocol for vertical growers, a twin block was made with an increased posterior bite block using heat-cured acrylic materials. The inclined plane angle was kept less upright compared and intact till the last erupted molars and disto-ccluso trimming of the upper plate was avoided in follow-ups. While in horizontal growers the inclined plane was 70 degrees and trimming of the upper plate was done to facilitate the eruption of lower molars. A mid-palatal expansion screw was placed for expansion in the upper arch. A long labial bow made up of stainless steel 0.7 inches was used in the upper arch. A delta clasp on the upper first molars and lower first premolars was used for retention. To prevent the lower incisor proclination incisal capping was done. According to Clark's protocol,11 for any discomfort, all patients were followed up after 24 hours and

then every four weeks interval. Questionnaires were utilized to record information pertaining to the duration of appliance wear, any challenges or difficulties encountered while using the appliance, as well as any instances of discomfort or pain in the mastication muscles and the temporomandibular joint (TMJ) area. After 10 days, the expansion schedule consisted of one turn twice a week. The duration of the appearance of pterygoid response was recorded for both groups. The high-angle cases showed delayed response to twin block appliances compared to horizontal growers. The treatment with the twin block was divided into different stages. Most subjects completed their active phase during the 6-8 months study period. The Class I molar relation was achieved. With the twin

Table 1. Cephalometric variable changes of both the groups before(T1) and after(T2) Twin block therapy.						
Variables	Horizontal growers(N-15)		Vertical growers(N-15)			
	TI	T2	TI	T2		
	Mean±SD	Mean±SD	Mean±SD	Mean±SD		
SNA (degree)	81.4±3.12	80.16±2.63	81.33±1.13	81.26±1.14		
SNB (degree)	73 .82±2.92	77.81±0.77	74.00±1.46	76.9±0.77		
ANB (degree)	7.67±1.56	2.35±0.83	7.07±1.98	5.33±1.23		
N perpendicular to point A (mm)	1.67±0.81	1±0.31	1.32±0.81	1.6±0.63		
N perpendicular to pogonion (mm)	8.42±2.33	3.28±2.76	7.07±1.03	5.47±0.91		
Mandibular length (mm)	105.76±3.34	109.8±4.47	107.32±2.26	107.98±3.56		
Overjet (mm)	9.78±1.91	2.65±1.2	7.6±1.36	3.6±0.91		
Overbite(mm)	6.4±1.81	2.21±1.21	4.1±0.92	2.47±0.83		
FMA (degree)	18.73±1.48	23.32±1.43	30.73±1.48	31.8±1.37		
SN-Go-Gn (degree)	126.31±2.02	127.31±1.2	132.27±2.43	132.6±2.29		
Y-axis (degree)	60.32±1.45	61.26±1.32	56.66±1.75	56.86±1.95		
Total anterior facial height (mm)	104.73±2.86	110.13±2.25	110.73±3.86	112.13±2.52		
Lower anterior facial height (mm)	58.62±4.9	64.19±4.68	65.27±1.53	67.4±1.68		
Jaraback ratio	55.97±1.71	58.18±1.6	58.94±1.71	59.82±1.61		
Upper incisor to SN (degree)	115.27±6.9	106.22±4.39	114.53±4.3	109.32±3.9		
Lower incisor angle (degree)	98.53±1.62	100.61±1.21	100.13±2.23	101.8±1.37		
Angle of convexity (degree)	9.43±1.5	4.13±1.63	6.87±1.5	4.13±1.24		
Nasolabial angle (degree)	99.87±2.56	103.67±2.19	97.17±3.76	100.43±2.49		
Upper lip to E line (mm)	3.41±0.8587	1.43±0.23	1.65±1.28	1.83±0.31		
Lower lip to E line (mm)	4.42±1.81	1.42±0.45	2.92±1.34	1.27±0.92		

block, the sagittal correction was maintained. The appliances were examined for loose fit and discomfort during follow-up visits. The vertical height of blocks was maintained to prevent the supra eruption of molars. All the patients were comfortable with the appliance. At the intervals of 0 months, 6 months, and 9 months, lateral skull radiographs were captured for all patients in both study groups. These radiographs were taken with the Frankfort horizontal plane aligned readings twice.

RESULTS

Cephalograms were obtained for both groups and evaluated for skeletal, dental, and soft tissue changes. The cephalometric variable changes before and after twin block appliance therapy in horizontal and vertical growers are shown in (Table 1).

The difference in cephalometric variable of both

Table 2. Difference in cephalometric variable (T2-T1) of both the groups before and after twin block therapy.						
Variables	Horizontal growers (T2-T1)		Vertical growers (T2-T1)			
	Mean difference	p-value	Mean difference	p-value		
SNA (degree)	1.24	0.12	0.07	0.32		
SNB (degree)	3.99	<0.01	2.9	0.02		
ANB (degree)	5.32	<0.01	1.74	0.02		
N perpendicular to point A (mm)	0.67	0.67	0.28	0.67		
N perpendicular to pogonion (mm)	5.14	<0.01	1.6	0.03		
Mandibular length (mm)	4.04	<0.01	1.07	0.1		
Overjet (mm)	7.13	<0.01	4	<0.01		
Overbite(mm)	4.19	0.03	1.63	0.01		
FMA (degree)	4.59	0.67	1.07	0.67		
SN-Go-Gn (degree)	1	0.67	0.33	0.67		
Y-axis (degree)	0.94	0.32	0.2	0.32		
Total anterior facial height (mm)	5.4	0.09	1.4	0.09		
Lower anterior facial height (mm)	5.57	0.23	2.13	0.43		
Jaraback ratio	2.21	0.15	0.88	0.13		
Upper incisor to SN (degree)	9.05	<0.01	5.21	0.02		
Lower incisor angle (degree)	2.08	0.12	1.67	0.08		
Angle of convexity (degree)	5.3	<0.01	2.74	0.01		
Nasolabial angle (degree)	3.8	0. 04	3.26	<0.01		

parallel to the floor, and with the patient's teeth in occlusion. Using Dolphin software (Dolphin Imaging 11.95), lateral cephalograms were traced and analyzed for skeletal, dental, and soft tissue changes after twin block therapy. The same investigator evaluated the cephalometric

the groups before and after twin block therapy is shown in Table 2.

Pre-treatment lateral cephalogram of horizontal grower is shown in Figure 1.

The post-treatment lateral cephalogram of

horizontal groweris shown in Figure 2.

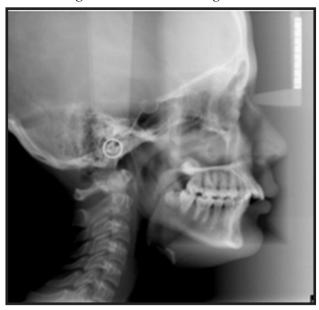

Figure 1. Pre treatment lateral cephalogram of patient with horizontal growth pattern.

The superimposition of pre and post-treatment lateral cephalogram of horizontal grower is shown in (Figure 3).

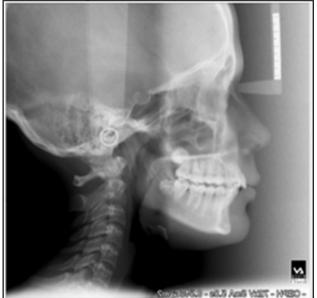

Figure 2. Post treatment lateral cephalogram of patient with horizontal growth pattern.

The post-treatment lateral cephalogram ofvertical grower is shown in (Figure 5).

The superimposition of pre and post-treatment lateral cephalogram of vertical grower is shown

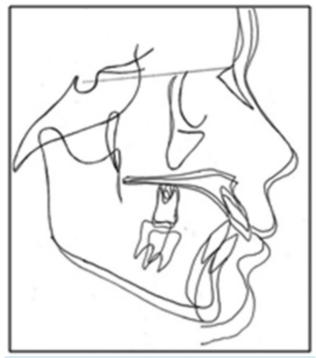

Figure 3. The superimposition of pre and post lateral cephalogram of patient with horizontal growth pattern.

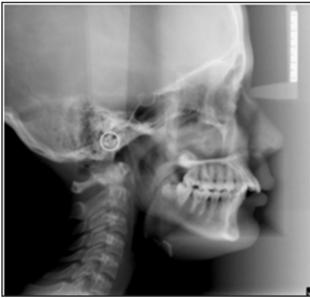

in (Figure 6).

Figure 4. Pre-treatment cephalogram of patient with vertical growth pattern.

The sagittal skeletal changes detected as a result of Twin-block treatment in horizontal and vertical growers, Mean mandibular length increment was 4.04mm in horizontal growers, which was significant(P<0.01), compared to 1.07 in verti-

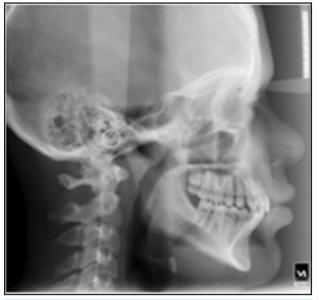

Figure 5. Post-treatment cephalogram of patient with vertical growth pattern.

cal growers, which was not significant(P=0.10). Significant anterior movement of the mandibular base (N perpendicular to pog) was observed in

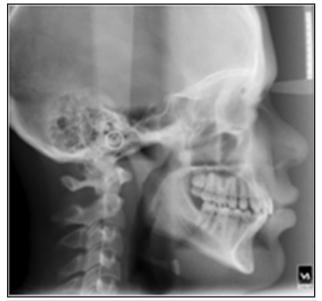

Figure 6. The superimposition of pre- and postlateral cephalogram of a patient with a vertical growth pattern.

both study groups. Horizontal growers exhibited a notable advancement of 5.14 mm (p < 0.01), whereas vertical growers demonstrated a comparatively smaller forward movement of 1.6 mm (p = 0.03). SNB angles increased significantly in (P<0.01) in horizontal growers compared to 2.9 degrees (p=0.02) in vertical growers. The maxilla-mandibular relation was improved as indicated by a significant reduction of ANB angle in both the groups, it reduced by 5.32degrees (P<0.01) in group 1 while 1.74degrees (P=0.02) in group 2. Maxillary skeletal base (N perp to point A) and SNA shows nonsignificant changes in both the groups, Maxillary skeletal base in horizontal growers changes by 0.67 mm (P=0.67) and SNA by 1.24 degree (P=0.12) compared to 0.28 mm (P=0.67) and 0.07 degree (P=0.32) in vertical growers. There were no significant changes in both groups in the vertical plane. In the horizontal grower, there isan increment in total anterior facial height, lower anterior facial height, and FMA by 5.4mm (P=0.09), 5.57 mm P=0.23), and 4.59 degrees (P=0.67) respectively. Vertical growers showed mild changes in vertical planes with total anterior facial height change by 1.4 mm (P=0.09), lower anterior facial height by 2.13mm (P=0.43), and FMA by 1.07 degrees (P=0.67). There was a significant decrease in upper incisor inclination in both groups, in group 1 it decreased by 9.05 degrees (P<0.01), and in group 2 it decreased by 5.21 degrees (P=0.02). However, there was a nonsignificant increase in lower incisor inclination in both groups, in group 1 it increased by 2.08 degrees (P=0.12), and in group 2 it increased by 1.67degrees (P=0.08). A substantial reduction in lower lip protrusion (Lower lip to E line) was observed in both study groups. Specifically, in group 1, there was a decrease of 3 mm (p = 0.02), and in group 2, a reduction of 1.65 mm (p = 0.04) was noted. Conversely, no statistically significant alterations were found in upper lip protrusion. In group 1, upper lip protrusion decreased by 1.98 mm (p = 0.43), while in group 2, it exhibited a minimal increase of 0.18 mm (p = 0.56). The nasolabial angle was significantly increased in both groups. It was increased by 3.8 degrees (P=0.04) in horizontal growers and 3.26 degrees (P<0.01)

both the groups, it was increased by 3.99 degrees

in vertical growers after functional correction.

DISCUSSION

The study was conducted to evaluate the skeletal, dental, and soft tissue changes with twinblock appliances in different facial divergence cases. Growing children in the cervical vertebra maturation index (CVMI) stages 3 and 4, of ages from 9-15 years were enrolled. According to Baccetti and McNamara, CVMI stages 3 and 4 represent the optimal treatment timing in dentofacial orthopedics. In cases of Class II Division 2 malocclusion, the presence of protruding anterior teeth increases the likelihood of trauma, underscoring the importance of early intervention and correction..¹² Twin block appliances are designed for continuous wear throughout a 24-hour period, offering both comfort and patient- friendliness.¹³ The pre-treatment and posttreatment lateral cephalograms were digitized, and cephalometric parameters were determined with Dolphin software and rechecked twice manually. A significant increase in SNB angle and mandibular length are the primary cephalometric parameters for correction of Class II in both groups. The increment in mandibular length was greater in horizontal growers compared to long- face cases. This study is similar to a previous study by Mills and McCulloch14 who reported a 6.5 mm increase in effective mandibular length. Toth and McNamara¹⁵ reported a 3.0 mm increase in mandibular growth. There was a mild change in the SNA angle, indicating little restricting effects on forward maxillary skeletal growth i.e. "Headgear effect". The effect was not significant in horizontal growers. This was in accordance with the study conducted by Lund and Sandler.^{16,17} Due to the remodeling of the bone of the anterior maxilla during the retraction of upper anterior teeth there were minor changes in A point after twin block therapy.¹⁸ The maxilla-mandibular relationship (ANB angle) reduction was seen in both groups with more reduction in horizontal growers. This reduction was primarily due to a change in the SNB angle. These findings were in agreement with the study by Clark.^{9,11} and Illing et al.¹⁹ The twin block appliance was effective in treating the Class II skeletal discrepancy with a change in position of the mandible during the pubertal growth spurt.²⁰ Due to a combination of skeletal and dentoalveolar changes with predominant skeletal changes, overjet, and the molar relation was corrected.¹⁸ This study revealed a greater prevalence of skeletal changes as opposed to dental changes. This observation can be attributed to the fact that the treatment was administered during the peak growth spurt phase. The dentoalveolar correction was achieved due to lower incisor proclinationand upper anterior retroclination. IMPA was increased in both groups despite acrylic capping of the lower incisors. Maxillary incisor inclination was corrected with upper lip musculature force during functional treatment²¹ and also due to maxillary labial bow effects.^{14,16} The high-bite twin block appliance showed adequate vertical control with no change in any vertical facial relationships, Frankfort mandibular plane angle (FMA), and Jarabak ratio. Posterior bite blocks were kept intact without trimming.²² Vertical control was due to the acrylic block in the posterior region, which causes disocclusion of the teeth, separating the dental intercuspation, and favoring the mandibular growth, thus improving the Class II relationship.²³ Hence, the vertical dentoalveolar development can be controlled without changing the angulation of the mandibular plane as well as favors an additional increment of mandibular growth for correction of Class II relation.²⁴ The ratio of total anterior facial height to lower facial height remained the same pre- and post-functional treatment with modified twin block appliance. However, in horizontal growers, trimming of the upper block facilitates the eruption of lower molars. The twin block appliance leads to clockwise rotation of the mandible along with sagittal correction leading to an increase in ramal height and total anterior facial height.²⁵

CONCLUSIONS

The twin block appliance was effective in the correction of skeletal Class II in both groups with different facial divergences. Sagittal correction of the mandible with good vertical control can be

REFERENCES

- Moyers RE, Riolo ML, Guire KE, Wainright RL, Bookstein FL. Differential diagnosis of Class II malocclusions: Part 1. Facial types associated with Class II malocclusions. American Journal of Orthodontics. 1980 Nov 1;78(5):477-94. www
- 2. Bjork A, Skieller V: Normal and abnormal growth of the mandible. A synthesis of longitudinal cephalometric implant studies over a period of 25 years. Eur. J. Orthod. 1983;5:1–46. 10.1093/ejo/5.1.1
- Pepicelli A, Woods M, Briggs C: The mandibular muscles and their importance in orthodontics: A contemporary review. Am. J. Orthod. Dentofac.Orthop. 2005;128(6):774–780. 16360920 10.1016/j. ajodo.2004.09.023
- 4. Graber Graber TM: The "three M's": Muscles, malformation, and malocclusion. Am. J. Orthod. 1963;49(6): 418–450. 10.1016/0002-9416(63)90167-2
- Casutt C, Pancherz H, Gawora M, Ruf S. Success rate and efficiency of activator treatment. The European Journal of Orthodontics. 2007 Dec 1;29(6):614-21.
- Doshi UH, Bhad WA: Springloaded bite-blocks for early correction of skeletal open bite associated with thumbsucking. Am. J. Orthod. Dentofac. Orthop. 2011;140(1):115–120. 10.1016/j. ajodo.2009.08.033
- 7. Rodrigues L, Jawale B, Jamenis S,

achieved with a high bite twin block appliance.

ACKNOWLEDGEMENT

We want to thank all our supporting staff of the department who were involved in this study.

Conflict of interest: None

Sadhunavar T. Application of magnets in orthodontics–A review. IP Journal of Surgery and Allied Sciences. 2020;2(3):50-7.

- Clark WJ: The twin block technique. A functional orthopedic appliance system. Am. J. Orthod. Dentofac.Orthop. 1988;93(1):1–18. 3422118 10.1016/0889-5406(88)90188-6
- Clark W: New Horizons in Orthodontics. Twin Block Functional Therapy: Applications in Dentofacial Orthopedics. Jaypee Brothers Medical Publishers (P) Ltd.;2015; p.361–361.
- 10. Aggarwal P, Kharbanda OP, Mathur R, Duggal R, Parkash H. Muscle response to the twin-block appliance: an electromyographic study of the masseter and anterior temporal muscles. American journal of orthodontics and dentofacial orthopedics. 1999;116(4):405-14.
- Clark WJ: The twin block technique A functional orthopedic appliance system. Am. J. Orthod. Dentofac. Orthop. 1988 Jan 1;93(1):1–8. 3422118 10.1016/0889-5406(88)90188-6
- 12. Baccetti T, Franchi L, Toth LR, McNamara Jr JA. Treatment timing for Twin-block therapy.American Journal of Orthodontics and Dentofacial Orthopedics. 2000 Aug 1;118(2):159-70.
- 13. Clark W: Design and management of Twin Blocks: reflections after 30 years of

clinical use. J. Orthod. 2010;37(3):209–216. 20805350 10.1179/14653121043110

- 14. Mills CM, McCulloch KJ. Treatment effects of the twin block appliance: a cephalometric study. Am J Orthod Dentofacial Orthop. 1998;114:15–24.
- 15. Toth LR, McNamara JA., Jr Treatment effects produced by the twin-block appliance and the FR-2 appliance of Fränkel compared with an untreated Class II sample. Am J Orthod Dentofacial Orthop. 1999;116:597–609.
- Lund DI, Sandler PJ: The effects of Twin Blocks: a prospective controlled study. Am. J. Orthod. Dentofac. Orthop. 1998;113(1):104–110. 9457025 10.1016/ S0889-5406(98)70282-3
- Trenouth MJ. Cephalometric evaluation of the Twin-block appliance in the treatment of Class II Division 1 malocclusion with matched normative growth data. Am J Orthod Dentofacial Orthop. 2000;117:54– 59.
- Jena A:Skeletal and dentoalveolar effects of Twin-block and bionator appliances in the treatment of Class II malocclusion: a comparative study - PubMed.[cited 2021 Aug 8].
- 19. Illing HM, Morris DO, Lee RT. A prospective evaluation of Bass, Bionator, and Twin Block appliances. Part I--The hard tissues. Eur J Orthod. 1998;20:501–516.

- 20. Brien K, Wright J: I. Effectiveness of early orthodontic treatment with the Twin-block appliance: a multicenter, randomized, controlled trial. Part 1: Dental and skeletal effects. Am. J. Orthod. Dentofac. Orthop. 2003;124(3):234–243.quiz 339. 10.1016/S0889-5406(03)00352-4
- 21. Toth LR, McNamara JA: Treatment effects produced by the twin-block appliance and the FR-2 appliance of Fränkel compared with an untreated Class II sample. Am. J. Orthod. Dentofac. Orthop. 1999;116(6):597–609. 10587592 10.1016/S0889-5406(99)70193-9
- 22. Vig PS, Vig KW: Hybrid appliances: a component approach to dentofacial orthopedics. Am. J. Orthod. Dentofac. Orthop. 1986;90(4):273–285. 3464189 10.1016/0889-5406(86)90084-3
- 23. Altuna G, Woodside DG: Response of the midface to treatment with increased vertical occlusal forces. Treatment and posttreatment effects in monkeys. Angle Orthod. 1985;55(3):251–263. 3863506
- 24. Harvold EP, Vargervik K: Morphogenetic response to activator treatment. Am. J. Orthod. 1971;60(5):478–490. 10.1016/0002-9416(71)90114-X
- Trenouth MJ. Cephalometric evaluation of the Twin-block appliance in the treatment of Class II Division 1 malocclusion with matched normative growth data. Am J Orthod Dentofacial Orthop. 2000;117:54–59.

Citation: Jha K, Adhikari M, Panthee P. Skeletal, Dental and Soft Tissue Effects of Twin Block Appliance In Different Facial Divergence Cases. JCMS Nepal. 2023; 19(4): 473-81.