Greek Warrior Helmet Facies (Wolf-hirschhorn Syndrome)

Biswas P¹, Choudhury R², Gayen S³, Guha D⁴, Roy S⁵, Dasgupta MK⁶

Abstract

Wolf-Hirschhorn syndrome (WHS) is caused by a chromosomal deletion of the band 4p16.3 with characteristic craniofacial features -'Greek warrior helmet'⁵ facies (prominent glabella, hypertelorism, broad beaked nose and frontal bossing), high-arched eyebrows, protruding eyes, epicanthal folds, short philtrum, distinct mouth with downturned corners, micrognathia, dysplastic ears, preauricular tags. Till date there are very few case reports of Wolf-Hirschhorn syndrome.Here we report a case that had characteristic dysmorphic facies (Figure 1) 'Greek warrior helmet' and was diagnosed as a case of WHS. But presence of Meningo-encephalocele and lissencephaly is rarely reported in literature in association with Wolf-hirschhorn syndrome till date.

Introduction

olf-Hirschhorn syndrome (WHS) is caused by a chromosomal deletion of the band 4p16.3¹ and was first described in 1961 by the Herbert L. Cooper and Kurt Hirschhorn² and thereafter by Ulrich Wolf, and Hirschhorn and their co-workers in 1965 in the articles in the German scientific magazine 'Humangenetik'^{3.4}. Wolf-Hirschhorn syndrome is a congenital malformation syndrome characterized by pre- and postnatal growth deficiency, developmental disability of variable degree, characteristic craniofacial features -'Greek warrior helmet'⁵ facies (prominent glabella, hypertelorism, broad beaked nose and frontal bossing), high-arched eyebrows, protruding eyes, epicanthal folds, short philtrum, distinct mouth with downturned corners, micrognathia, dysplastic ears, preauricular tags), and a seizure disorder. The typical craniofacial phenotype in combination with mental retardation, seizures, congenital heart defects, genital and renal anomalies is indicative of the diagnosis^{6.7}. Most of patients with WHS have a de novo deletion, usually on the paternal chromosome⁸. De novo unbalanced translocations have also been described in 1.6% of WHS patients9. The translocation t (4;8)(p16;p23)¹⁰ may be the most frequent after t(11q;22q), which is the most common reciprocal translocation in humans¹¹. It can be demonstrated by FISH(Fluorescence in situ hybridization) technique in cytogenetically normal parents of affected offspring¹². A familial translocation is responsible for only 5 – 13 % of cases¹³. WHS is mostly maternally inherited with a 2:1 ratio female to males¹⁴.

¹Dr. Prativa Biswas, MBBS, MD, RMO cum Clinical Tutor, Department of Paediatrics, Midnapur Medical College and Hospital, Paschim Midnapur, ²Dr. Rupam Choudhury, MBBS, Junior Resident, Department of Tropical Medicine, School of Tropical Medicine, Kolkata, ³Dr. Sibnath Gayen, MBBS, MD, Assistant Professor, Department of Paediatrics, R.G. Kar Medical College and Hospital, Kolkata, ⁴Dr, Debashree Guha, MBBS, MD, RMO cum Clinical Tutor, Department of Paediatrics, R.G. Kar Medical College and Hospital, Kolkata, ⁵Dr. Sutirtha Roy, MBBS, Medical Officer, Department of Neonatology, R.G. Kar Medical College And Hospital, Kolkata, ⁶Professor Dr. Malay Kumar Dasgupta, MBBS, MD, Professor, Department of Paediatrics, R.G. Kar Medical College and Hospital, Kolkata.

Department Attributed- Department of Paediatrics, R.G.Kar Medical College, Kolkata.

Address for correspondence:

Dr. Prativa Biswas E-mail: prativa1108@gmail.com

How to cite

Biswas P, Choudhury R, Gayen S, Guha D, Roy S, Dasgupta MK. Greek Warrior Helmet Facies (Wolf-hirschhorn Syndrome). J Nepal Paediatr Soc 2014;34(3):239-243.

doi: http://dx.doi.org/10.3126/jnps.v34i3.10289

This work is licensed under a Creative Commons Attribution 3.0 License.

0 00

The Case

Here we report a case of *female* neonate born of a term gestation to a 24 yrs old second gravida. Baby was low birth weight (2kgs) and presented with dysmorphic facies and respiratory distress along with scalp deformity.

It was a case of normal delivery and antenatal history was uneventful. However there was history of previous child's death in early neonatal period.

Baby was tachypneic (respiratory rate of 80/min with bilateral subcostal suction) and needed oxygen, 10% dextrose as intravenous fluid and kept under radiant warmer on servo-control mode.

On examination baby had characteristic *dysmorphic facies*- prominent glabella, hypertelorism, broad beaked nose and frontal bossing, high-arched eyebrows, protruding eyes, epicanthal folds, short philtrum, distinct mouth with downturned corners, and micrognathia- 'Greek warrior helmet' (Figure 1). Baby had *polydactyly and syndactyly* (Figure 2) of great toe of left foot and *syndactyly* (Figure 3) of ring finger of right hand. (Figure 4)

On palpation there was scalp defect with coming out of meninges and brain matter through the defectmeningo encephalocoel. (Figure 5). Baby showed generalized *hypotonia*. Baby developed seizure at 2 hours of age and capillary blood glucose was 86gms/ dl, calcium 9gms/dl and seizure was controlled by injection phenobarbitone. Baby developed intractable convulsions which was not controlled with multiple anticonvulsants (phenobarbitone, Phenytoin, Lorazepam, Midazolam) and succumbed to death within nine hours of birth.

Investigations: CT scan of brain (Figure 6) showed evidence of wide (22mm) bony gap seen in occipito-parietal region with associated *meningo-encephalocele* along with multiple septate cystic areas within it. There was evidence of multiple air-bubbles seen within the herniated component and also within brain parenchyma of occipital lobe. Cerebral sulci are effaced due to *lissencephaly*. No significant grey-white differentiation seen with loss of differentiation of different deep grey-matter regions. Apart from frontal horn of left ventricle, rest of ventricular system is not identified. Deformity of facial bone with *micrognathia* is suggestive from CT scan of brain.

Non-contrast CT scan (NCCT) of thorax (Figure 7) and abdomen (Figure 8) shows ill-defined areas of consolidation with air-bronchogram and associated ground-glass haze, seen to occupy almost whole of both lung fields, sparing anterior aspects of bases-suggestive of hyaline membrane disease. Mediastinal vascular structures were normal. No significant abnormalities were seen in abdominal structures from NCCT except hepatomegaly. Echocardiography showed no congenital structural abnormality.

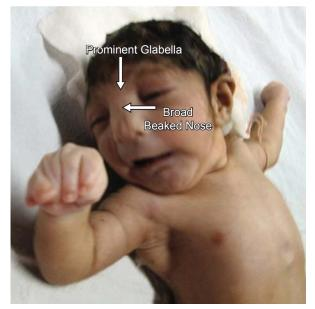

Fig 1: Showing dysmorphic facies

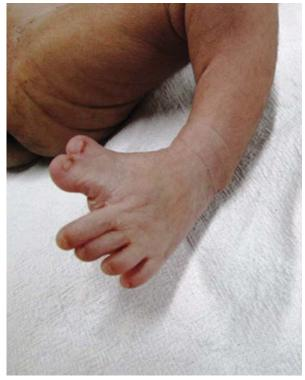

Fig 2: Showing Polydactyly and Syndactyly of Great Toe of Left Foot

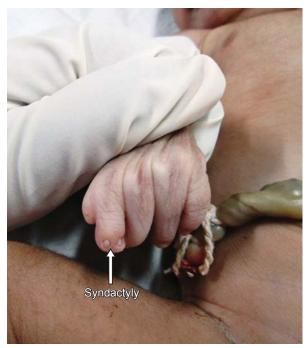

Fig 3: Showing Syndactyly of the Right Hand

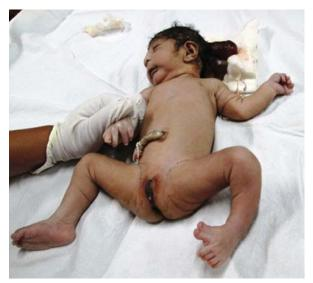

Fig 4: Whole Body Showing Generalised Hypotonia

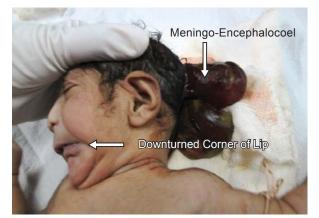

Fig 5: Showing Meningo-Encephalocoel

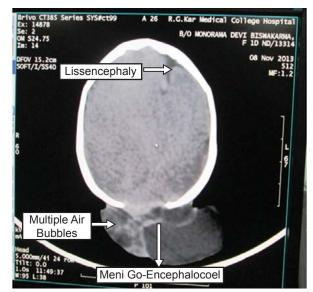

Fig 6: C T Scan Showing Meningo-Encephalocoel

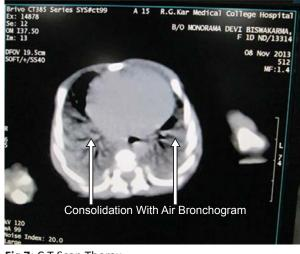

Fig 7: C T Scan Thorax

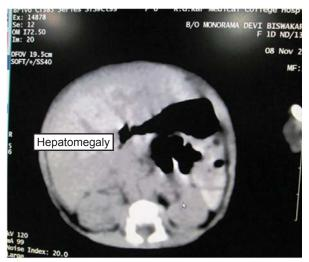

Fig 8: C T Scan Abdomen

Discussion

Wolf-hirschhorn syndrome is a rare 4p deletion syndrome with characteristic facial traits, CNS malformations (30%), low birth weight, short stature, muscular hypotonia, seizures (50-100%), congenital heart defects, colobomata of iris, genito urinary anomalies (25%), deafness, abnormalities of dermatoglyphics and skeletal abnormalities (60-70%)¹⁵. Battaglia¹⁶ evaluated 15 patients of which (33.3%) had heart lesions; (47%) had orofacial clefts; (87%) had a seizure disorder.A literature review¹⁷ of 22 reports of neuroimaging findings in WHS indicated that the most common findings were corpus callosum abnormalities (71%), focal white matter signal abnormalities (46%), lateral and third ventricle enlargement (42%), white matter volume reductions (42%), and periventricular cysts (29%). In our case there is presence of low birth weight, dysmorphic facies, syndactyly and polydactyly, generalized hypotonia, seizure, CNS anomaly in the form of meningo-encephalocele with lissencephaly.

Since the first Case report in 1961, about 159 cases have been published to till date¹⁸. Due to limited facilities for cytogenetic studies in India as well as in other developing countries, confirmatory diagnosis cannot be established in majority of cases. This may be the reason for the less number of published cases.

Conclusion

In a child with a clinical entity of mental retardation, associated with dysmorphic features and congenital anomalies, cytogenetic studies may help establish a specific diagnosis, which can predict the clinical outcome. There is no treatment available for this rare genetic syndrome but a multidisciplinary team approach is required including rehabilitation, speech communication therapy and genetic counselling. The risk of a parent having another child is unlikely unless the parent is a carrier of the disorder. Thus, parental advice for prenatal diagnosis should also be taken into consideration where facilities allow.

References

- Rodriguez L, Zollino M, Climent S, Mansilla E, Lopez-Grondona F, Martinez-Fernandez ML, et al. The new Wolf-Hirschhorn syndrome critical region (WHSCR-2): a description of a second case. Am J Med Genet A 2005; 136: 175-8.
- 2. Cooper H, Hirschhorn K. Apparent deletion of short arms of one chromosome (4 or 5) in a child

with defects of midline fusion. *Mammalian Chrom Nwsl* 1961;4:14.

- Hirschhorn K, Cooper HL, Firschein IL. Deletion of short arms of chromosome 4-5 in a child with defects of midline fusion. *Humangenetik* 1965;1(5):479-82.
- 4. Wolf U, Reinwein H, Porsch R, et al. [Deficiency on the short arms of a chromosome No. 4]. *Humangenetik* 1965;1(5):397-413.
- Ferrarini A, Selicorni A, Cagnoli G, Zollino M, Lecce R, Chines C, *et al.* Distinct facial dysmorphism, preand postnatal growth retardation, microcephaly and seizures, mental retardation and hypotonia. *Ital J Pediatr* 2003; 29: 393-7.
- Battaglia A, Carey JC, Viskochil DH, Cederholm P, Opitz JM. Wolf-Hirschhorn syndrome (WHS): a history in pictures. *Clin Dysmorphol* 2000, 9: 25-30.
- Wieczorek D, Krause M, Majewski F, Albrecht B, Horn D, Riess O, Gillessen-Kaesbach G. Effect of the size of the deletion and clinical manifestation in Wolf-Hirschhorn syndrome: analysis of 13 patients with a de novo deletion. *Eur J Hum Genet* 2000,8:519-526.
- Tupler R, Bortotto L, Bühler EM, Alkan M, Malik NJ, Bösch-Al Jadooa N, Memo L, Maraschio P. Paternal origin of the de novo deleted chromosome 4 in Wolf-Hirschhorn syndrome. J Med Genet 1992;42:201-205.
- 9. Lurie IW, Lazjuk GI, Ussova YI, Presman EB, Gurevich DB. The Wolf-Hirschhorn syndrome. I. Genetics. *Clin Genet* 1980;17:375-384.
- Wieczorek D, Krause M, Majewski F, Albrecht B, Meinecke P, Riess O, Gillessen-Kaesbach G. Unexpected high frequency of de novo unbalanced translocations in patients with Wolf-Hirschhorn syndrome. J Med Genet 2000;37:798-804.
- Giglio S, Calvari V, Gregato G, Gimelli G, Camanini S, Giorda R, Ragusa A, Guerneri S, Selicorni A, Stumm M, Tonnies H, Ventura M, Zollino M, Neri G, Barber J, Wieczorek D, Rocchi M, Zuffardi O. Heterozygous submicroscopic inversions involving olfactory receptor-gene clusters mediate the recurrent t(4;8)(p16;p23) translocation. *Am J Hum Genet* 2002;71:276-285.
- 12. Bergemann AD, Cole F, Hirschhorn K. The etiology of Wolf -Hirschhorn syndrome. *Trends Genet* 2005; 21: 188-95.
- 13. Centerwall WR, Thompson WP, Irving EA, Fobes CD. Translocation 4p- syndrome. *Am J Dis Child* 1975;129:366-370.

- Nahara K. Himoto Y, Yokoyama Y, Kasai R, Hasta A, Kikkawa K, Takahashi Y, Wkita Y, Kimura S, Kimoto H. The critical monosomic segment in 4psyndrome: a high-resolution banding study on five inherited cases *Jpn J Hum Genet* 1984;29:403-413.
- 15. Chen H. Wolf Hirschhorn syndrome, *Atlas of Genetic Diagnosis and Counseling*, 2006, Pg- 1047- 1050.
- 16. Battaglia A, Carey JC, Cederholm P, Viskochil DH, Brothman AR, Galasso C. Natural history of Wolf-

Hirschhorn syndrome :experience with 15 cases. *Pediatrics* 1999; 103(4 pt 1): 830-6.

- Verbrugge, J., Choudhary, A. K., Ladda, R. Tethered cord, corpus callosum abnormalities, and periventricular cysts in Wolf-Hirschhorn syndrome: Report of two cases and review of the literature. *Am J Med Genet* 149A: 2280-2284, 2009.
- Priolo M, Ciccone R, Bova I, Campolo G, Lagana C, Zuffardi O. Wolf- Hirschhorn syndrome. *Eur J Med Gen* 2006;49:279-91.