Nepal Journal of Epidemiology

eISSN 2091-0800

Short Communication



Fungal keratitis: study of increasing trend and common determinants

Yogesh Acharya¹, Bhawana Acharya², Priyanka Karki³

Abstract:

Fungal keratitis is one of the leading cause of ocular morbidity. Fungal keratitis possesses a clinical challenge due to its slow pathologic process, overlapping features, diagnostic difficulty, and potential complications. Its increasing trend can be attributed to the use of contact lens, non-judiciary corticosteroid, and vegetative trauma. Early diagnosis and treatment is the cornerstone for its effective control. Knowledge of pathological course and clinical characteristics of fungal keratitis will definitely add in early diagnosis and treatment, with reduction in ocular morbidity. This review article explores the risk factor of fungal keratitis, its clinical course and management strategy.

Keyword: Fungal eye Infections; contact lenses; risk factor; prevalence; complication.

Correspondence: Dr. Yogesh Acharya, MD, Assistant Professor, Research director, Department of epidemiology and preventive health, Avalon University School of Medicine, Santa Rosaweg 122-124, Willemstad, Curacao, Netherland Antilles

Email: dryogeshach@gmail.com

Received 15 October 2016/Revised 20 May 2017/Accepted 30 May 2017

Citation: Acharya Y, Acharya B, Karki P. Fungal keratitis: study of increasing trend and common determinants. Nepal J Epidemiol. 2017;7(2); 685-693.

This work is licensed under a Creative Commons Attribution 4.0 International License.

Copyright © 2017 CEA& INEA. Published online by NepJOL-INASP. www.nepjol.info/index.php/NJE

Introduction

Eye is the most beautiful thing in the world. Pure appreciation of beauty is only possible with the intact functioning eye. It is well said that vision controls the mind. We believe in what we see and we prefer to see what we believe in. Eye is a delicate organ and is kept free of pathogens and harmful microorganism by its natural protective mechanism. This natural check and balance is absolutely necessary for a healthy eye. Breach of this delicate balance of protective environment can lead to ocular diseases with visual morbidity.

Cornea is the major refractive and protective outer layer of eye. Inflammation of the cornea is known as keratitis. There are several causes of keratitis: infectious, physical or chemical. Infectious or microbial keratitis is a predictor of general health due to its higher incidence in community and associated complications. Microbial keratitis has long been a challenge for the physicians' due to its varied presentation, overlapping symptoms, and rapid progression. Bacterial keratitis is the most prevalent amongst microbial keratitis. But there has been a constant surge in fungal keratitis in the recent times due to multiple overlaying factors. Despite being a slow process in comparison to bacterial counterpart fungal keratitis possesses considerable ocular morbidity. Fungal keratitis carries a significant risk in developing countries and is one of the leading causes of vision loss [1]. Vegetative trauma in agriculturist and sand particles are the most common causes of mycotic keratitis in developing countries [2]. Middle age workingmen are more susceptible and constitutes majority of cases. Whereas, contact lens (CL) use is the leading cause in developed countries.

Fungi are distinct group of microbial organism. They are ubiquitous microbial eukaryotic pathogens. Fungal keratitis, also known as keratomycosis, is an important cause of microbial keratitis in the general population. Fungi are classified as yeasts or moulds. Yeasts ore oval or round bodies, with blastoconidium. Moulds are filamentous structures, known as hyphae. Hyphae can form a large mass of filaments known as mycelium. These filaments can be septate or non-septate. Fungi are capable of reproducing sexually as well as asexually. Sexual reproduction takes place through formation of spores and asexual by conidia or sporangiospores. Fungi infecting cornea are generally in asexual phase of life cycle, when cultured. Yeast like fungi are associated with the past history of ocular diseases, surgery and steroid use with poor clinical outcome. Filamentous fungi are usually found in patients with a history of ocular trauma [3].

Epidemiology:

There are more than 900,000 physician visit and 58,000 emergency visits related to keratitis and contact lens use in US, accounting an estimated expenditure of around \$175 million dollar in health care [4]. Contact lens provides a direct threat for microbial keratitis and around 26 million contact lens users have significant ocular health risk. Fungal keratitis is also an important predictor of ocular health in developing countries and is a major cause of unilateral blindness.

Risk factors:

Eye is susceptible to microbial infection due to local and systemic factors that invade the protective mechanism. These local factors like trauma to the eye ball, introduces and inoculates various fungal members into the eye with or without bacterial associates. Risk factors associated with fungal keratitis are Male, Trauma, Contact lens use, Topical corticosteroid use, Diabetes mellitus, and Low socioeconomic status.

Vegetative ocular trauma is undoubtedly the most common risk factor for fungal keratitis. Ocular trauma is essential to breach an intact corneal epithelium for introduction of microbial organism. Vegetative trauma predisposes to fungal infections being an important identifiable cause. It is extremely rare to encounter a case of fungal keratitis in an otherwise healthy eye, without any associated risk factors. This is because intact cornea is fairly resistant to microbial infections. Trauma helps to introduce and inoculate fungi directly into the cornea. Male are particularly more prone to fungal keratitis, as outdoor activities and farming practices predisposes to vegetative trauma.

CL use has become widespread in recent times. With an increase in CL use in the general community, the overall cases of fungal keratitis are also increasing. Although CL is implicated for major proportion of fungal keratitis, the overall prognosis is better in contact lens induced keratitis [3]. Factors associated with CL use and chances of fungal keratitis include nocturnal use during sleep, male gender, smoking history and socioeconomic status, relating to unhygienic contact lens behavior [5]. Microbes have higher chance of adherence to cornea with CL. Hypoxia and hypercapnia are pathogenic changes associated with CL induced microbial keratitis [6].

Antibiotics and corticosteroids use also render the eye susceptible to infections. Steroid has been the cornerstone of medical management for inflammatory disease process in modern medicine. Excessive steroid use leads to decrease in host defense mechanism and creates a favorable environment for fungal inoculation. Systemic disease like diabetes mellitus has emerged as a major risk factor in the recent years. Diabetes is becoming a global public health problem. Host defense is severely impaired in diabetes and high glucose provides a suitable growth media for microbial organism.

Table-2: Commonly isolated fungi in microbial keratitis.

Common	Uncommon
 Fusarium Aspergillus Candida Cladosporium Curvularia Rhizopus 	 Lophotrichus spp. Alternaria spp. Acremonium spp. Cryptococcus albidus Pythium insidiosum Other : Beauveria bassiana, Paecilomyces, Cunninghamella spinosum, Scedosporium apiospermum, Rhodotorula mucilaginosa, Cylindrocarpon lichenicola, Cladorrhinum bulbillosum.

Fig-1: Peripheral corneal fungal keratitis in slit-lamp microscopy.

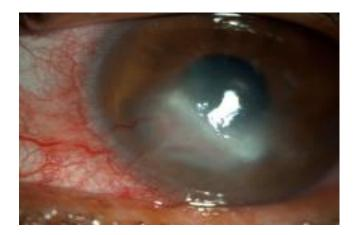

Fig-3: Corneal fungal ulcer with Hypopyon in slit-lamp microscopy.

Fig-2: Fungal keratitis with satellite lesions in slit-lamp microscopy.

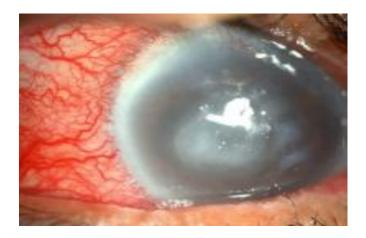

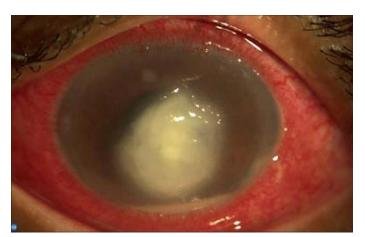

Fig-4: Corneal fungal abscess at periphery with infiltration in slit-lamp microscopy.

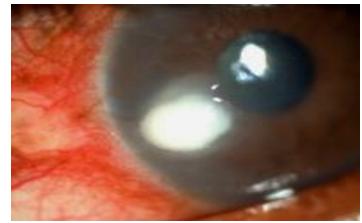

Fungal species:

Apergillus and *Fusarium* are two major cause of fungal keratitis. *Aspergillus* is associated with higher incidences of complications but shows better response with antifungal medications. Fungal keratitis due to *Candida* species has the worst clinical outcome [7]. Common fungal isolates from corneal scrapping of patients with clinically suspected keratitis are listed in Table-2.

Fusarium is mainly associated with contact lens induced keratitis. It is necessary to recognize *Fusarium* keratitis early in the period of its progression and adequate measures should be taken to minimize the ocular morbidity [8]. There have been multiple reported incidences of *Fusarium* keratitis with CL and ReNu CL solution (Bausch & Lomb) for lens care. This can be attributed to poor contact lens hygiene and improper use habits. Some of these patients required emergency penetrating keratoplasty for severe complicating keratitis despite the medical treatment [9]. There are different *Fusarium* species and complexes responsible for keratitis; *Fusarium* solani species complex, *Fusarium* oxysporum species complex and *Gibberella fujikuroi* species complex. *Fusarium solani* species complex is the most common [10].

There are many other fungal species implicated in fungal keratitis. These fungal species are responsible for sporadic cases of fungal keratitis and include: *Lophotrichus* spp. [11], *Alternaria* spp. [12], *Acremonium* spp. [13], *Cryptococcus albidus* [14]), *Pythium insidiosum* [15], *Beauveria bassiana* [16], *Paecilomyces* [17], *Cunninghamella spinosum* [18], *Scedosporium apiospermum* [19]), *Rhodotorula mucilaginosa* [20], *Cylindrocarpon lichenicola* [21], *Cladorrhinum bulbillosum* [22]. *Lophotrichus* species were isolated from the necrotic corneal sample complicating fungal keratitis after dog paw traumatic injury [11].

Presentation:

Keratitis usually presents with ocular pain, foreign body sensation and blurred vision. Affected eye will be red and the patient can have injection of the conjunctiva. Intense inflammatory process after infection usually results in copious amount of ocular secretions but secretions in fugal keratitis are usually scanty in contrast to other microbial infections.

Diagnosis:

Diagnosis of fungal keratitis starts with strong clinical suspicion with concurrent presence of risk factors. Diagnosis is strongly supported by suggestive clinical presentations and fungal isolation from corneal sample. Antibiotic unresponsiveness provides a clinical clue for diagnosis. Direct microscopic examination of cornea with subsequent of corneal sample culture, still remains the gold standard for fungal diagnosis.

Keratitis is best examined under slit lamp microscopy. Slit lamp microscopy will show dry, thick and raised corneal surface. Majority of cases will have stromal infiltrates with feathery margins and endothelial plaques (Fig-1). Satellite lesion is typically seen in fungal keratitis (Fig-2). Hypopyon is detected in most of the cases, which can lead to ocular hypertension (Fig-3). The identified risk factor for hypopyon includes infection with *Fusarium* and *Aspergillus*, in particular; and long duration of symptoms with larger lesion size [23]. It is not uncommon to see deep stromal infiltration, corneal abscess and dissemination of infection.

Once the presumptive diagnosis is made, corneal scrapping and corneal biopsy is taken as required for inoculation and isolation of organism. There are different ways to illustrate the presence of fungal keratitis. These methods include Gram's stain, Potassium hydroxide (KOH) mount, and Calcofluor white fluorescent staining and finally culture. Common culture media for fungus is Sabourauds Dextrose Agar. Direct visualization with KOH wet mount is commonly implicated followed by culture, being the most conclusive. (2) KOH is applied in corneal scrapping to dissolve epithelial strands. Use of 10% KOH better aids in fungal recognition and diagnosis. Definitive diagnosis lays on the foundation of culture and isolation. Culture facilitates the direct visualisation of fungi under microscopy. Culture and sensitivity will also guide the use of appropriate anti-fungal therapy for superior clinical recovery.

Polymerase Chain Reaction [24] and dot hybridization [25] are newer rapid detection technique for sensitive and specific diagnosis of fungal species. They have higher sensitivity than KOH wet mount and Gram smear [26] and are able to detect the fungus successfully in culture negative cases [27]. PCR high-resolution melting analysis is a variant PCR technique that is effective in differentiating between filamentous fungi and yeast form [28].

Management:

Management of fungal keratitis is directed by the objectives: a) distinctive diagnostic procedure to correctly identify the disease process, b) concurrent use of effective treatment modalities, c) eradication of the disease process, d) minimizing the complication, and e) prevention of future recurrences. This is achieved by the use of topical antifungal medication with or without surgical interventions. It is absolutely necessary to halt the disease progression early in the pathogenic process to reduce the overall complications and associated ocular morbidity.

Pharmacological management:

Pharmacological treatment of fungal keratitis rest on topical anti-fungal medications. There are currently no available antifungal recommendations in accordance with specific fungal isolation. Many of these anti-fugal differ in their corneal penetration activity and effectiveness. Topical instillation of the active antimicrobial pharmacological agents is still remains the gold standard treatment protocol. There are conflicting reports of intra-stromal injections but it has not shown proven added benefit over topical instillation [29].

Natamycin remains the cornerstone of anti-fungal therapy. Natamycin (5%) is the treatment of choice for filamentous fungi. Poor response to natamycin is directly related to increase infiltrate, larger scar size and perforation probability [30]. For candida species topical amphotericin B (0.1-0.3%) is frequently implicated with superior response [31]. There has been increasing evidence of topical voriconazole use in fungal favourable clinical keratitis with outcome. Topical voriconazole is especially useful in fungal keratitis not responding to natamycin [29]. Topical voriconazole is also effective against Cladosporium species [32]. There are different patterns of drug susceptibility in different groups of fungi. Therefore it is warranted that fungal specimen is taken and culture grown, for identification and antimicrobial sensitivity, if no response is visible after initiation of treatment [33].

Some fungal infection responds to topical fluoroquinolones, namely moxifloxacin [34]. This initial response leads to assumption of bacterial infection and eventually accounts for higher chances of complications with delay in diagnosis. It is necessary to understand that fluoroquinolone monotherapy will not be able to control most of the fungal infection and in turn can lead to prolongation of the disease course with chances of relapse.

Surgical management:

Surgery is definitely a choice for fungal keratitis, when response to pharmacological agent is poor and there is imminent threat of perforation. Surgery will eliminate the necrotic, infectious and antigenic source of ocular insult with creation of favourable environment for pharmacological agents to act and fastens healing [35].

Periodic debridement is an excellent procedure to remove dead and necrotic tissues from cornea. Debridement helps to improve the blood circulation, increase topical drug effectiveness and finally decrease the overall microbial load for speedy recovery. Conjunctival flap and lamellar or penetrating keratoplasty is applied in severe keratitis where a pharmacological agent fails. Patch graft and transplant can be used as final resort to restore the cornea and normal vision, whenever possible.

Corneal crosslinking:

Corneal crosslinking is an effective approach to control microbial keratitis. It is proven to have an excellent ulcer healing properties and induce overall reduction in hypopyon formation. There are few incidences of opacification of lens after crosslinking procedure [36]. Its efficacy is limited in viral keratitis due to incidences of corneal melting and tectonic keratoplasty [37]. Corneal collagen cross-linking with photoactivated riboflavin (CXL-PACK) has shown a promising outcome in-patient with advanced microbial keratitis with corneal melting. They decrease corneal perforation and recurrences in majority of patient [38]. CXL-PACK is safer procedure but it can increase the likelihood of bacterial keratitis in the patient because of epithelial removal necessary for the procedure. In addition to to it there are other potential factors responsible for causing keratitis, which can range from use of contact lens after local corticosteroid after the procedure. It is necessary for the physician to properly counsel the patient about this complication and caution should be taken to avoid them [39, 40].

Complications:

Fungal keratitis can result in several complications leading to visual disability. These complications can range from formation of abscess and mild to severe corneal scarring with loss of vision due to dissemination (Fig-4). Severe long-term disease process can lead to corneal perforation and dissemination of infection. Fungal infection also facilitates other superadded microbial keratitis. Patient can have an anterior segment disruption with increased intraocular pressure leading to glaucoma. Similarly it can result in endophthalmitis resulting in evisceration making the patient visually handicap.

Recent developments:

There are newer approaches for diagnosis of fungal corneal infection and treatment methods. Dot hybridization assay has been used successfully to diagnose *Cryptococcus albidus*, a rare fungi which and treated with intra-stromal injection of Amphotericin B [14]. MicroRNAs (MiRNAs) are RNA molecules in humans that do not code. They are responsible for regulation of functions in the human cell and show very high tissue specificity. They can be identified by PCR technique. They are evidences of increased MiRNA expression in fungal keratitis, indicating its role in pathologic process and potential target for modifications in the future [41].

Calprotectin is a neutrophil derived protein with potent antimicrobial property. Calprotectin uses Zn and Mn chelation to inhibit fungal growth. It has proven beneficial effect in *Aspergillus fumigatus* growth inhibition in experimental mice model and awaits further work in humans [42]. Lectin-like oxidized low-density lipoprotein receptor 1 (LOX-1) [43], spleen-tyrosine kinase (Syk) [44, 45] and intracellular nucleotide-binding oligomerization domain-containing protein (NOD)-like receptors [46] have also been isolated from *Aspergillus* infected corneal epithelial cells. LOX-1, Syk and NOD have basic role in modification of signalling pathways and its inhibitors can be used to regulate fungal growth in the future.

Photodynamic therapy with rose Bengal has been successful in restriction of certain fungal growth [47]. Riboflavin/UV-A has also been effective in *Fusarium, Aspergillus* and *Candida* after pre treatment with amphotericin B [48]. Combination therapy of antifungal medication with UV-A can prove safe and alternative to single therapy [49].

Discussion

There has been progressive incline in microbial keratitis in the recent time. Fungal keratitis, in particular, has the highest risk and possesses a significant threat for increased ocular morbidity owing to its slower course and diagnostic difficulty. This rapid surge can be attributed to increased contact lens use, and non judiciary antimicrobial and corticosteroid use, complicated by systemic disease interfering with immune status. Most of the cases in western world can be attributed to unhygienic contact lens use, whereas vegetative trauma in working class is the major cause in developing countries. Male has higher incidences of fungal keratitis but corneal reepithelialization time is higher in female in comparison with males, accounting higher recovery period [50].

Fusarium and *Aspergillus* are the common isolates from corneal scrapping, *Fusarium* associated with CL use. Healthy eye is relatively immune to fungal infection and ocular trauma provides an excellent opportunity for pathologic fungal inoculation into eye. Fungal keratitis has a relatively slow progression with dreadful complication that can range from corneal scarring to perforation and eventually loss of vision. Presence of satellite lesion is a strong indicator of fungal origin and strong clue can be provided by the fact that fungal corneal ulcers are not responsive to traditional antibiotics.

There is a major reduction in ocular morbidity with early diagnosis and treatment [1]. The traditional approach consists of slit lamp microscopic examination and corneal scrapping for identification and culture. There are newer rapid diagnostic technique with higher sensitivity and specificity like PCR. The prompt diagnosis is to be followed by effective management. Management is guided by topical antifungal therapy and surgery, if needed.

Conclusion

Fungal keratitis is one of the leading causes of ocular morbidity. Recognized common risk factors include vegetative trauma, widespread contact lens use, prolonged non-judiciary corticosteroid prescription, and systemic disease like diabetes mellitus. Fungal keratitis possesses a clinical challenge due to its slow pathologic disease process, overlapping features with other microbial keratitis and potential complications. The knowledge of clinical characteristics of fungal keratitis with its determinants will certainly help in early diagnosis and overall reduction in visual morbidity associated with it.

List of abbreviations:

- 1. Contact Lens (CL)
- 2. Potassium Hydroxide(KOH)
- 3. Polymerase Chain Reaction(PCR)
- 4. Collagen cross-linking with photoactivated riboflavin (CXL-PACK)
- 5. MicroRNAs (MiRNAs)
- 6. Lectin-like oxidized receptor-1 (LOX -1)

- 7. Spleen-tyrosine kinase (Syk)
- 8. Nucleotide-binding oligomerization domain (NOD)

Authors' contributions:

YA and BA conceived the idea. YA, BA, and PK reviewed the literature and drafted the manuscript. All authors reviewed, edited and agreed on the final version of this manuscript. Authors' affiliations:

¹Assistant professor, Avalon University School of Medicine, Willemstad, Curacao, Netherland Antilles.

² Registered nurse, VHA home health care, Toronto, Ontario, Canada.

³Medical officer, Nobel Medical College and Hospital, Biratnagar, Morang, Nepal.

Conflict of interest:

The authors hereby announce that they have no conflict of interest arising from the study.

Source of Support:

Nil

References

1. Słowik M, Biernat MM, Urbaniak-Kujda D, Kapelko-Słowik K, Misiuk-Hojło M. Mycotic Infections of the Eye. Adv Clin Exp Med. 2015;24(6):1113-7. doi: 10.17219/acem/50572. PMID: 26771986.

https://doi.org/10.17219/acem/50572

2. Gupta MK, Chandra A, Prakash P, Banerjee T, Maurya OP, Tilak R. Fungal keratitis in north India; Spectrum and diagnosis by Calcofluor white stain. Indian J Med Microbiol. 2015;33(3):462-3. doi: 10.4103/0255-0857.158609. PMID: 26068366.

https://doi.org/10.4103/0255-0857.158609

3. Inoue Y, Ohashi Y, Suzuki T, Shimomura Y, Fukuda M, Sotozono C, Hatano H, Eguchi H, Araki-Sasaki K, Hoshi S, Sunada A, Asari S, Yaguchi T, Makimura K, Yokokura S, Mochizuki K, Monden Y, Nejima R; Multicenter Study Group of Fungal Keratitis in Japan. [Multicenter Prospective Observational Study of Fungal Keratitis--Current Status of Patients' Background, Clinical Findings, Treatment and Prognosis]. [Article in Japanese] Nippon Ganka Gakkai Zasshi. 2016;120(1):5-16. PMID: 26950964.

PMid:26950964

4. Collier SA, Gronostaj MP, MacGurn AK, Cope JR, Awsumb KL, Yoder JS, Beach MJ; Centers for Disease Control and Prevention (CDC). Estimated burden of keratitis-United States, 2010. MMWR Morb Mortal Wkly Rep. 2014;63(45):1027-30. PMID: 25393221.

PMid:25393221

5. Liesegang TJ. Contact lens-related microbial keratitis: Part I: Epidemiology. Cornea. 1997;16(2):125-31. PMID: 9071523. https://doi.org/10.1097/00003226-199703000-00003 https://doi.org/10.1097/00003226-199703000-00002 PMid:9071523 6. Liesegang TJ. Contact lens-related microbial keratitis: Part II: Pathophysiology. Cornea. 1997;16(3):265-73. PMID: 9143796.

https://doi.org/10.1097/00003226-199705000-00002

PMid:9143796

7. Nielsen SE, Nielsen E, Julian HO, Lindegaard J, Højgaard K, Ivarsen A, Hjortdal J, Heegaard S. Incidence and clinical characteristics of fungal keratitis in a Danish population from 2000 to 2013. Acta Ophthalmol. 2015;93(1):54-8. doi: 10.1111/aos.12440. Epub 2014 May 19. PMID: 24836583.

https://doi.org/10.1111/aos.12440

8. Hu S, Fan VC, Koonapareddy C, Du TT, Asbell PA. Contact lens-related Fusarium infection: case series experience in New York City and review of fungal keratitis. Eye Contact Lens. 2007;33(6 Pt 1):322-8. PMID: 17993829.

https://doi.org/10.1097/ICL.0b013e3180645d17

PMid:17993829

9. Gorscak JJ, Ayres BD, Bhagat N, Hammersmith KM, Rapuano CJ, Cohen EJ, Burday M, Mirani N, Jungkind D, Chu DS. An outbreak of Fusarium keratitis associated with contact lens use in the northeastern United States. Cornea. 2007;26(10):1187-94. DOI: 10.1097/ICO.0b013e318142b932. PMID: 18043174.

https://doi.org/10.1097/ICO.0b013e318142b932

10. Sun S, Lyu Q, Han L, Ma Q, Hu H, He S, Tao S, Zhang J, Zhang H, Wang L. [Molecular identification and in vitro susceptibility of Fusarium from fungal keratitis in central China]. [Article in Chinese] Zhonghua Yan Ke Za Zhi. 2015;51(9):660-7. PMID: 26693650.

PMid:26693650

11. Eghrari AO, Gibas C, Watkins T, Vahedi S, Lee R, Houle E, Suarez MJ, Eberhart C, Sutton DA, Wiederhold NP, Sikder S, Zhang SX. First Human Case of Fungal Keratitis Caused by a Putatively Novel Species of Lophotrichus. J Clin Microbiol. 2015;53(9):3063-7. doi: 10.1128/JCM.00471-15. Epub 2015 Jun 24. PMCID: PMC4540931 PMID: 26109445.

https://doi.org/10.1128/JCM.00471-15

12. Usui T, Misawa Y, Honda N, Tomidokoro A, Yamagami S, Amano S. Nontraumatic keratomycosis caused by Alternaria in a glaucoma patient. Int Ophthalmol. 2009;29(6):529-31. doi: 10.1007/s10792-008-9260-0. Epub 2008 Sep 17. PMID: 18797820.

https://doi.org/10.1007/s10792-008-9260-0

13. Haddad RS, El-Mollayess GM. Combination of intracameral and intrastromal voriconazole in the treatment of recalcitrant Acremonium fungal keratitis. Middle East Afr J Ophthalmol. 2012;19(2):265-8. doi: 10.4103/0974-9233.95271. PMCID: PMC3353683 PMID: 22623874.

https://doi.org/10.4103/0974-9233.95271

14. Huang YH, Lin IH, Chang TC, Tseng SH. Early diagnosis and successful treatment of Cryptococcus albidus keratitis: a case report and literature review. Medicine (Baltimore).

2015;94(19):e885. doi: 10.1097/MD.00000000000885. PMCID: PMC4602580 PMID: 25984681.

https://doi.org/10.1097/MD.00000000000885

15. Lelievre L, Borderie V, Garcia-Hermoso D, Brignier AC, Sterkers M, Chaumeil C, Lortholary O, Lanternier F. Imported pythium insidiosum keratitis after a swim in Thailand by a contact lens-wearing traveler. Am J Trop Med Hyg. 2015;92(2):270-3. doi: 10.4269/ajtmh.14-0380. Epub 2014 Dec 22. PMCID: PMC4347328 PMID: 25535313.

https://doi.org/10.4269/ajtmh.14-0380

16. Mitani A, Shiraishi A, Miyamoto H, Sunada A, Ueda A, Asari S, Zheng X, Yamamoto Y, Hara Y, Ohashi Y. Fungal keratitis caused by Beauveria bassiana: drug and temperature sensitivity profiles: a case report. BMC Res Notes. 2014;7:677. doi: 10.1186/1756-0500-7-677. PMCID: PMC4189432 PMID: 25260975.

https://doi.org/10.1186/1756-0500-7-677

17. Arnoldner MA, Kheirkhah A, Jakobiec FA, Durand ML, Hamrah P. Successful treatment of Paecilomyces lilacinus keratitis with oral posaconazole. Cornea. 2014;33(7):747-9. doi: 10.1097/ICO.00000000000143. PMCID: PMC4071292 PMID: 24858020.

https://doi.org/10.1097/ICO.00000000000143

18. Bhandary SV, VijayaPai H, Rao LG, Yegneswaran PP. Cunninghamella spinosum fungal corneal ulcer- first case report. Indian J Ophthalmol. 2014;62(3):375-6. doi: 10.4103/0301-4738.130436. PMCID: PMC4061691 PMID: 24722275.

https://doi.org/10.4103/0301-4738.130436

19. Kalkan Akçay E, Açıkgöz ZC, Can ME, Celikbilek N, Dereli Can G, Cağıl N. [Fungal keratitis caused by Scedosporium apiospermum: first report from Turkey].[Article in Turkish] Mikrobiyol Bul. 2013;47(4):727-33. PMID: 24237443.

https://doi.org/10.5578/mb.5262

PMid:24237443

20. Saha S, Sengupta J, Chatterjee D, Banerjee D. Rhodotorula mucilaginosa Keratitis: a rare fungus from Eastern India. Indian J Ophthalmol. 2014;62(3):341-4. doi: 10.4103/0301-4738.111133. PMCID: PMC4061676 PMID: 23619486.

https://doi.org/10.4103/0301-4738.111133

21. Gaujoux T, Borsali E, Gavrilov JC, Touzeau O, Goldschmidt P, Despiau MC, Chaumeil C, Laroche L, Borderie V. [Fungal keratitis caused by Cylindrocarpon lichenicola].

[Article in French] J Fr Ophtalmol. 2012;35(5):356.e1-5. doi: 10.1016/j.jfo.2011.06.005. Epub 2011 Dec 2. PMID: 22137679.

https://doi.org/10.1016/j.jfo.2011.06.005

22. Gajjar DU, Pal AK, Santos JM, Ghodadra BK, Vasavada AR. Severe pigmented keratitis caused by Cladorrhinum

bulbillosum. Indian J Med Microbiol. 2011;29(4):434-7. doi: 10.4103/0255-0857.90191. PMID: 22120812.

https://doi.org/10.4103/0255-0857.90191

23. Xu LJ, Song XS, Zhao J, Sun SY, Xie LX. Hypopyon in patients with fungal keratitis. Chin Med J (Engl). 2012;125(3):470-5. PMID: 22490405.

24. Thomas PA, A Teresa P, Theodore J, Geraldine P. PCR for the molecular diagnosis of mycotic keratitis. Expert Rev Mol Diagn. 2012;12(7):703-18. doi: 10.1586/erm.12.65. PMID: 23153238.

https://doi.org/10.1586/erm.12.65

25. Kuo MT, Chang HC, Cheng CK, Chien CC, Fang PC, Chang TC. A highly sensitive method for molecular diagnosis of fungal keratitis: a dot hybridization assay. Ophthalmology. 2012;119(12):2434-42. doi: 10.1016/j.ophtha.2012.06.049. Epub 2012 Sep 8. PMID: 22968143.

https://doi.org/10.1016/j.ophtha.2012.06.049

26. Vengayil S, Panda A, Satpathy G, Nayak N, Ghose S, Patanaik D, Khokhar S. Polymerase chain reaction-guided diagnosis of mycotic keratitis: a prospective evaluation of its efficacy and limitations. Invest Ophthalmol Vis Sci. 2009;50(1):152-6. doi: 10.1167/iovs.07-1283. Epub 2008 Aug 8. PMID: 18689703.

https://doi.org/10.1167/iovs.07-1283

27. Tananuvat N, Salakthuantee K, Vanittanakom N, Pongpom M, Ausayakhun S. Prospective comparison between conventional microbial work-up vs PCR in the diagnosis of fungal keratitis. Eye (Lond). 2012;26(10):1337-43. doi: 10.1038/eye.2012.162. Epub 2012 Aug 10. PMCID: PMC3470041 PMID: 22878442.

https://doi.org/10.1038/eye.2012.162

28. Goldschmidt P, Degorge S, Che Sarria P, Benallaoua D, Semoun O, Borderie V, Laroche L, Chaumeil C. New strategy for rapid diagnosis and characterization of fungal infections: the example of corneal scrapings. PLoS One. 2012;7(7):e37660. doi: 10.1371/journal.pone.0037660. Epub 2012 Jul 2. PMCID: PMC3388096 PMID: 22768289.

https://doi.org/10.1371/journal.pone.0037660

29. Sharma N, Chacko J, Velpandian T, Titiyal JS, Sinha R, Satpathy G, Tandon R, Vajpayee RB. Comparative evaluation of topical versus intrastromal voriconazole as an adjunct to natamycin in recalcitrant fungal keratitis. Ophthalmology. 2013;120(4):677-81. doi: 10.1016/j.ophtha.2012.09.023. Epub 2012 Dec 12. PMID: 23246119.

https://doi.org/10.1016/j.ophtha.2012.09.023

30. Sun CQ, Lalitha P, Prajna NV, Karpagam R, Geetha M, O'Brien KS, Oldenburg CE, Ray KJ, McLeod SD, Acharya NR, Lietman TM; Mycotic Ulcer Treatment Trial Group. Association between in vitro susceptibility to natamycin and voriconazole and clinical outcomes in fungal keratitis. Ophthalmology. 2014;121(8):1495-500.e1. doi: 10.1016/j.ophtha.2014.03.004. Epub 2014 Apr 16. PMCID: PMC4122634 PMID: 24746358.

https://doi.org/10.1016/j.ophtha.2014.03.004

31. Thomas PA. Fungal infections of the cornea. Eye (Lond). 2003;17(8):852-62. DOI: 10.1038/sj.eye.6700557. PMID: 14631389.

https://doi.org/10.1038/sj.eye.6700557

32. Cheng SC, Lin YY, Kuo CN, Lai LJ. Cladosporium keratitis - a case report and literature review. BMC Ophthalmol. 2015;15:106. doi: 10.1186/s12886-015-0092-1. PMCID: PMC4545699 PMID: 26286482.

https://doi.org/10.1186/s12886-015-0092-1

33. Sunada A, Asari S, Inoue Y, Ohashi Y, Suzuki T, Shimomura Y, Fukuda M, Sotozono C, Hatano H, Eguchi H, Araki-Sasaki K, Hoshi S, Yaguchi T, Makimura K, Yokokura S, Mochizuki K, Monden Y, Nejima R; Multicenter Study Group of Fungal Keratitis in Japan. [Multicenter Prospective Observational Study of Fungal Keratitis--Identification and Susceptibility Test of Fungi]. [Article in Japanese] Nippon Ganka Gakkai Zasshi. 2016;120(1):17-27. PMID: 26950965. PMid:26950965

34. Matoba AY. Fungal keratitis responsive to moxifloxacin monotherapy. Cornea. 2012;31(10):1206-9. doi: 10.1097/ICO.0b013e31823f766c. PMCID: PMC3436968 PMID: 22673848.

https://doi.org/10.1097/ICO.0b013e31823f766c

35. Thomas PA, Kaliamurthy J. Mycotic keratitis: epidemiology, diagnosis and management. Clin Microbiol Infect. 2013;19(3):210-20. doi: 10.1111/1469-0691.12126. Epub 2013 Feb 9. PMID: 23398543.

https://doi.org/10.1111/1469-0691.12126

36. Ramona B, Catalina C, Andrei M, Daciana S, Calin T. Collagen crosslinking in the management of microbial keratitis. Rom J Ophthalmol. 2016;60(1):28-30. PMID: 27220229.

PMid:27220229

37. Papaioannou L, Miligkos M, Papathanassiou M. Corneal Collagen Cross-Linking for Infectious Keratitis: A Systematic Review and Meta-Analysis. Cornea. 2016;35(1):62-71. doi: 10.1097/ICO.00000000000644. PMID: 26509768.

https://doi.org/10.1097/ICO.00000000000644

38. Said DG, Elalfy MS, Gatzioufas Z, El-Zakzouk ES, Hassan MA, Saif MY, Zaki AA, Dua HS, Hafezi F. Collagen cross-linking with photoactivated riboflavin (PACK-CXL) for the treatment of advanced infectious keratitis with corneal melting. Ophthalmology. 2014;121(7):1377-82. doi: 10.1016/j.ophtha.2014.01.011. Epub 2014 Feb 25. PMID: 24576886.

https://doi.org/10.1016/j.ophtha.2014.01.011

39. Pérez-Santonja JJ, Artola A, Javaloy J, Alió JL, Abad JL. Microbial keratitis after corneal collagen crosslinking. J

Cataract Refract Surg. 2009;35(6):1138-40. doi: 10.1016/j.jcrs.2009.01.036. PMID: 19465303.

https://doi.org/10.1016/j.jcrs.2009.01.036

40. Sharma N, Maharana P, Singh G, Titiyal JS. Pseudomonas keratitis after collagen crosslinking for keratoconus: case report and review of literature. J Cataract Refract Surg. 2010;36(3):517-20. doi: 10.1016/j.jcrs.2009.08.041. PMID: 20202556.

https://doi.org/10.1016/j.jcrs.2009.08.041

41. Boomiraj H, Mohankumar V, Lalitha P, Devarajan B. Human Corneal MicroRNA Expression Profile in Fungal Keratitis. Invest Ophthalmol Vis Sci. 2015;56(13):7939-46. doi: 10.1167/iovs.15-17619. PMID: 26720440.

https://doi.org/10.1167/iovs.15-17619

42. Clark HL, Jhingran A, Sun Y, Vareechon C, de Jesus Carrion S, Skaar EP, Chazin WJ, Calera JA, Hohl TM, Pearlman E. Zinc and Manganese Chelation by Neutrophil S100A8/A9 (Calprotectin) Limits Extracellular Aspergillus fumigatus Hyphal Growth and Corneal Infection. J Immunol. 2016;196(1):336-44. doi: 10.4049/jimmunol.1502037. Epub 2015 Nov 18. PMID: 26582948.

https://doi.org/10.4049/jimmunol.1502037

43. Li C, Zhao G, Che C, Lin J, Li N, Hu L, Jiang N, Liu Y. The Role of LOX-1 in Innate Immunity to Aspergillus fumigatus in Corneal Epithelial Cells. Invest Ophthalmol Vis Sci. 2015;56(6):3593-603. doi: 10.1167/iovs.14-15989. PMID: 26047046.

https://doi.org/10.1167/iovs.14-15989

44. Liu Y, Zhao G, Lin J, Li C, Li Q, Che C, Wang Q, Hu L. The role of Syk signaling in antifungal innate immunity of human corneal epithelial cells. BMC Ophthalmol. 2015;15:55. doi: 10.1186/s12886-015-0041-z. PMCID: PMC4451931 PMID: 26036769.

https://doi.org/10.1186/s12886-015-0041-z

45. Poeck H, Ruland J. SYK kinase signaling and the NLRP3 inflammasome in antifungal immunity. J Mol Med (Berl). 2010;88(8):745-52. doi: 10.1007/s00109-010-0631-4. Epub 2010 Apr 17. PMID: 20401456.

https://doi.org/10.1007/s00109-010-0631-4

46. Zhang Y, Wu J, Xin Z, Wu X. Aspergillus fumigatus triggers innate immune response via NOD1 signaling in human corneal epithelial cells. Exp Eye Res. 2014;127:170-8. doi: 10.1016/j.exer.2014.07.025. Epub 2014 Aug 6. PMID: 25108222.

https://doi.org/10.1016/j.exer.2014.07.025

47. Arboleda A, Miller D, Cabot F, Taneja M, Aguilar MC, Alawa K, Amescua G, Yoo SH, Parel JM. Assessment of rose bengal versus riboflavin photodynamic therapy for inhibition of fungal keratitis isolates. Am J Ophthalmol. 2014;158(1):64-70.e2. doi: 10.1016/j.ajo.2014.04.007. Epub 2014 Apr 29. PMCID: PMC4075940 PMID: 24792103.

https://doi.org/10.1016/j.ajo.2014.04.007

48. Sauer A, Letscher-Bru V, Speeg-Schatz C, Touboul D, Colin J, Candolfi E, Bourcier T. In vitro efficacy of antifungal treatment using riboflavin/UV-A (365 nm) combination and amphotericin B. Invest Ophthalmol Vis Sci. 2010;51(8):3950-3. doi: 10.1167/iovs.09-4013. Epub 2010 Mar 24. PMID: 20335618.

https://doi.org/10.1167/iovs.09-4013

49. Choi KS, Yoon SC, Rim TH, Han SJ, Kim ED, Seo KY. Effect of voriconazole and ultraviolet-A combination therapy compared to voriconazole single treatment on Fusarium solani fungal keratitis. J Ocul Pharmacol Ther. 2014;30(5):381-6. doi: 10.1089/jop.2013.0167. Epub 2014 Apr 11. PMCID: PMC4043359 PMID: 24724576.

https://doi.org/10.1089/jop.2013.0167

50. Krishnan T, Prajna NV, Gronert K, Oldenburg CE, Ray KJ, Keenan JD, Lietman TM, Acharya NR. Gender differences in re-epithelialisation time in fungal corneal ulcers. Br J Ophthalmol. 2012;96(1):137-8. doi: 10.1136/bjophthalmol-2011-300441. Epub 2011 Oct 6. PMCID: PMC3830552 PMID: 21979901.

https://doi.org/10.1136/bjophthalmol-2011-300441