Original Article

Suman Rijal, MS, MCH

Consultant Neurosurgeon, Department of Neurosurgery Upendra Devkota Memorial National Institute of Neurological and Allied Sciences

Pankaj Raj Nepal, FCPS

Consultant Neurosurgeon, Department of Neurosurgery Upendra Devkota Memorial National Institute of Neurological and Allied Sciences

Suresh Bishokarma, MS

MCH Neurosurgery Resident, Department of Neurosurgery, Upendra Devkota Memorial National Institute of Neurological and Allied Sciences ORCID: 0000-0001-9448-842X

Kajan Ranabhat, MD

Consultant Radiologist, Department of Radiology Upendra Devkota Memorial National Institute of Neurological and Allied Sciences

Dinesh Nath Gongal, MS, FRCS

Director of Academy, Department of Neurosurgery Upendra Devkota Memorial National Institute of Neurological and Allied Sciences

Address for correspondence:

Dr. Suman Rijal, MS, MCH Consultant Neurosurgeon

Department of Neurosurgery, UpendraDevkota Memorial National Institute of Neurological and Allied Sciences, Bansbari, Kathmandu, Nepal,

P. O. Box: 3711

Email: dr.rijalsuman@gmail.com

Date submitted: 2/11/2018 **Date accepted:** 28/12/2018

To access Nepal Journal of Neuroscience, Archives scan QR code:



ural venous sinuses are a complexof venous channels that lie between the two layers of dura mater, lined by endothelium, have no valves, and their walls are devoid of muscular tissue. They drain blood from the brain and cranial bones. 12 The cerebral veins

Morphometric Relationship of the Transverse Sinus with Sigmoid Sinus Groove and Jugular Foramen

Cranial venous sinus anatomy is fundamental in neurosurgery and radiology, especially in surgical planning and treatment of neurological diseases. In this study, we aimed to study the morphometric relationship of the transverse sinus with sigmoid sinus groove and jugular foramen and imply if this relationship could aid in diagnosing the transverse sinus thrombosis. This is a retrospective analytical study conducted in our center among 30 patients who underwent Computed Tomography (CT)venogram during a period of 1 year. Diameter of transverse sinus and sigmoid groove at midpoint, and diameter of jugular foramen as it enters the skull base were collected. Relation of transverse sinus with sigmoid sinus groove and jugular foramen was analyzed. There were 60 transverse sinuses in the study with left and right being 50% (30 each). Mean age of patients collected was 53.20 years. There were 43.3% male and 56.7% female patients. Diameter of the Transverse sinus has statistically significantly linear relationship with the diameter of the sigmoid sinus groove and jugular foramen (p<0.001) and was positively correlated (r= 0.651 and 0.624 respectively). Diameter of the transverse sinus has significant positive linear correlation with the sigmoid sinus groove and jugular foramen.

Keywords: jugular foramen,morphometry, sigmoid sinus groove, transverse sinus, venous sinus

Morphometric Relationship of the Transverse Sinus with Sigmoid Sinus Groove and Jugular Foramen

and venous sinuses have complex anatomy and marked variability. Normal variations of the venous sinuses include aplasia and/or hypoplasia of certain segments, duplication or fenestration, arachnoid granulations, and the presence of embryological remnants such as a persistent falcine or occipital sinus.⁹

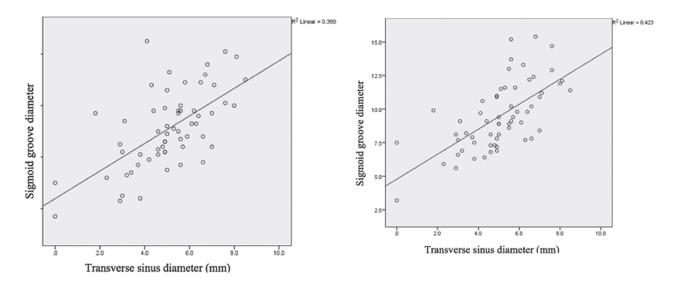

Figure 1: Linear relationship of transverse sinus with sigmoid sinus groove diameter (A) and jugular foramen diameter (B).

The understanding of the cranial venous sinus anatomy is fundamental in neurosurgery and radiology, especially in surgical planning and treatment of neurological diseases, and to avoid complications.^{2,4}

In this study, we aimed to study the morphometric relationship of the transverse sinus with sigmoid sinus groove and jugular foramen and imply if this relationship could aid in diagnosing the transverse sinus thrombosis.

Methods:

CT venogramof 36 patients was acquired. Six patients were excluded due to sinus venous thrombosis. A total of 30venous phase of Computed Tomographic Angiogram (CTA) were retrospectively analyzed. All examinations were performed by single consultant radiologist (K.R). Approval for study was made by the Ethics Committee of Upendra Devkota Memorial National Institute of Neurological and Allied Sciences. Epidemiological variables and radiological variables were recorded in Performa. Patient demography was recorded. Source images of CT venogram were used for all measurement. Diameter of transverse sinus was measured at midpoint and sigmoid groove diameter was measured at its midpoint. Diameter of jugular foramen was measured tit enters the skull base were collected. The measurement ratio right/ left of the sinuses (or IJV) were stratified according to dominance. A venous sinus was classified as dominant when the measurement ratio was more than 1.5 (more than 50% than the contralateral side) and venous sinus was classified as non-dominant when the measurement ratio was less than 0.67. A venous sinus was classified as codominant when the measurement ratio was between 0.67

and 1.5 (sinuses measuring between the upper and lower limit of 50%). Data entry done in SPSS ver 20. P value of <0.05 was considered significant. Relation of transverse sinus with sigmoid sinus groove and jugular foramen was analyzed with correlation test.

Results:

30 patients were included in this study. Mean age of the patients was 53.20±15.64 years ranged 15 to 78 years. Most of them were female (56.7%) with female to male ratio of 1.3. Mean diameter of transverse sinus was 5.04±1.76mm, sigmoid groove was 9.48±5.09mm and jugular foramen was 5.09±1.51mm. Moreover, mean diameter of right transverse sinus was 6.16±1.11mm, right sigmoid groove was 10.71±5.87mm and right jugular foramen was 5.87±1.32mm while mean diameter of left transverse sinus was 3.93±1.57mm, left sigmoid groove was 8.25±2.29mm and left jugular foramen was 4.31±1.26mm. Left transverse sinus was aplastic in one case (Table 1).

Right sided predominance was seen in 56.6% of transverse sinus, 53.3.6% of sigmoid sinus and 60% of jugular foramen. While left sided predominance was seen in 3.4% of transverse sinus only. Equal size of transverse sinus was seen in 40%, sigmoid sinus in 46.7% and jugular foramen in 40% cases (Table 2).

Mean diameter of transverse sinus has statistically significantly linear relationship with the diameter of the sigmoid sinus groove and jugular foramen (p<0.001) and was positively correlated (r=0.651 and 0.624 respectively) (Figure 1).

		Total	Right	Left	Dwalna	
		N=60	N=30	N=30	P value	
Transverse sinus	Minimum	0	4.1	0	0.00040	
	Maximum	8.5	8.5	6.6		
	Mean	5.04	6.16	3.93		
	SD	1.76	1.11	1.57		
Sigmoid groove	Minimum	3.2	7.3	3.2		
	Maximum	15.4	15.4	15.2	0.000064	
	Mean	9.48	10.71	8.25		
	SD	5.09	5.87	2.29		
Jugular foramen	Minimum	1.7	3.5	1.7		
	Maximum	8.5	8.5	6.8	0.000018	
	Mean	5.09	5.87	4.31		
	SD	1.51	1.32	1.26		

Table 1: Diameter of variables

	Transverse sinus		Sigmoid sinus groove		Jugular foramen	
	Frequency	Percent	Frequency	Percent	Frequency	Percent
Right dominance	17	56.6	16	53.3	18	60
Equal	12	40	13	46.7	12	40
Left dominance	1	3.4	0	0	0	0

Table 2: Comparison of measurement in respect to laterality.

Discussion:

Venous sinuses of brain lie between the two layers of dura mater, lined by endothelium, have no valves, and their walls are devoid of muscular tissue. They drain blood from the brain and cranial bones. The transverse sinuses drain from the confluence of sinuses to the sigmoid sinuses, which ultimately connect to the internal jugular vein. Sigmoid sinus continues as internal jugular vein in posterolateral part of the jugular foramen (pars vascularis). The jugular foramen is hiatus located between lateral part of the occipital bone and petrous part of the temporal bone and is the main route of venous outflow from the skull and is characterized by laterality based on the predominance of one of the sides.

This study analyzed the size of jugular foramen, sigmoid sinus groove and transverse sinus in 30 individuals among Nepali population. The anatomy of these structures should be considered during dealing with pathological processes affecting JF and venous sinuses include intracranial meningiomas, paragangliomas (glomusjugulare, from the jugular ganglion of the vagus nerve), schwannomas, metastatic lesions and infiltrative inflammatory processes in surrounding structures such as the middle ear and sinus venous thrombosis.⁸

In the present study, the right-side jugular foramen was larger than the left in 56.6%. This accounts for the fact that the internal jugular vein passing through the right foramen might be larger than the left. Similar finding was supported by the study done by Thamke et al., Patel R et

Rijal et al

Study		Transverse		Sigmoid		Jugular	
		Right	Left	Right	Left	Right	Left
Our study	N	30	30	30	30	30	30
	Mean	6.16	3.93	10.71	8.25	5.87	4.31
	SD	1.11	1.57	5.87	2.29	1.32	1.26
Thamke et al	N	12	12				
	Mean	0.85	0.84	NA	NA	NA	NA
	SD	0.24	0.3				
Patel R et al	N	NA	NA	NA	NA	100	100
	Mean					16.5	
	SD					12.17	16 11
						NT A	
Shruti et al	N					NA	NA
	Mean	NA	NA	NA	NA	7.51	7.16
	SD					1.56	1.89
Jovanovic et al	N			-	-		
	Mean	NA	NA	7.78	6.55	NA	NA
	SD			1.48	1.15		

Table 3. Comparison of morphometry with other studies^{7,10,11,13}

al. and Shruti et al. in their study. 10,11,13 Embryological, the difference in size of the two internal jugular veins, when present, is already visible in the human embryo at the 23mm stage (8 weeks post-conception) and probably results from differences in the pattern of development of the right and left brachiocephalic veins.6In a study done by Shruti et al.¹¹ right jugular foramen was greater than left in 178 (71.2%), lesser than left in 52 (20.8%) while equal to left 20 (8%) patients. While in a study done by Patel et al.¹⁰ the size of the jugular foramen right sided dominance in 75%, left sided dominance in 23% and equal in 2% cases. In a cadaveric study done by Thamke et al.among 12 cadavers, the mean diameter of right transverse sinus was 8.5±2.4mm and left was 8.4±0.3mm contrary to our study where right transverse sinus was 6.16±1.11mm and left transverse sinus was 3.93±1.57mm (Table. 3).13

Alper et al.described about transverse sinus abnormalities - 20% aplasia and 39% hypoplasia of the left sinus, 6% hypoplasia and 4% aplasia of the right sinus and 31% symmetric sinuses. Our results also show 6.6%

hypoplastic and aplastic transverse sinuses were on the left side only. In a study done by Jovanović I et al.the mean diameter of right sigmoid sinus groove was 7.78±1.48mm and left was 6.55±1.15mm while in our study mean diameter of right sigmoid groove was 10.71±5.87 8.25±2.29mm with dominant right sigmoid sinus in 53.3% cases and equal to left side in 46.7% cases.⁷

Ekinci and Unur studied 70 skulls and found that in 61.4% of cases, the right jugular foramen was larger than the left. In 24.3% the left was larger while in 14.3% of cases, they were equal in size.³ In our study, 60%% of jugular foramen were dominant in right side, while equal size in 40% cases.

Similarly, in our study mean diameter of jugular foramen has statistically significant linear relationship with the diameter of the transverse sinus. Moreover, mean diameter of sigmoid sinus groove has statistically significant linear relationship with the diameter of the transverse sinus as well.

Conclusions:

Diameter of the transverse sinus has significant positive linear correlation with the sigmoid sinus groove and jugular foramen; this relationship could be considered in venous sinus related pathology.

References:

- Alper F, Kantarci M, Dane S, et al: Importance of anatomical asymmetries of transverse sinuses: An MR venographic study. Cerebrovasc Dis 18:236-239, 2004
- Bisaria KK: Anatomic variations of venous sinuses in the region of the torcularHerophili. J Neurosurg 62 (1):90-95, 1985
- 3. Ekinci N, Unur E: Macroscopic and morphometric investigation of the jugular foramen of the human skull. **J Anatomy 72:**525–529, 1997
- 4. Friedmann DR, Eubig J, McGill M, et al: Development of the jugular bulb: a radiologic study. **Otol Neurotol 32 (8):**1389-95 2011.
- 5. Hovelacque A:Osteologie. Paris.155-156, 1967
- 6. Idowu OE: The jugular foramen—A morphometric study: **Folia Morphol 63:**419–422, 2004
- Jovanovic I, Ugrenovic S, Stojanovic V, et al: Morphometric characteristics of jugular foramen and

- sigmoid sinus groove: Their possible connections with high jugular bulb presence. **Factauniversitatis** series: Medicine and Biology 16 (1):12-17, 2014
- Kanemoto Y, Ochiai C, Yoshimoto Y, et al: Primarily extracranial jugular foramen neurinoma manifesting with marked hemiatrophy of the tongue: case report. Surg Neurol 49 (5):534-537, 1998
- Mccormick MW, Bartels HG, Rodriguez A, et al: Anatomical Variations of the Transverse-Sigmoid Sinus Junction: Implications for Endovascular Treatment of Idiopathic Intracranial Hypertension. Anat Rec 299:1037–1042, 2016
- Patel R, Mehta CD: Morphometric study of Jugular Foramen at base of the skull in South Gujarat region.
 IOSR Journal of Dental and Medical Sciences 9:58-61, 2014
- Shruthi BN, Havaldar PP, Saheb SH, et al: Morphometric Study of Jugular Foramen. Int J Intg Med Sci 2 (10):164-166, 2015
- Standring S, Gray H, Ellis H, et al: Gray's anatomy: The anatomical basis of clinical practice. Edinburgh,
 Elsevier Churchill Livingstone 2008, pp 277-279
- Thamke S, Kalra S, Khandelwal A: Morphometric evaluation of dural venous sinuses: anatomical study with its implications in surgical interventions. J Morphol Sci 33 (2):83-89, 2016