Practice of treating Chronic Subdural Hematoma (cSDH) among Neurosurgeons in Nepal: A nationwide survey with literature review

Gopal Sedain¹, **Amit Bahadur Pradhanang**², **Binod Rajbhandari**³, **Mohan Raj Sharma**⁴, ^{1,2,3,4}Department of Neurosurgery, Tribhuvan University Teaching Hospital, Maharajgunj, Kathmandu, Nepal

Date of submission: 28th December 2022Date of acceptance: 13th February 2023Date of publication: 30th March 2023

Abstract

Objectives: To survey Nepali neurosurgeons regarding the practice of managing chronic subdural hematomas (cSDH).

Methods and Materials : A survey questionnaire was sent to all neurosurgeons practicing in Nepal from the database of the Nepalese Society of Neurosurgeons (NESON).

Results: 60% (50/84) responded to the questionnaire. There was variation in practice among neurosurgeons regarding the use of drain and the administration of antiepileptics. However, many concurred regarding postoperative computed tomography scan, size of the burr hole, and positioning after surgery.

Conclusion: For a common neurosurgical procedure like drainage of cSDH, scientific evidence keeps on changing. Based on the available evidence we need to change our practice for the best possible outcomes. For most of the variables studied, there is concordance with available scientific evidence among neurosurgeons regarding cSDH management in Nepal.

Key words: Burr hole, chronic subdural hematoma, trauma

Introduction

The incidence of Chronic Subdural Hematoma (cSDH) is steadily increasing as the population ages and more people are on anticoagulants. The overall incidence is estimated between 1.7 to 20.6 per 100,000 population.^{1,2}

Access this article online

Website: https://www.nepjol.info/index.php/NJN

DOI: https://doi.org/10.3126/njn.v20i1.50866

HOW TO CITE

Sedain G, Pradhanang AB, Rajbhandari B, Sharma MR. Practice of treating Chronic Subdural hematoma (cSDH) among Neurosurgeons in Nepal: A nationwide survey with literature review. NJNS. 2023;20(1):53-62.

Address for correspondence:

Amit Bahadur Pradhanang Assistant Professor, Department of Neurosurgery. TUTH E-mail: amitpradhanang@gmail.com Phone: 9869118844

Copyright © 2023 Nepalese Society of Neurosurgeons (NESON)

ISSN: 1813-1948 (Print), 1813-1956 (Online)

This work is licensed under a Creative Commons Attribution-Non Commercial 4.0 International License.

Materials and Methods

Online Questionnaires were distributed to the registered members of the Nepalese Society of Neurosurgeons (NESON), from April 4, 2020 to April 21,2020. Questionnaires were made using Survey Monkey https://www.surveymonkey.com/results/SM-FLQNNKCN7/ The questionnaire included information about the duration of practice of neurosurgery, the preferred method of treating cSDH using single or double burr holes or the use of twist drill or craniotomy, number of cases operated annually, size of burr hole made, placement of a drain, washing of subdural space, placement of head position after surgery, use of prophylactic anti-epileptic drugs (AEDs), perioperative antibiotic prophylaxis use and preference of postoperative computed tomography (CT) scan. Study was approved by the Institutional Review Board of Institute of Medicine, Maharajgunj, Kathmandu. Consent was regarded as implied by the answer to the questionnaire. Requirement of informed consent was waived because of the anonymous nature of the data. PubMed was searched to review the current literature regarding each question.

Results

A total of fifty registered neurosurgeons answered the questionnaire. Mean answering time was 12 hours. Majority of the surgeons had been practicing neurosurgery for 5 -10 years (42%). (Fig. 1)





Most of the surgeons (74%) preferred a single burr hole instead of double burr holes. None did twist drill craniostomy or mini craniotomy for evacuation of cSDH. (Fig.2)

The majority of the surgeons (40% + 40%) individually managed up to 50 cases annually. A few surgeons managed over 100 cases. (Fig 3). Most preferred the size of the burr hole about 2.5cm. (Fig 4)

About half of the surgeons (34% + 18%) placed some kind of drain intraoperatively, although the position of the drain differed. (Fig 5). All (100%) washed the subdural space with normal saline. (Fig 6)

Majority place the head of the patient flat postoperatively for up to 24 hours (46%) or up to 48 hours (44%). Only a few surgeons (6%) did not prefer placing the head flat postoperatively. (Fig 7)

Only a minority (20% + 10%) believed in administering post-operative prophylactic AEDs for some duration postoperatively. (Fig 8)

The majority (54%) gave perioperative antibiotics for up to 5 to 7 days. Only a few (18%) gave a single preoperative dose of antibiotics. (Fig 9). The majority (48%) did a post-operative CT only if the patient was symptomatic. (Fig 10)

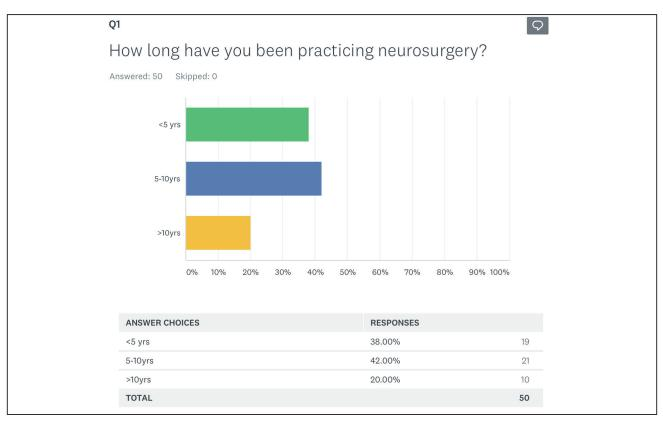

Figure 1

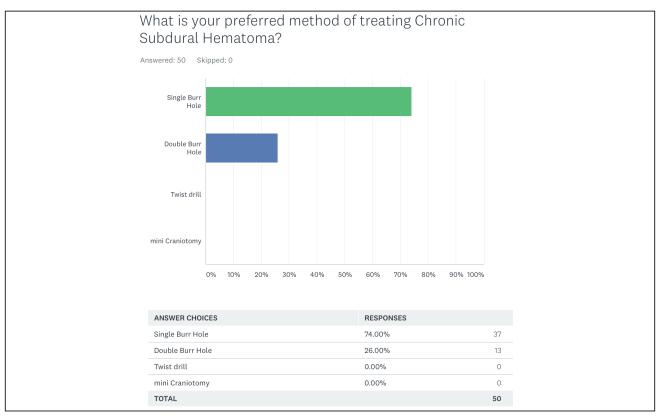

Practice of treating Chronic Subdural Hematoma (cSDH) among Neurosurgeons in Nepal: A nationwide ...

Figure 2

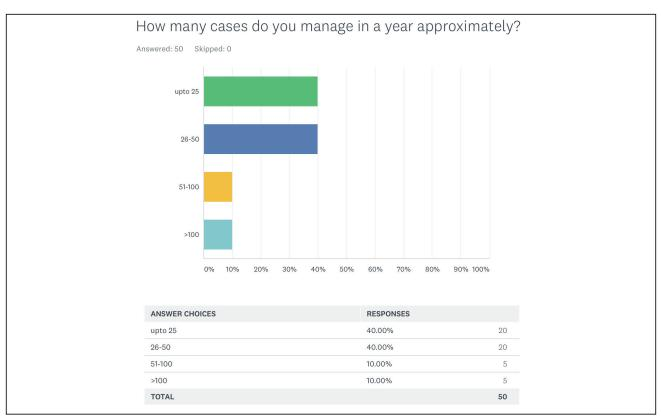

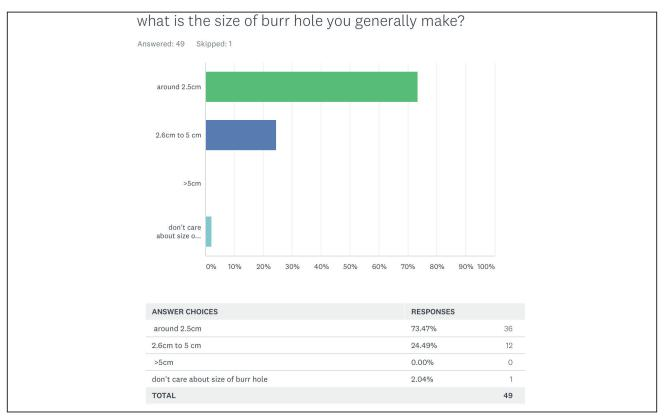

Figure 4

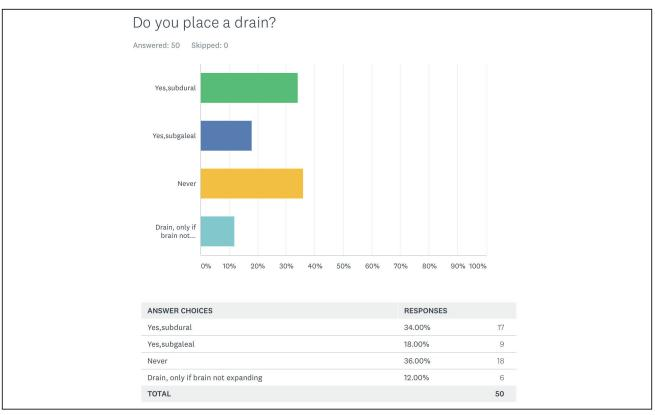

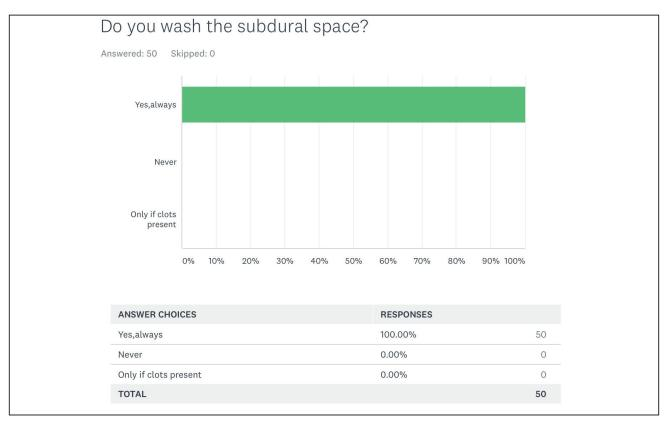

Practice of treating Chronic Subdural Hematoma (cSDH) among Neurosurgeons in Nepal: A nationwide ...

Figure 6

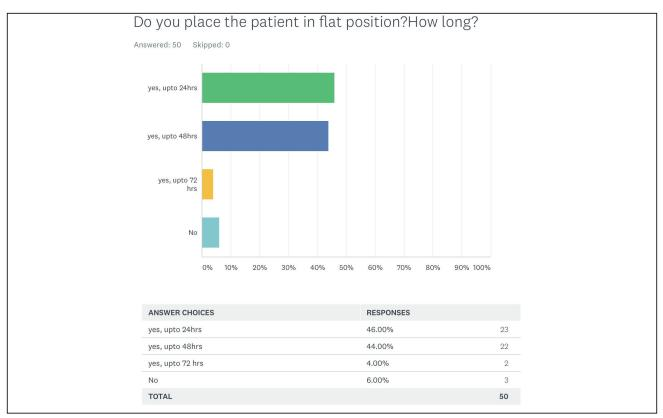

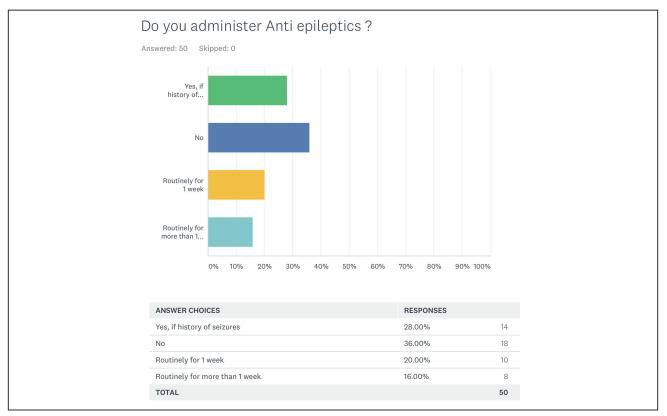



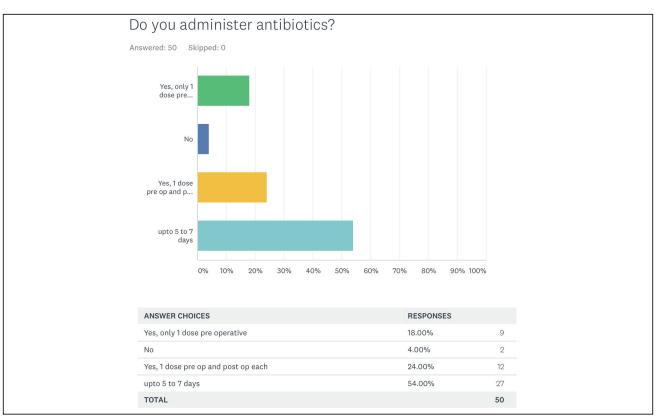

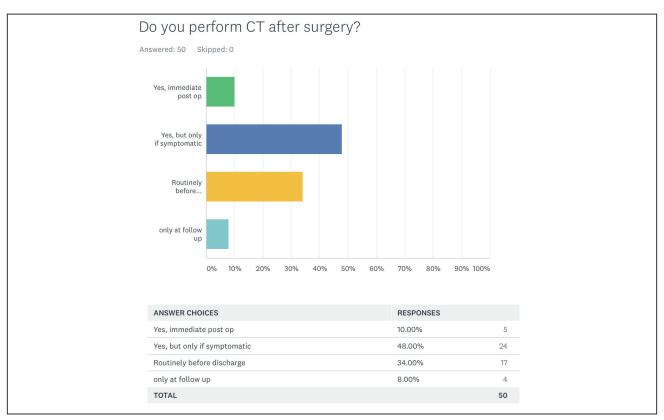

Practice of treating Chronic Subdural Hematoma (cSDH) among Neurosurgeons in Nepal: A nationwide ...

Figure 10

Discussion

There were 84 registered neurosurgeons catering to a population of 29 million people in Nepal at the time of the survey. Among the respondents, 20% had been practicing neurosurgery for more than 10 years. While young neurosurgeons (working for less than 5 years) constituted 38%, majority of them (42%) had been working for 5 to 10 years. Most respondents (80%) had a caseload of up to 50 cases annually. Few (10%) handled more than 100 cases every year.

Preferred surgical method

There is a lot of dilemma and variation regarding whether to use a single burr hole or make double burr holes instead. While making a single burr hole saves time and resources, the risk of recurrence due to inadequate drainage always remains. The majority of our colleagues (74%) preferred a single burr hole for draining the cSDH while others (26%) routinely used two burr holes. None of the surgeons have been currently using twist drill craniostomy or mini-craniotomy for the treatment.

A retrospective analysis of 267 patients managed by either single or double burr hole showed that recurrence rates were not significantly different (chi²; p>0.05).³ Another randomized control trial involving 254 patients, using single versus double burr hole drainage, showed that recurrence rate was not significant.⁴ A prospective cohort study comparing single versus double burr hole surgeries also showed that there was no difference in outcome (p=0.54).⁵ A meta-analysis including 12 studies, of which 3 were RCTs, showed that there were no significant difference in recurrence rate (odds ratio [OR], 1.28; 95% confidence interval [CI], 0.92-1.78; P=0.07), complication rate (OR, 0.74; 95% CI, 0.20-2.76; P=0.11) and morbidity (OR, 1.38; 95% CI, 0.55-3.46; P = 0.58) between single burr hole and double burr hole in the treatment of cSDH.⁶

Based on this literature, a single burr hole seems not to be inferior to double burr holes in terms of recurrence in managing cSDH. The majority of practice in Nepal seems concordant with the available evidence.

Size of Burr hole

A large group of neurosurgeons (73.47%) prefer a size of about 2.5cm for the burr hole while a few (2.04%) are not specific about the size.

No literature on the ideal size of a burr hole for the drainage of cSDH was found. The large size (≥ 2.5 cm) of the burr holes allows a wide incision of the dura under vision. This offers efficient evacuation of the CSDH and also helps in visualizing the bleeders from the deep surface of the dura and the subdural membranes, hence good control of bleeding points can be achieved. The potential disadvantage is often cosmetic, due to the large size of burr holes.

Though none of our respondents have performed mini craniotomies for cSDH, reports of low recurrence especially in cases with inner membrane identifiable on CT scans are there. In a series of 29 patients operated on in the USA, mini craniotomy (4 cm bone flap) with careful fenestration of the inner membrane yielded excellent results with no recurrence.⁷

Placement of Drain

Most (52%) prefer some kind of drain placement intraoperatively either subdural (34%) or sub-periosteal (18%) however a significant group (36%) never place a drain.

A randomized controlled trial comparing the use of drains versus no drains after burr hole evacuation of cSDH, showed that it was safe and associated with reduced recurrence and mortality at 6 months.⁸ Recurrence occurred in ten of 108 (9.3%) patients with drain, and 26 of 107 (24%) without (p=0.003; 95% CI 0.14-0.70). Another randomized control trial comparing subdural vs sub-periosteal drain placement showed that sub-periosteal drain placement led to a lower recurrence rate, fewer surgical infections, and lower drain misplacement rates.⁹

The placement of drains seems to be evidence-based and practiced by the majority in Nepal.

Irrigation of the subdural space

All of the surgeons wash the subdural space using 0.9% saline (normal saline). However, there are conflicting reports on the use of irrigation.

One study from China showed no significant difference in recurrence between the irrigation and no irrigation group but had more pneumocephalus in the irrigation group.¹⁰Aoki et al., in their study found that intraoperative irrigation significantly reduced the recurrence rate (from 29.2 to 6.7%), but the use of irrigation had no impact on morbidity or mortality.¹¹There is an ongoing multicenter randomized FINISH Trial (Finnish study of intraoperative irrigation versus drain alone after the evacuation of chronic subdural hematoma) to look into the effect of irrigation in CSDH.¹²

A meta-analysis of different irrigation fluids showed artificial cerebrospinal fluid (CSF) irrigation significantly reduced recurrence when compared with normal saline as the composition of artificial CSF is similar to that of human CSF. ¹³

In a recent randomized control trial study from Sweden, irrigation by the fluid at body temperature was better than fluid at room temperature in terms of recurrence. There were 16 of 264 recurrences (6%) requiring re-surgery in the body temperature group whereas 39 of 277 recurrences (14%) needed reoperation in the room temperature group. (odds ratio,2.56;95%CI; P<0.01)¹⁴

Head position post-operative

Most place the patient's head flat for up to 24 hours (46%) or up to 48 hours (44%). Only a few (6%) do not agree to put the patient flat post-operative.

A prospective study enrolling 84 consecutive patients, allocated to either a supine position for 3 days or head elevated to 30 to 40 degrees for the same duration after burr hole drainage using a closed drainage system for cSDH showed that head elevated position was associated with a significant increase in the incidence of recurrence (P = 0.02) with no significant increase in post-operative complications like atelectasis (P = 0.41) or pneumonia (P = 0.72).¹⁵ However, a meta-analysis including 4 controlled studies comparing the frequency of symptomatic recurrences 0.51 ([95% CI: 0.22-1.16]; P=.11), reoperations 1.07 ([95% CI: 0.42-2.69]; P=.89) or medical complications 1.15 ([95% CI: 0.7-1.91]; P=.58) among patients who were maintained in a head flat versus head elevated position post-operative after burr hole drainage did not show any significant differences.¹⁶ In a prospective randomized study, post-operative bed elevation was not associated with increased recurrence. Moreover, it is advantageous to reduce post-operative complications including atelectasis and pressure sores.¹⁷

Post-operative Anti-epileptic drugs (AEDs)

The use of post-operative prophylactic AEDs is controversial. The overall incidence of postoperative seizures varies widely from 2.2% to 13.6%.¹⁸⁻²² A study from Nepal showed an overall incidence of 5.7%.²³

Majority of the surgeons (64%) in this survey did not use post-operative prophylactic AEDs. Few routinely use the drugs for one week postoperatively (20%) and more than 1 week postoperatively (16%).

A retrospective study on surgically treated patients with cSDH showed an effective reduction of seizures by using prophylactic phenytoin (OR 0.1, 95% CI 0.0-0.4, p = 0.0002); however, the benefit in terms of outcome is not precisely described.²⁴ In contrast, a retrospective study showed no benefit in patients treated prophylactically with AEDs (OR 1.3, 95% CI 0.4–3.9, p = ns). ²⁵ A Cochrane database review conducted in 2013, concluded that there were no randomized controlled trials to formally recommend the use of prophylactic AEDs in patients with cSDH. ²⁶ A retrospective chart review including 220 patients showed that the incidence of postoperative seizures was low (2.3%) and advised against the usage of routine AED prophylaxis if other risk factors for seizure did not exist.²⁷ Our randomized control trial itself, did not show any significant difference in seizure frequency related to the prophylactic administration of AEDs (p=0.26).²³

Post-operative antibiotics

The majority (54%) use perioperative antibiotic prophylaxis for 5 to 7 days postoperatively. While only 4% do not use any perioperative antibiotics or only 1 dose preoperative (18%). This finding is in contrast with the international guidelines like the Scottish Intercollegiate Guidelines Network (SIGN 104) which advocates for the use of a single dose of preoperative antibiotic for clean neurosurgical procedure.²⁸ Even in conditions where a subgaleal or a subdural drain is placed postoperatively, it has been observed that stopping prolonged antibiotics did not increase the surgical site infection rate.²⁹

In view of rising antibiotics resistance and costs incurred, it seems prudent.

Post-operative imaging

A significant number of surgeons routinely perform post-operative CT either immediately (10%) or before discharge (34%). However, the majority do not follow the practice unless symptomatic (48%) or only at follow-up (8%).

In a study comparing routine post-operative CT scans versus no routine CT scan, there was no significant help from routine scans as all those who needed reoperations had a clinical decline beforehand. ³⁰

Conclusion

cSDH is a common neurosurgical problem with surgical treatment performed in most centers. However, the practice patterns differ in various centers and individual surgeons. As far as possible, it is better to generate scientific evidence and follow them accordingly for the benefit of patients.

References

- Rauhala M, Helén P, Huhtala H, Heikkilä P, Iverson GL, Niskakangas T, Öhman J, Luoto TM. Chronic subdural hematoma-incidence, complications, and financial impact. *Acta Neurochir (Wien)*. 2020 Sep;162(9):2033-2043. doi: 10.1007/s00701-020-04398-3.
- Feghali J, Yang W, Huang J. Updates in Chronic Subdural Hematoma: Epidemiology, Etiology, Pathogenesis, Treatment, and Outcome. *World Neurosurg*. 2020 Sep; 141:339-345. doi: 10.1016/j. wneu.2020.06.140.
- Kansal R, Nadkarni T, Goel A. Single versus double burr hole drainage of chronic subdural hematomas. A study of 267 cases. *J Clin Neurosci*. 2010 Apr;17(4):428-9. doi: 10.1016/j.jocn.2009.07.109.
- 4. Nayil K, Altaf R, Shoaib Y, Wani A, Laharwal M, Zahoor A. Chronic subdural hematomas: single or

double burr hole-results of a randomized study. *Turk Neurosurg.* 2014;24(2):246-8. doi: 10.5137/1019-5149.

- Khan HU, Atif K, Boghsani GT. Single versus double burr-hole drainage for chronic subdural hematoma: A study of relevant prognostic factors conducted in Pakistan. *Pak J Med Sci.* 2019 Jul-Aug;35(4):963-968. doi: 10.12669/pjms.35.4.543.
- Wan Y, Xie D, Xue Z, Xie J, Song Z, Wang Y, Yang S. Single Versus Double Burr Hole Craniostomy in Surgical Treatment of Chronic Subdural Hematoma: A Meta-Analysis. *World Neurosurg*. 2019 Nov;131:e149-e154. doi: 10.1016/j. wneu.2019.07.097.
- Chen JW, Xu JC, Malkasian D, Perez-Rosendahl MA, Tran DK. The Mini-Craniotomy for cSDH Revisited: New Perspectives. *Front Neurol.* 2021 May 6;12:660885. doi: 10.3389/fneur.2021.660885.
- Santarius T, Kirkpatrick PJ, Ganesan D, Chia HL, Jalloh I, Smielewski P, Richards HK, Marcus H, Parker RA, Price SJ, Kirollos RW, Pickard JD, Hutchinson PJ. Use of drains versus no drains after burr-hole evacuation of chronic subdural haematoma: a randomised controlled trial. *Lancet*. 2009 Sep 26;374(9695):1067-73. doi: 10.1016/ S0140-6736(09)61115-6.
- Soleman J, Lutz K, Schaedelin S, Kamenova M, Guzman R, Mariani L, Fandino J. Subperiosteal vs Subdural Drain After Burr-Hole Drainage of Chronic Subdural Hematoma: A Randomized Clinical Trial (cSDH-Drain-Trial). *Neurosurgery*. 2019 Nov 1;85(5):E825-E834. doi: 10.1093/neuros/nyz095.
- Wang QP, Yuan Y, Guan JW, Jiang XB. A comparative study of irrigation versus no irrigation during burr hole craniostomy to treat chronic subdural hematoma. *BMC Surg.* 2017 Sep 11;17(1):99. doi: 10.1186/ s12893-017-0295-x.
- Aoki N. Subdural tapping and irrigation for the treatment of chronic subdural hematoma in adults. *Neurosurgery*. 1984 May;14(5):545-8. doi: 10.1227/00006123-198405000-00003.
- Tommiska P, Raj R, Schwartz C, Kivisaari R, Luostarinen T, Satopää J, Taimela S, Järvinen T, Ranstam J, Frantzen J, Posti J, Luoto TM, Leinonen V, Tetri S, Koivisto T, Lönnrot K. Finnish study of intraoperative irrigation versus drain alone after evacuation of chronic subdural haematoma (FINISH): a study protocol for a multicentre randomised controlled trial. *BMJ Open.* 2020 Jun 21;10(6): e038275. doi: 10.1136/bmjopen-2020-038275.
- Adachi A, Higuchi Y, Fujikawa A, Machida T, Sueyoshi S, Harigaya K, Ono J, Saeki N. Risk factors in chronic subdural hematoma: comparison of irrigation with artificial cerebrospinal fluid

and normal saline in a cohort analysis. *PLoS One*. 2014 Aug 4;9(8):e103703. doi: 10.1371/journal. pone.0103703.

- 14. Bartley A, Bartek J Jr, Jakola AS, Sundblom J, Fält M, Förander P, Marklund N, Tisell M. Effect of Irrigation Fluid Temperature on Recurrence in the Evacuation of Chronic Subdural Hematoma: A Randomized Clinical Trial. *JAMA Neurol.* 2022 Nov 21. doi: 10.1001/jamaneurol.2022.4133.
- 15. Abouzari M, Rashidi A, Rezaii J, Esfandiari K, Asadollahi M, Aleali H, Abdollahzadeh M. The role of postoperative patient posture in the recurrence of traumatic chronic subdural hematoma after burr-hole surgery. *Neurosurgery*. 2007 Oct;61(4):794-7; discussion 797. doi: 10.1227/01. NEU.0000298908.94129.67.
- Alcalá-Cerra G, Moscote-Salazar LR, Paternina-Caicedo Á, Gutiérrez-Paternina JJ, Niño-Hernández LM, Sabogal-Barrios R. [Postoperative bed header position after burr-hole drainage of chronic subdural haematoma: systematic review and meta-analysis of randomised controlled trials]. *Neurocirugia (Astur)*. 2014 May-Jun;25(3):99-107. Spanish. doi: 10.1016/j. neucir.2013.11.002.
- Nakajima H, Yasui T, Nishikawa M, Kishi H, Kan M. The role of postoperative patient posture in the recurrence of chronic subdural hematoma: a prospective randomized trial. *Surg Neurol.* 2002 Dec;58(6):385-7; discussion 387. doi: 10.1016/s0090-3019(02)00921-7.
- Zumofen D, Regli L, Levivier M, Krayenbühl N. Chronic subdural hematomas treated by burr hole trepanation and a subperiostal drainage system. *Neurosurgery*. 2009 Jun;64(6):1116-21; discussion 1121-2. doi: 10.1227/01.NEU.0000345633.45961. BB. PMID: 19487891.
- Rohde V, Graf G, Hassler W. Complications of burrhole craniostomy and closed-system drainage for chronic subdural hematomas: a retrospective analysis of 376 patients. *Neurosurg Rev.* 2002 Mar;25(1-2):89-94. doi: 10.1007/s101430100182. PMID: 11954771.
- Lin X. Comparing twist-drill drainage with burr hole drainage for chronic subdural hematoma. *Chin J Traumatol.* 2011 Jun 1;14(3):170-3. PMID: 21635805.
- 21. Smely C, Madlinger A, Scheremet R. Chronic subdural haematoma--a comparison of two different treatment modalities. *Acta Neurochir (Wien)*.

1997;139(9):818-25, discussion 825-6. doi: 10.1007/ BF01411399. PMID: 9351986.

- Wang K, Chen D, Cao X, Gao L. A Prospective Comparative Study of Twist Drill Craniostomy Versus Burr Hole Craniostomy in Patients with Chronic Subdural Hematoma. *Turk Neurosurg*. 2017;27(1):60-65. doi: 10.5137/1019-5149. JTN.14519-15.1. PMID: 27593747.
- 23. Pradhanang AB, Sedain G, Shilpakar SK, Sharma MR. Prophylactic Use of Antiepileptic Drug (Phenytoin) in Preventing Early Postoperative Seizure in Patients with Chronic Subdural Hematoma: A Randomized Control Trial. *Indian Journal of Neurosurgery*. 2019;08(03):168-78.
- Sabo RA, Hanigan WC, Aldag JC. Chronic subdural hematomas and seizures: the role of prophylactic anticonvulsive medication. *Surg Neurol.* 1995 Jun;43(6):579-82. doi: 10.1016/0090-3019(95)00155-7. PMID: 7482238.
- Rubin G, Rappaport ZH. Epilepsy in chronic subdural haematoma. *Acta Neurochir (Wien)*. 1993;123(1-2):39-42. doi: 10.1007/BF01476283. PMID: 8213276.
- Ratilal BO, Pappamikail L, Costa J, Sampaio C. Anticonvulsants for preventing seizures in patients with chronic subdural haematoma. *Cochrane Database Syst Rev.* 2013 Jun 6;2013(6):CD004893. doi: 10.1002/14651858.CD004893.pub3. PMID: 23744552; PMCID: PMC7388908.
- Flores G, Vicenty JC, Pastrana EA. Post-operative seizures after burr hole evacuation of chronic subdural hematomas: is prophylactic anti-epileptic medication needed? *Acta Neurochir (Wien)*. 2017 Nov;159(11):2033-2036. doi: 10.1007/s00701-017-3298-6. Epub 2017 Aug 15. PMID: 28808801.
- Scottish Intercollegiate Guidelines Network (SIGN). Antibiotic prophylaxis in surgery. Edinburgh: SIGN; 2008. (SIGN publication no.104). [July 2008]. URL: http://www.sign.ac.uk
- Lewis A, Sen R, Hill T. C., James H, Lin J, Bhamra H, Martirosyan N, Pacione D. Antibiotic prophylaxis for subdural and subgaleal drains. *J Neurosurg*. 2017 Mar 126(3):908–912. doi: 10.3171/2016.4.JNS16275.
- Hulsbergen AFC, Yan SC, Stopa BM, DiRisio A, Senders JT, van Essen MJ, van der Burgt SME, Smith TR, Gormley WB, Broekman MLD. International practice variation in postoperative imaging of chronic subdural hematoma patients. *J Neurosurg*. 2018 Dec 21;131(6):1912-1919. doi: 10.3171/2018.8. JNS181767. PMID: 30579282.