Clinical profile of endometrial histopathological patterns in Abnormal Uterine Bleeding

Sapna Chauhan, Krishnapriya Radhakrishnan

Department of Obstetrics and Gynecology, K S Hegde Medical Academy, Mangaluru, Karnataka, India

Received: March 10, 2020 Accepted: May 5, 2020

ABSTRACT

Aims: To study the association of clinical profile of patients with Abnormal Uterine Bleeding with the different endometrial histopathological patterns

Methods: A retrospective cross-sectional study was done in the department of Obstetrics and Gynaecology at a hospital in Karnataka, India from January 2017 to January 2019. Medical records were reviewed for all the cases of abnormal uterine bleeding who underwent endometrial biopsy.

Results: There were 148 records of endometrial biopsies; >55% were in 41-50 years age group; 28% had postmenopausal bleeding; and 28% presented with menorrhagia. Menorrhagia and menometrorrhagia were equally common under 50 years of age. The various physiological patterns of endometrium (proliferative, secretory & menstruating endometrium) were noted in more than half the cases (51%). Proliferative endometrium was in 37%, followed by hyperplasia without atypia in 22% and only 3% showed malignancy; all of whom were in the postmenopausal group. Even in women with post menopausal bleeding, proliferative pattern was the commonest (33%), followed by atrophic endometrium and malignancy. Atypical hyperplasia was found to be most commonly associated with post menopausal bleeding.

Conclusions: Both physiological and non physiological endometrial patterns were seen almost equally among the AUB cases. The knowledge of endometrial pattern in a case of AUB helps to decide a plan of management. Endometrial sampling plays a very important role in management of AUB, especially in the age group of more than 40 yrs; i.e, the peri and post-menopausal age groups, where incidence of malignant or pre malignant conditions was noted to be the highest.

Key words: abnormal uterine bleeding, endometrial cancer, endometrial sampling, hyperplasia

Citation: Chauhan S, Radhakrishnan K. Clinical profile of endometrial histopathological patterns in Abnormal Uterine Bleeding. Nep J Obstet Gynecol. 2020;15(30):50–54. DOI: 10.3126/njog.v15i1.29341

INTRODUCTION

Abnormal uterine bleeding (AUB) is defined as bleeding from the uterine corpus that is abnormal in regularity, volume, frequency or duration and occurs in the absence of pregnancy. AUB is the most common reason for gynaecological referrals. The prevalence varies in each country and is reported to occur in about 9-14% of women. The PALM-COEIN classification, introduced in 2011 by the International Federation of Gynaecology and Obstetrics (FIGO) standardizes the classification and nomenclature of AUB. As it specifies the characteristics of normal and abnormal limits of menstruation, it helps

in standardization in the management of AUB. Endometrial carcinoma is the one of the commonest gynaecological malignancies and its precursor, endometrial hyperplasia, usually presents with AUB.⁵ Endometrial hyperplasia is estimated to have at least three times higher incidence than endometrial cancer and hence if detected early, we can prevent many women from developing endometrial carcinoma.⁶ Endometrial sampling, an important tool in the evaluation of AUB, has been recommended by FOGSI³ in age >40 years; and even at <40 years if there is high risk for developing endometrial cancer such as irregular bleeding, obesity associated with hypertension, diabetes, PCOS, endometrial thickness

CORRESPONDENCE

Dr Krishnapriya Radhakrishnan Department of Obstetrics and Gynecology, K S Hegde Medical Academy, Mangaluru, Karnataka, India Email: kpriya252003@yahoo.co.in; Mobile: +91-9008416076 >12 mm, HNPCC, significant family history of malignancy, tamoxifen usage, AUB not responding to medical treatment. Though transvaginal ultrasound aids in suspecting endometrial hyperplasia, the diagnosis requires histological examination of the endometrial tissue. Hysteroscopy combined with guided biopsy is more accurate than dilatation and curettage. ^{5,7} This study aims to find out the clinical and histopathological profile of patients with AUB.

METHODS

This is a retrospective study of medical records of all cases of abnormal uterine bleeding with endometrial biopsies in two years from January 2017 to January 2019 at Department of Obstetrics and Gynecology of K S Hegde Medical Academy, Mangaluru, Karnataka, India. Women with pregnancy complications were excluded from the study. Descriptive analysis was performed.

RESULTS

There were 148 women who underwent endometrial biopsy for AUB. The most common menstrual complaints for which endometrial sampling was performed included post menopausal bleeding (28%), menorrhagia (28%) and irregular and heavy menstrual bleeding (26%) [Figure-1].

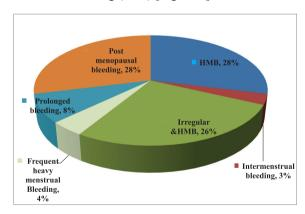

Figure-1: Menstrual complaints in the study population (n=148)

Maximum patients for whom endometrial sampling was done were in the 41-50 yrs age group. Only two patients were subjected to sampling in the < 30 yrs age group [Figure-2].

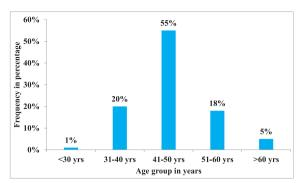

Figure-2: Age distribution of the study population (n=148)

Half of samples had normal pattern of endometrium like menstrual, proliferative and secretary; and only 3% had malignant pathology and they were all in postmenopausal age group [Figure-3].

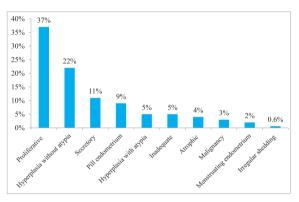

Figure-3: Histopathological pattern of endometrial biopsies (n=148)

In all the age groups (except >60 yrs), the commonest pattern was proliferative endometrium [Figure-4].

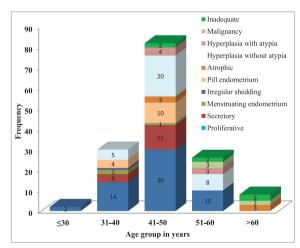

Figure-4: Endometrial pattern by age group

Menorrhagia and metrorrhagia were equally distributed at <30 years of age; and these were the

commonest indications of biopsy under 50 years of age [Figure-5].

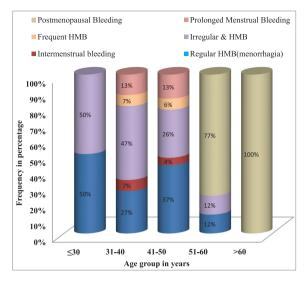

Figure-5: Bleeding pattern by age group

In the present study, among patients with menorrhagia/ heavy menstrual bleeding with regular cycles, functional endometrium was noted to be the commonest pattern - proliferative pattern was seen in 38% cases and secretory in 24% cases. In patients with irregular cycles with heavy menstrual bleeding, proliferative endometrium was the commonest pattern, seen in 49% cases followed by endometrial hyperplasia without atypia seen in 23% cases. In women who presented with post menopausal bleeding, 'proliferative endometrium' was noted to be the most common pattern (33%) followed by 'hyperplasia without atypia' (19%) and 12% each were malignancy and atrophic endometrium. All cases of malginancy had presented with post menopausal bleeding [Table-1].

Table-1: Endometrial histopathology in different clinical bleeding patterns

Histopathology Bleeding Pattern	Proliferative	Secretory	Menstruating endometrium	Irregular shedding	Pill endometrium	Atrophic	Hyperplasia without atypia	Hyperplasia with atypia	Malignancy	Inadequate	Σ
Regular & HMB	38%	24%	-	-	17%	-	14%	5%	-	2%	100%
Intermenstrual bleeding	40%	-	-	-	-	-	40%	20%	-	-	100%
Irregular & HMB	49%	8%	8%		10%	3%	23%	-	-	-	100%
Frequent menstrual bleeding	43%	14%	-	-	-	-	43%	-	-	-	100%
Prolonged menstrual bleeding	15%	8%		8%	23%		38%	8%	-	-	100%
Post menopausal bleeding	33%	2%	-	-	-	12%	19%	7%	12%	-	100%

Maximum patients (63%) had a parity score of 2 and above. Though nulliparity is considered a risk factor for endometrial hyperplasia/malignancy, all five malignancy cases were mutiparous women probably because the number of nulliparous women in the study were less [Table-2].

Table-2: Endometrial histopathology by parity

Histopathology	Para -0	Para -1	Para -2	Para ≥3
Proliferative	4	6	23	23
Secretory	-	2	8	6
Menstruating endometrium	-	-	1	2
Irregular shedding	-	-	1	-
Pill endometrium	-	3	7	4

Histopathology	Para -0	Para -1	Para -2	Para ≥3
Atrophic	-	-	2	4
Hyperplasia without atypia	4	5	17	7
Hyperplasia with atypia	1	1	1	4
Malignancy	-	-	1	4
Inadequate	1	1	2	3

Only 77 (52%) patients underwent hysteroscopy at the time of endometrial sampling. Fifteen cases also underwent polypectomy at the time of endometrial sampling of which seven were associated with proliferative endometrium, three cases with 'endometrial hyperplasia without atypia', two with 'endometrial hyperplasia with atypia' cases and one

case each with malignancy, secretory endometrium and pill endometrium

In patients with post menopausal bleeding, endometrial thickness (ET) varied from 4 mm to 40 mm. Since the endometrial thickness was not documented in some of the cases, we could not study the association of ET with the different histological patterns. All the 5 cases of AUB diagnosed with endometrial malignancy presented with post menopausal bleeding and had ET of more than 10 mm

DISCUSSION

The incidence of endometrial pathologies like hyperplasia and malignancy was found to be a little higher in our study than other recently conducted similar studies.8-14

Junu Devi et al⁸ found much more atrophic cases than this study in 500 cases; Alpana Singh et al⁹ found similar findings except higher cases having secretory endometrium in 300 cases; Gon S et al¹⁰ reported more atrophic endometrium like Junu Devi et al⁸ in 156 cases; Rawat et al¹¹ reported 50% having physiological change and less hyperplasia in 206 cases; Sajeetha et al¹² reported similar findings except lower number of proliferative endometrium in 217 cases; Bindroo S et al¹³ found more secretory phase endometrium, more than 70% as physiological changes and malignancy was less in 250 cases; Neha Batra et al¹⁴ reported less number of hyperplasia in 200 cases [Table-3].

Table 3- Comparison of endometrial patterns in various studies

Endometrial pattern	Present study (N=148)	Junu devi et al ^{8*} 2014 (N=500)	Alpana singh et al ⁹ 2016 (N=300)	Gon S et al ¹⁰ 2016 (N=156)	Rawat et al ¹¹ 2016 (N=206)	Sajitha et al ¹² 2017 (N=217)	Bindroo S et al ¹³ 2018 (N=250)	Neha Batra et al ¹⁴ (N=200)
Proliferative	37.8 %	25.4%	37%	15.3%	29.4%	12.2%	37.2%	30%
Secretory	10.8%	4.6%	30%	33%	19.9%	16.7%	34%	15%
Hyperplasia	26.7%	18.8%	22.6%	5.7%	6.1%	25%	16%	8%
Atrophic	4%	36.2%	3%	16%	4.2%	5.12%	7.2%	3.5%
Malignancy	3.3%	0.6%	1%	4.4%	0.98%	6.3%	0.8%	1.5%

^{*}Study done in 40-60 yrs age group

As a presentation this study found less number of menorrhagia than other studies^{8,9,10,13}; metrorrhagia was almost similar to the studies^{9,10,13} except the study done by Alpana singh et al⁹ our study^{8,9,10,13} had lower incidence of polymenorrhoea; but postmenopausal bleeding was much higher [Table-4].

Table-4: Comparison of menstrual complaints in various studies

Complaints	Present study (N=148)	Junu devi et al ⁸	Alpana singh et al 9	Gon S et al 10	Bindroo S et al ¹³
Menorrhagia	28%	68.8%	42%	42.9%	51%
Metrorhagia/ menometrorhagia	29%	20.39%	15.2%	32.6%	19%
polymenorrhea	4%	6.65%	15%	8.9%	11%
Post menopausal bleeding	28%	2.15%	8.6%	15.3%	13.6%

Younger age group (less than 30 years) was far less than the study of Rawat et al ¹¹ and Bindroo S et al ¹³, and age over 50 was more in comparison to the studies done by Alpana singh et al ⁹, Rawat et al ¹¹ and Bindroo S et al ¹³ but Junu devi et al ⁸ had taken all cases over 40 years of age [Table-5].

Table-5: Comparison of age groups in various studies

Age group	Present study (N=148)	Junu devi et al ⁸	Alpana singh et al ⁹	Rawat et al ¹¹	Bindroo S et al ¹³
<30	1.3%		5.3%	35.2%	13.2%
31-40	20.2%		36.3%	21.8%	30.4%
41-50	55.4%		48.6%	35.9%	43.2%
>50	22.9%	100%	9.6%	6.8%	13.2%

Parity distribution of study cases was proportional to the study done by Alpana singh et al⁹ but more than 50% were of three or more parity in the study of Bindroo S et al¹³ [Table-6].

Table-6: Comparison of parity in various studies

Parity	Present study (N=148)	Alpana singh et al ⁹	Bindroo S et al ¹³
0	6.7%	8%	7.6%
1	12.1%	17.6 %	
2	42.5%	35.3%%	14.8%
≥3	38.5%	39%	>50%

In the present study, the incidence of pathological causes of AUB (hyperplasia and malignancy) was 30%, slightly higher than the other studies, indicating the significance of endometrial sampling in our population. Endometrial sampling is required to ensure that malignancies and pre malignant conditions

are picked up early, especially in the age group of more than 40 years to improve the patient's outcome. We have also studied the association of the different endometrial patterns with age, menstrual complaints & parity. Patients with post menopausal bleeding and irregular cycles were found to be more commonly associated have significant endometrial pathologies

CONCLUSIONS

The incidence of endometrial pathologies like hyperplasia and malignancy was found to be a little higher. Menorrhagia and metrorrhagia were the main indications of biopsy under 50 years of age. The maximum cases of hyperplasia were seen in post menopausal bleeding and all malignant cases were in this age group.

REFERENCES

- Munro MG, Critchley HO, Broder MS, Fraser IS. FIGO classification system (PALM-COEIN) for causes of abnormal uterine bleeding in nongravid women of reproductive age. FIGO Working Group on Menstrual Disorders. Int J Gynaecol Obstet. 2011;113:3-13.
- H van Dongen, CD de Kroon, CE Jacobi, JB Trimbos, FW Jansena. Diagnostic hysteroscopy in abnormal uterine bleeding: a systematic review and meta-analysis. BJOG. 2007:114:664–75
- FOGSI. Management guidelines of Abnormal Uterine Bleeding in reproductive period- evidence based good clinical practice recommendations for Indian women. 2016.
- Diagnosis of abnormal uterine bleeding in reproductiveaged women. Practice Bulletin No. 128. American College of Obstetricians and Gynecologists. Obstet Gynecol. 2012;120:197–206.
- RCOG Green top guideline no. 67, management of endometrial hyperplasia. 2016.
- Reed SD, Newton KM, Clinton WL, Epplein M, Garcia R, Allison K, et al. Incidence of endometrial hyperplasia. Am J Obstet Gynecol. 2009;200:678:1-6.
- Gimpelson RJ, Rappold HO. A comparative study between panoramic hysteroscopy with directed biopsies and dilatation and curettage -A review of 276 cases. Am J Obstet Gynecol. 1988;158 (3 Pt 1):489-92.

- Junu Devi, Aziz N. Study of histopathological pattern of endometrium in abnormal uterine bleeding in the age group 40-60 years –a study of 500 cases. Int J Med Sci Clinical Inventions. 2014;1(10):579-85.
- Alpana Singh, P.V. Ramana Bai. Study of histopathological pattern of endometrium in abnormal uterine bleeding and its management. Int J Reprod Contracep Obstet Gynecol. 2016;5(2):432-6.
- Gon S, Tamalika K, Mallick D, Ghosh G. A study on histopathological patterns of endometrium in different types of abnormal uterine bleeding among periand postmenopausal women. J Dent Med Sci. 2016;15(9):106-11.
- Rawat K, Rawat N, Mathur N, Mathur M. Histopathological study of endometrium in abnormal uterine bleeding. Am Int J Res Formal Applied Nat Sci. 2017;19(1):18-20.
- 12. Sajeetha KR, Anuradha M. Endometrial patterns in abnormal uterine bleeding: a retrospective study. Int J Reprod Contracep Obstet Gynecol. 2017;6(11):4966-70.
- Simridhi Bindroo, Monika Garg, Tajinder Kaur. Histopathological spectrum of endometrium in abnormal uterine bleeding. Int J Reprod Contracept Obstet Gynecol. 2018;7(9):3633-7
- Neha Batra N, Chaudhari S, Hatwal D. Histopathological variations in endometrial biopsies. Int J Med Health Res. 2019;5(1):229-32.