# Biloma: An Unusual Complication in a Patient with Calculus Cholecystitis

## Sharma P<sup>1</sup> Neupane P<sup>2</sup> Poudel R<sup>1</sup>

<sup>1</sup>Department of Radiology and Imaging, Manipal Teaching Hospital, Pokhara, Nepal <sup>2</sup>Department of Radiology and Imaging, Lumbini Medical college, Nepal

Received: October 25, 2018 Accepted: November 20, 2018 Published: December 30, 2018

#### Cite this paper:

Sharma P, Neupane P, Poudel R. Biloma: An unusual complication in a patient with calculus cholecystitis. *Nepalese Journal of Radiology* 2018;8(12):40-42. https://doi.org/10.3126/njr.v8i2.22986

## **ABSTRACT**

A biloma is an encapsulated collection of bile located in the abdomen. It usually occurs spontaneously or can be secondary to traumatic injury (hepatobiliary surgery) and in rare condition it can occur as complication of cholecystitis and cholangiocarcinoma. The diagnosis can be suggested on the basis of patient's medical history, clinical symptoms and imaging findings but final definitive diagnosis can only be made by aspiration of the content and biochemical analysis. We here report a case of 62 years male patient admitted with acute abdominal pain in the right hypochondrium caused by a spontaneous biloma. We discuss the role of the various diagnostic imaging techniques, particularly which of ultrasound and CT. The biloma was identified on computed tomography in this case.

Key words: Abdominal pain; Bile; Computed Tomography

#### INTRODUCTION

Biloma is defined as a bile collection, either encapsulated or not, outside the biliary tree, with intra- or extrahepatic location, generally of iatrogenic nature or resulting from abdominal trauma.<sup>1,2</sup> The word "biloma" was first utilized by Gould & Patel<sup>3</sup> in 1979, but there are descriptions of such an entity since the century XIX.4 Spontaneous rupture of the biliary tree is rarely observed, sometimes being associated with choledocolithiasis.<sup>1,5</sup> The detergent activity of bile acids provokes chronic inflammation that, on its turn, causes adhesions, leading to a possible loculated appearance of the collection.<sup>2</sup> Clinically, abdominal pain, distention, peritonitis, jaundice and, in more severe cases, sepsis, may occur.<sup>1,2,5,6</sup> The mean time between symptoms onset and the diagnosis is one to two weeks.<sup>2</sup> Considering the rarity of such condition, the authors describe the present case and review this clinical entity.

Correspondence to: Dr. Prakash Sharma Associate Professor and Head Department of Radiology and Imaging Manipal Teaching Hospital Pokhara, Nepal

Email: prakashshrm@yahoo.com

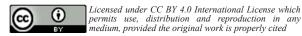

#### CASE REPORT

A male, 62 years old, previously healthy has presented right hypochondrium pain for 5 days. At clinical examination, the patient was icteric (3+/4+) and afebrile. Laboratory tests included: Gamma-Glutamyl Transferase(GGT): 340 U/L, direct bilirubin levels: 8.8 mg/dl and lipase levels: 205 U/L. Microbiological study presented negative results. Ultrasonography (US) demonstrated thickened and edematous gallbladder wall with subcapsular collection in liver diagnosis of calculus cholecystitis. Computed tomography (CT) confirmed the distended gallbladder with perforation in fundus and fistulous communication with subcapsular collection in liver and thus the patient was submitted to laparotomy, which confirmed the tomographic report.

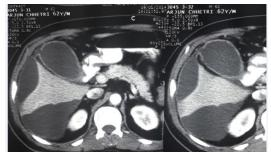

**Figure 1:** Post contrast axial CT scan at the level of fundus of gallbladder showing perforation at the fundus with subcapsular collection in liver.

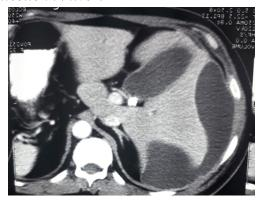

Figure 2: Post contrast axial CT scan at the level of neck of gallbladder showing small hyperdense calculus at neck of gall bladder. There is minimal thickening of wall of gall bladder with subcapsular collection in liver.

#### DISCUSSION

Gallbladder perforation is uncommon condition. Gall bladder perforation is seen in 2-10% of acute cholecystitis cases.7 This complication is rare these days with incidence of 0.8% due to increase in cholecystectomies practice.8 The surgical in modern pathophysiology leading to gallbladder perforation include cystic duct obstruction, stasis of bile that leads to increase in the intravesicular pressure, gallbladder dilatation eventually perforation.<sup>7,9</sup> Niemeier and classified gallbladder perforation into acute (Type I), subacute (TypeII) and chronic (Type III). In type I perforation there is generalized peritonitis, in subacute (Type II) there is peritonitis or pericholecystic localized abscess, and in chronic (Type III) there is a cholecystoenteric fistula. 10 If there is rupture along the under surface of gallbladder there will be peritonitis with extraluminal fluid collection. Intrahepatic biloma or abscess may form if it occurs along the liver surface of the gallbladder. However Intraheptic bilomas due to gallbladder perforation is rare.9

Overlapping symptoms can be seen in both complicated and uncomplicated cholecystitis which make early diagnosis difficult but have important implications for patient management. Complicated cases need open cholecystectomy rather than laparoscopic cholecystectomy.<sup>7,11</sup> This patient underwent open cholecystostomy with placement of drainage tube. Patient was discharged after resolution of the symptoms.

## **CONCLUSION**

Subcapsular biloma is one of the complication of perforated acute cholecystitis. Early detection of these complication has significant impact on clinical management. Imaging and interventional radiology has an important role in the diagnosis and management

## REFERENCES

- 1. Bas G, Okan I, Sahin M, Eryılmaz R, Isık A. Spontaneous biloma managed with endoscopic retrograde cholangiopancreatography and percutaneous drainage: a case report. *J Med Case Reports* 2011;5(1):3. https://doi.org/10.1186/1752-1947-5-3
- 2. Kannan U, Parshad R, Regmi SK. An unusual presentation of biloma five years following cholecystectomy: a case report. *Cases J* 2009;2(1):8048. <a href="https://doi.org/10.4076/1757-1626-2-8048">https://doi.org/10.4076/1757-1626-2-8048</a>
- 3. Akhtar MA, Bandyopadhyay D, Montgomery HD, Mahomed A. Spontaneous idiopathic subcapsular biloma. *Hepatobiliary* Pancreat 2007;14(6):579-581. https://doi.org/10.1007/s00534-006-1182-5
- 4. Kaushik R, Attri AK. Choleretroperitoneum-an unusual complication of cholelithiasis. *Indian J Surg* 2004;66(6):358–360.
- 5. Lee JH, Suh JI. A case of infected biloma due to spontaneous intrahepatic biliary rupture. *Korean J Intern Med* 2007;22(3):220–224. https://doi.org/10.3904/kjim.2007.22.3.220
- 6. Trivedi PJ, Gupta P, Phillips-Hughes J, Ellis A. Biloma: an unusual complication in a patient with pancreatic cancer. *World J Gastroenterol* 2009;15(41):5218–5220. h t t p s : / / d x . d o i . org/10.3748%2Fwjg.15.5218

- 7. Taneja S, Sharma A, Duseja AK, Kalra N, Chawla Y. Spontaneous perforation of gallbladder with intrahepatic bilioma. *J Clin Exp Hepatol* 2011;1(3):210–211. <a href="https://doi.org/10.1016/S0973-6883(11)60240-5">https://doi.org/10.1016/S0973-6883(11)60240-5</a>
- 8. Kochar K, Vallance K, Mathew G, Jadhav V. Intrahepatic perforation of the gall bladder presenting as liver abscess: case report, review of literature and Niemeier's classification. *Eur J Gastroenterol Hepatol* 2008;20(3):240–244. <a href="https://doi.org/10.1097/MEG.0b013e3282eeb520">https://doi.org/10.1097/MEG.0b013e3282eeb520</a>
- 9. Hollanda ES, Torres UD, Gual F, Oliveira EP, Cardoso LV, Criado DA. Spontaneous perforation of gallbladder with intrahepatic biloma formation: sonographic signs and correlation with computed tomography. *Radiol Bras* 2013;46(5):320-322. <a href="https://doi.org/10.1590/S0100-39842013000500010">https://doi.org/10.1590/S0100-39842013000500010</a>
- 10. Neimeier OW. Acute Free Perforation of Gallbladder. *Ann Surg* 1934;99:922-944. <a href="https://doi.org/10.1097/00000658-193499060-00005">https://doi.org/10.1097/00000658-193499060-00005</a>
- 11. Date RS, Thrumurthy SG, Whiteside S, et al. Gallbladder perforation: case series and systematic review. *Int J Surg* 2012;10(2):63–68. https://doi.org/10.1016/j.ijsu.2011.12.004