Abdominal Actinomycosis - A Case Report

Murthy N¹, Shetty SM C¹, Singh S¹

¹Department of Radiodiagnosis, JSS Medical College, Mysore-57004

Abstract

The purpose of this article is to report an unusual presentation of abdominal actinomycosis masquerading as a tumor. Abdominal actinomycosis is an extremely rare infection that can mimic multiple disease processes and requires accurate diagnosis for successful therapy. This novel presentation and a review of the literature are reported.

Keywords: Abdominal actinomycosis, Aetiology, Surgery

Introduction

Actinomycosis is an anaerobic infection caused by actinomycetes. Prior disease or surgery predisposes to infection, and involved tissue becomes indurated and forms discharging multiple draining fistulas characteristic sulfur granules.¹Actinomycosis has three major forms clinical manifestations: of cervicofacial, thoracic. and abdominal.^{1,2}Although the incidence of actinomycosis has decreased, the abdominalpelvic form has increased over the past 10 years and could be the result of prolonged use of intra-uterine device (IUD). The clinical spectrum and the management of actinomycosis have dramatically changed, so considerations.³ have the therapeutic Histology of biopsy material demonstrates sulfur granules and filamentous grampositive rods. Imaging studies help to know the extent of lesion and structures involved. The differential diagnosis includes cancer and other chronic infections.

Correspondence to - Dr.Simran Singh Address: (JSS Medical College Ramanuja Road Mysore, Karnataka, India, 57004) Email: <u>dr.simrans@gmail.com</u>

Case report

A 55 year old female patient comes with complaints of mass per abdomen, high grade fever, vomiting and loss of weight from past

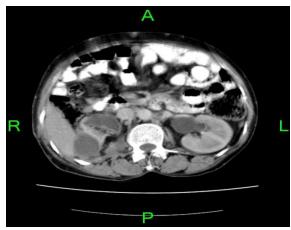

Fig 1: A 55 year old female with CT showing bilateral hydroureteronephrosis.

one month with history of prior laprotomy sterilisation 18 years back, patient is not a known case of diabetes milletus or hypertension. Presently on inspection two firm plaques noted in right iliac fossa region with pus discharging from them and the umbilicus also. The pus was sent for analysis and reports revealed sulphur granules in the pus and gram stain showing filamentous bacteria. CT was advised and revealed

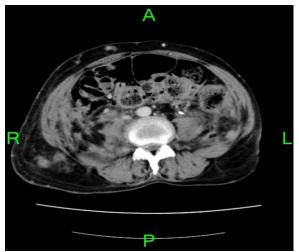

Fig 2: A 55 year old female patient with CT showing low density cystic lesions in the abdominal wall as well as in the peritoneal cavity.

bilateral moderate hydroureteronephrosis (Fig 1) and multiple small to moderate sized (upto45mm) soft tissue density solid appearing nodular lesions and low density cystic lesions in the abdominal wall and the peritoneal cavity (Fig 2), few small fistulous tract were noted in the anterior abdominal wall in paraumbilical region (Fig 3), extensive stranding of subcutaneous and mesenteric fat is observed around the lesion (Fig 4).

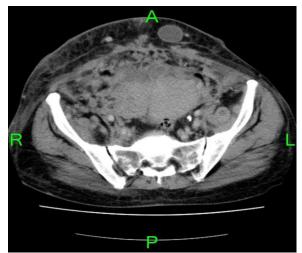

Fig 4: A 55 year old female patient with CT image showing soft tissue density solid appearing nodular lesions and extensive stranding of the sub-cutaneous and mesenteric fat around the lesions.

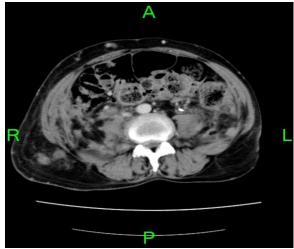

Fig 3: A 55 year old female patient with CT image showing small fistulous tracts was noted in the anterior abdominal wall in the para-umbilical region.

Discussion

Bradshaw first described a patient with abdominal actinomycosis in 1846 as reported by R.Berardi.¹⁰ActinomycesIsraelii is the most prevalent organism of this genus found in humans.⁴It is a Gram-positive anaerobic bacterium which forms colonies recognizable by the appearance of characteristic sulfur granules. Such produce organisms a characteristic granulomatous inflammatory response, with pus production and abscess formation, followed by necrosis and extensive reactive fibrosis.⁵ In recent years, females are more often affected: it probably results from a long term use of the IUD and endometrial colonization with actinomyces Israelii.^{3,6}Three main clinical syndromes are described: cervicofacial, thoracic, and abdominal. In the abdominal form of actinomycosis, the most commonly affected organs are the appendix and $caecum^7$. According to recent studies, it is believed that increased anaerobic pelvic infections due to foreign body reaction are responsible increased prevalence for the of actinomycosis in women with an IUD.^{3,9}As the infection progresses, granulation tissue, fibrosis, multiple abscesses, and draining sinuses are formed where CT is helpful.

Clinical findings include pain, weight loss, fever, chills, constipation, anorexia. leucocytosis, palpable mass, or fistulizing sinus tract, fistulas. Actinomycosis often imitates a carcinoma, sarcoma, diverticular abscess, inflammatory bowel disease, or tuberculosis. A wood like mass and presence of small and multiple suppurative areas, as well as sinus tracts, are highly suspicious of actinomycosis. The well abdominal recognized sulfur granules are obtained from the pus.⁴

Radiological studies have not been very specific for preoperative diagnosis; however, CT seems to be the most helpful as a anterior abdominal mass with extension into adjacent organs and a fistula is highly suggestive of Actinomycosis.^{3,4,9} In addition, CT scan allows percutaneous drainage of an actinomycotic abscess. Actinomycosis is sensitive to penicillin and majority of the patient can be cured by it.

References

- 1. Alvardo-Cerna R., Bracho-Riquelme R. Actinomycosis-a complication of a fistula-in-ano. Report of a case. Dis Colon Rectum, 1994, 37:378-80.
- Ferrari T. C., Couto C. A., Murta-Oliveira C., Conceicao S. A., Silva R. G. Actinomycosis of the colon : a rare form presentation. Scand J Gastroenterol, 2000, 35:108-9.
- 3. Yeguez J. F., Martinez S. A., Sands L. R., Hellinger M. D.Pelvicactinomycosis

presenting as malignant large bowel obstruction : a case report and a review of the literature. Am Surg, 2000,66:85-90.

- Cintron J. R., DelPino A., Duarte B., Wood D. Abdominal actinomycosis. Dis Colon Rectum, 1996,39:105-8.
- 5. Cerna R. A., Riquelme R. B. Perianal actinomycosis : a complication of a fistula-in-ano. Dis Colon Rectum, 1994, 37:378-80.
- 6. Meyer P., Nwariaku O., MCclelland R. N. et al. Rare presentation of actinomycosis as an abdominal mass : report of a case. Dis Colon Rectum, 2000,43:872-5.
- 7. Kaya E., Yilmazlar T., Emiroglu Z. et al. Colonic actinomycosis : report of a case and review of the literature. Surg Today, 1995, 25 :923-6.
- Samuel I., Dixon M. F., Benson E. A. Actinomycosis complicating chronic diverticulitis of the sigmoid colon : a missed association. Postgrad Med J, 1992, 68:57-8.
- 9. Ha H. K., Lee H. J., Kim H. et al. Abdominal actinomycosis : CT findings in 10 patients. AJR, 1993, 161:791-4.
- 10. Berardi R. S. Abdominal actinomycosis. SurgGynecolObstet, 1979,149:257-66.